3. 頭頸部

出題概要

主訴	左顎下部腫瘍
現病歴	6か月前から左顎下部に腫瘍を自覚。
既往歴	糖尿病、変形性脊椎症、頸椎症性脊髄症
その他	70歳代男性 身体所見 左顎下部に鶏卵大の可動性良好な腫瘍を認める。顎下部に疼痛や熱感はない。 血液検査 特記事項なし。

Unenhanced CT (axial)



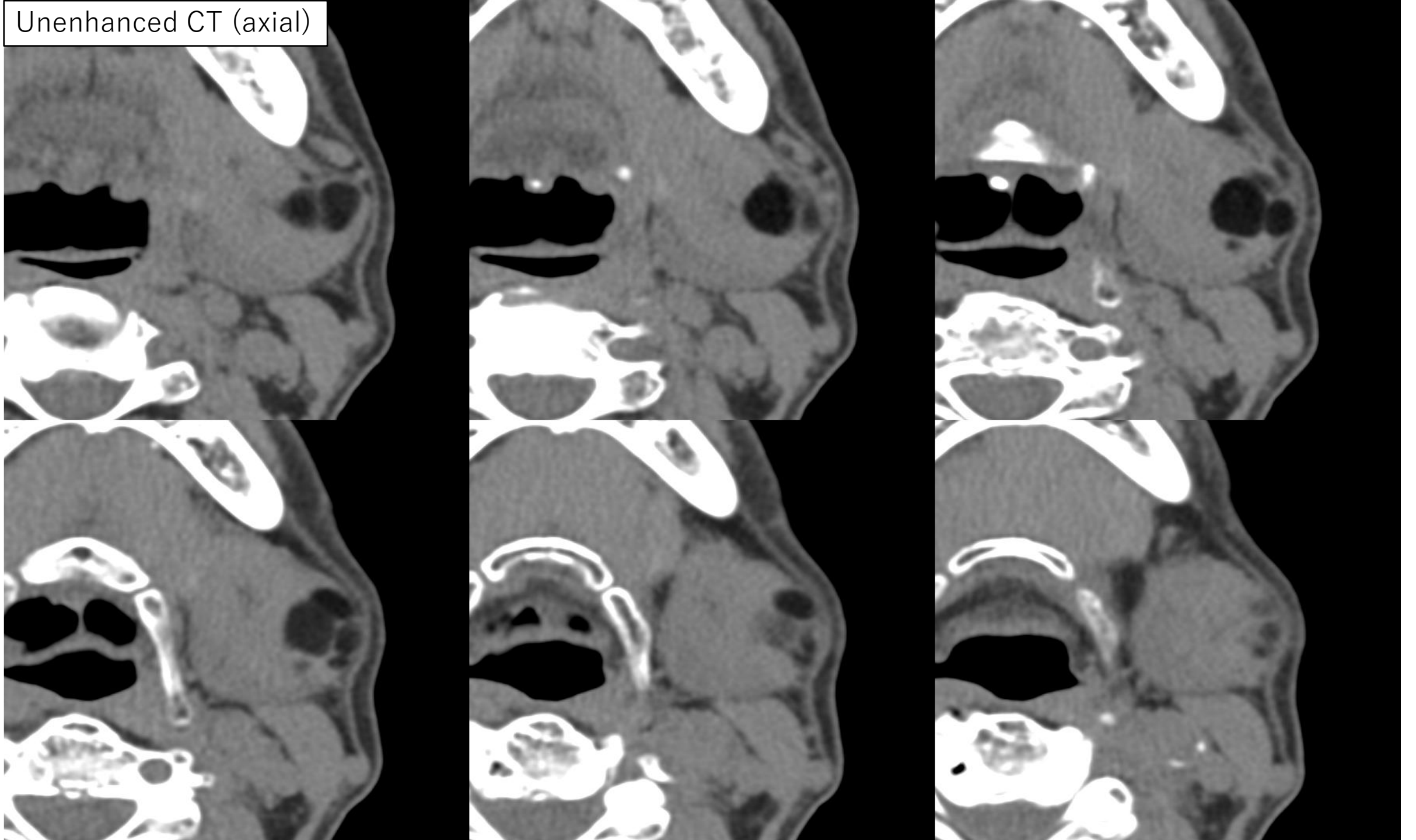

Unenhanced CT (coronal)

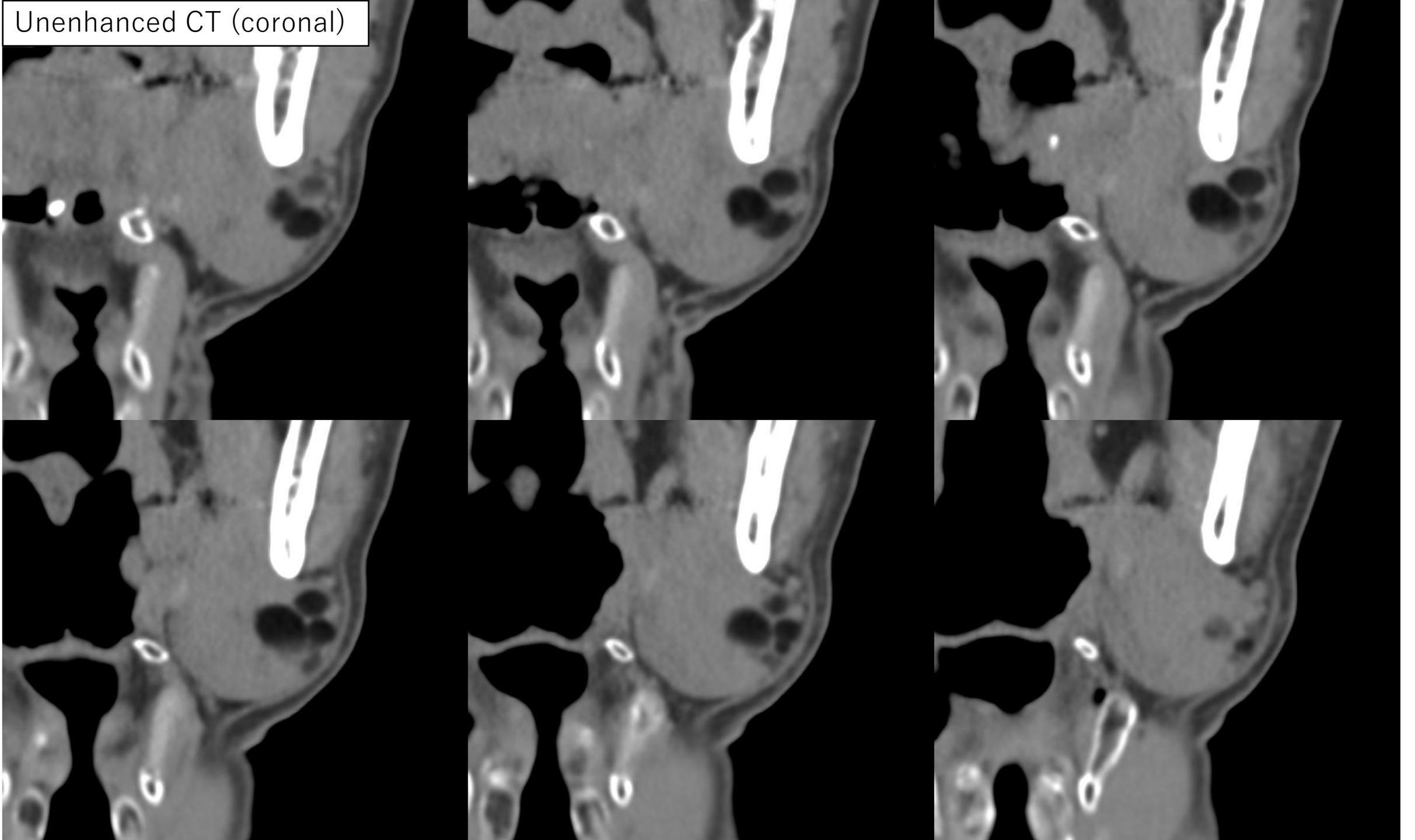

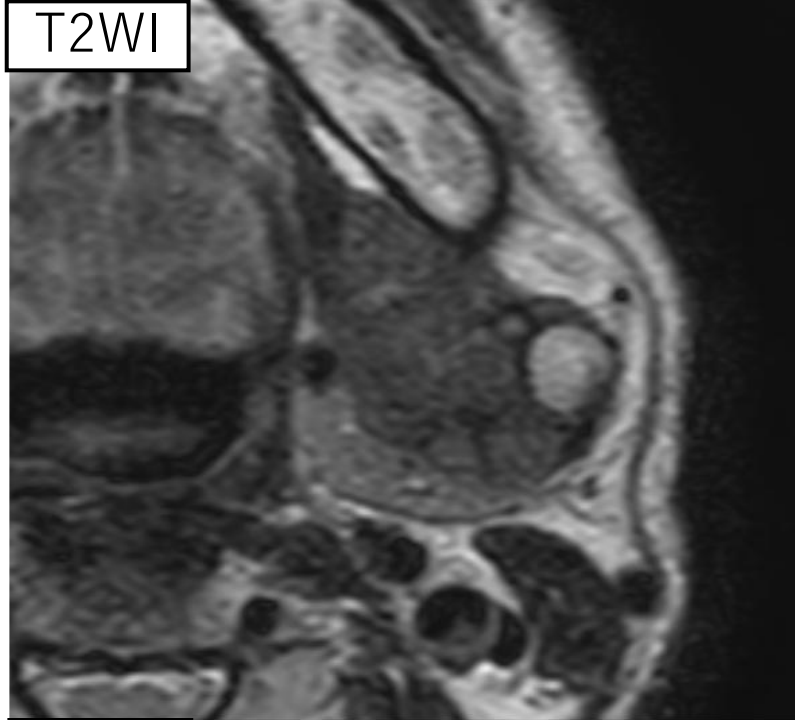

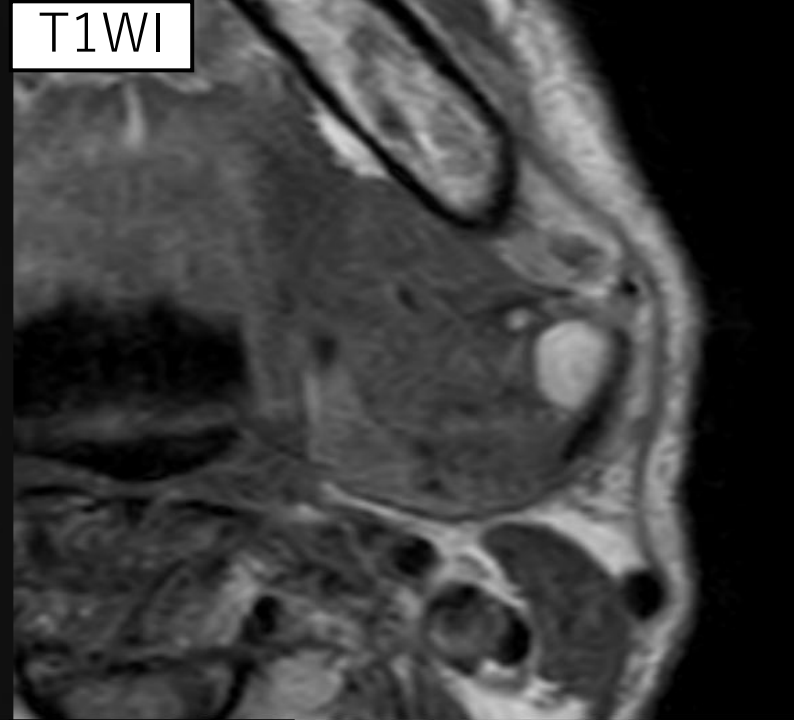

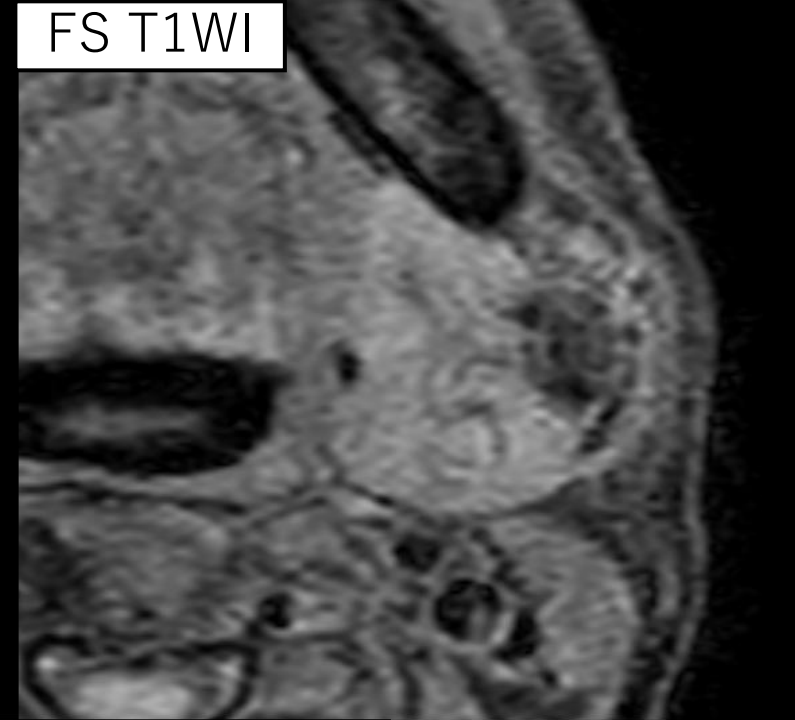

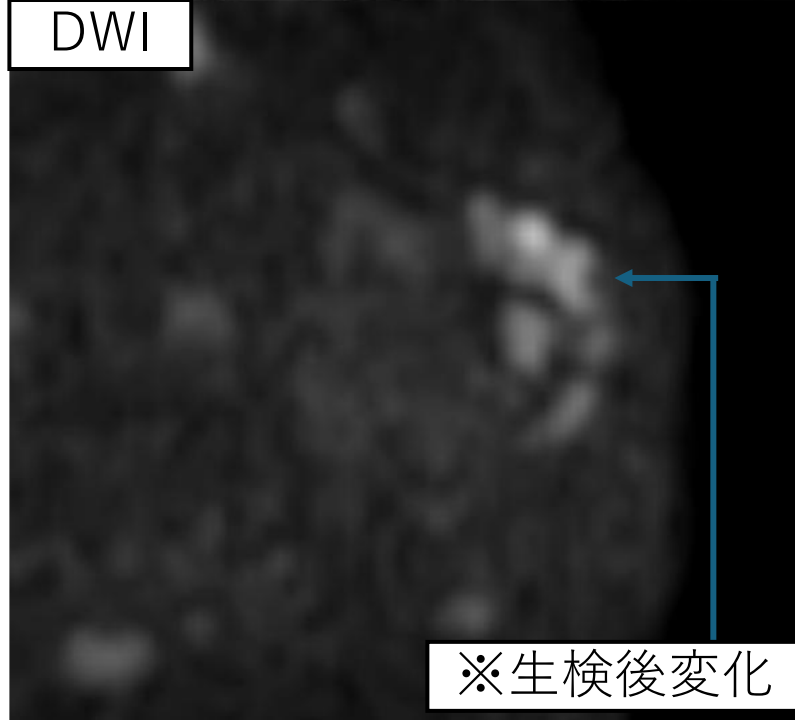

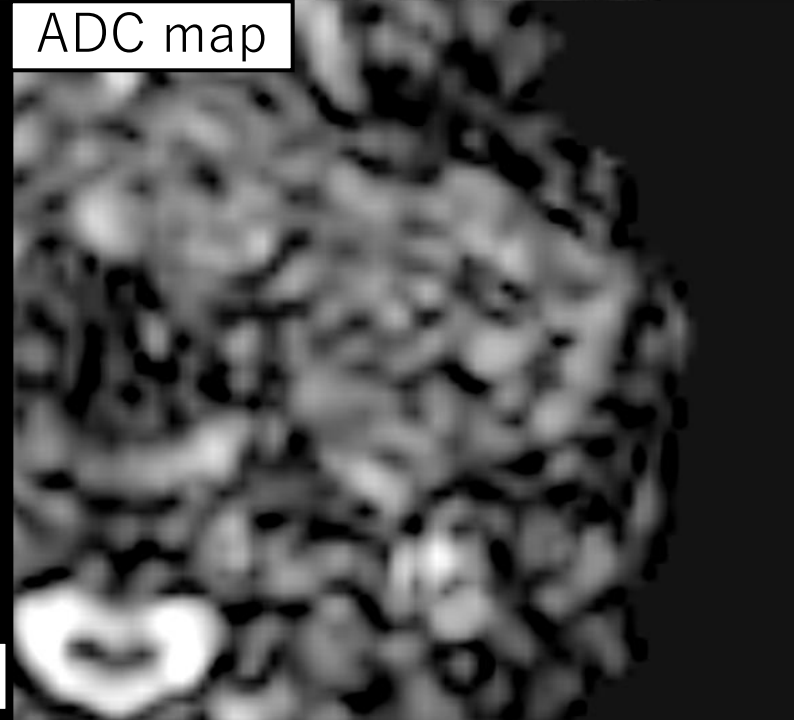

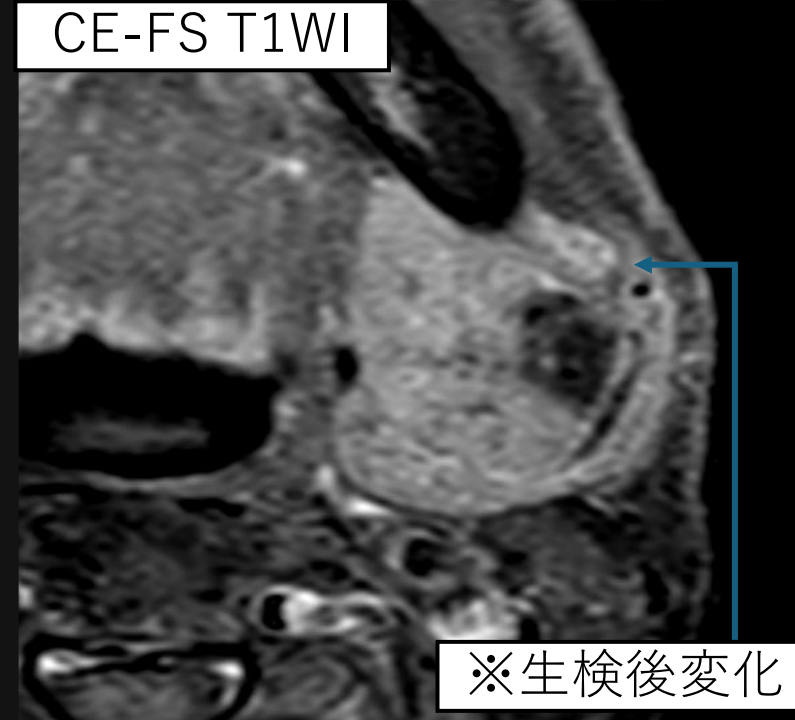

※生検後変化

※生検後変化

T2WI



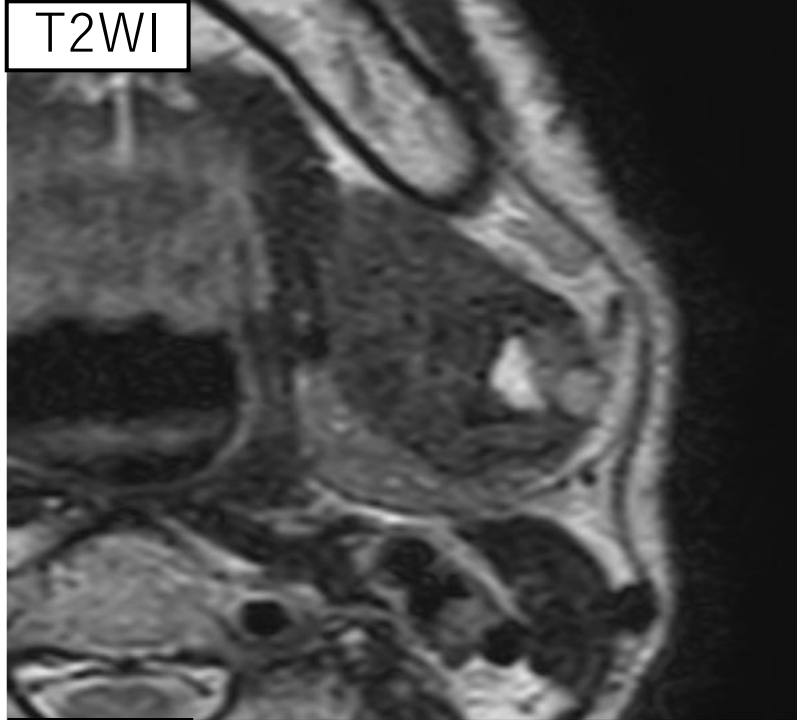

T1WI



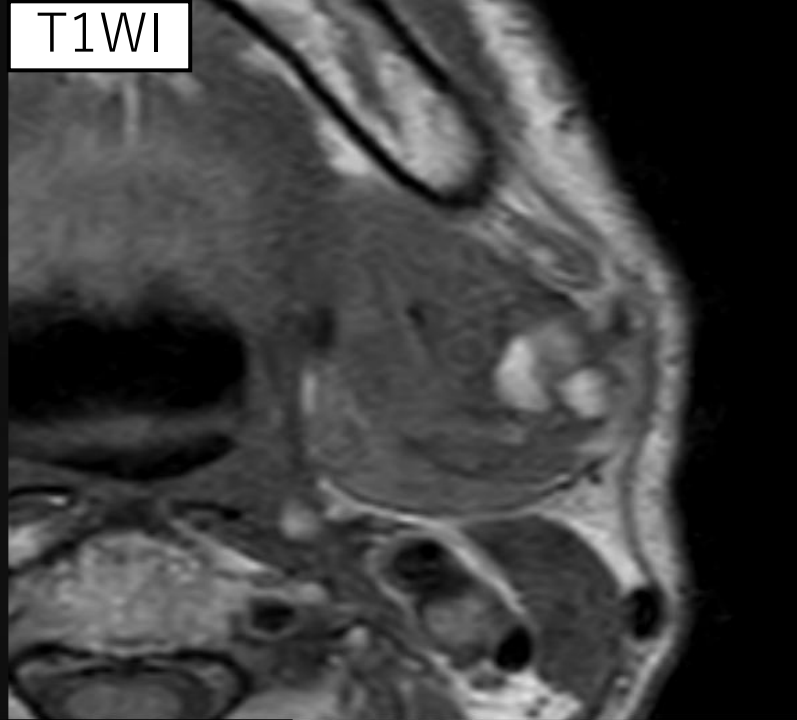

FS T1WI



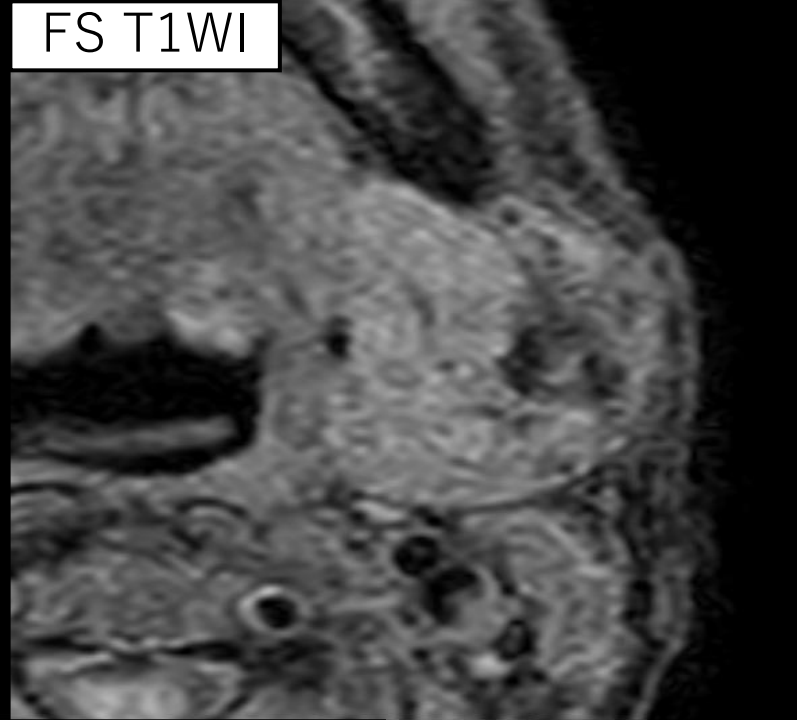

DWI

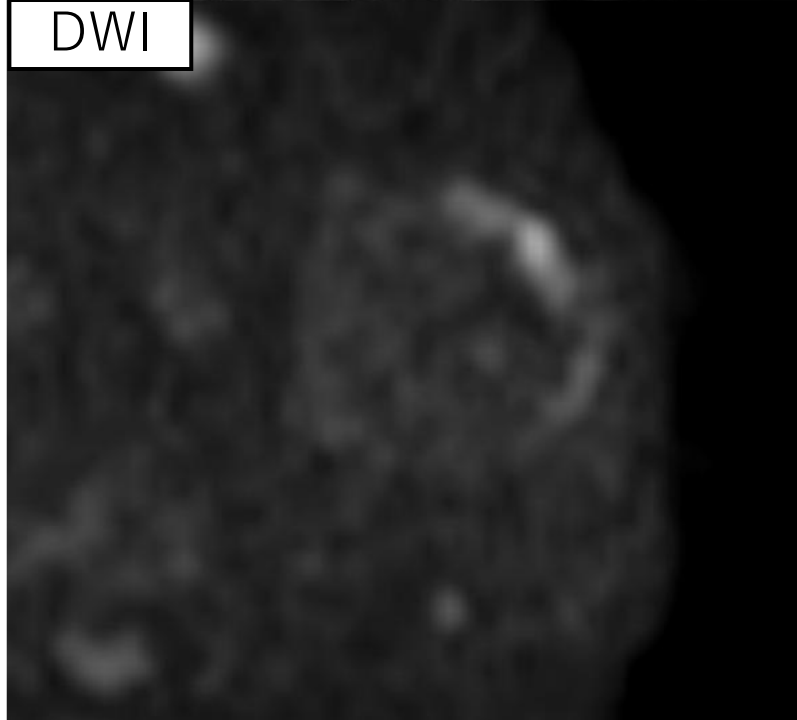

ADC map

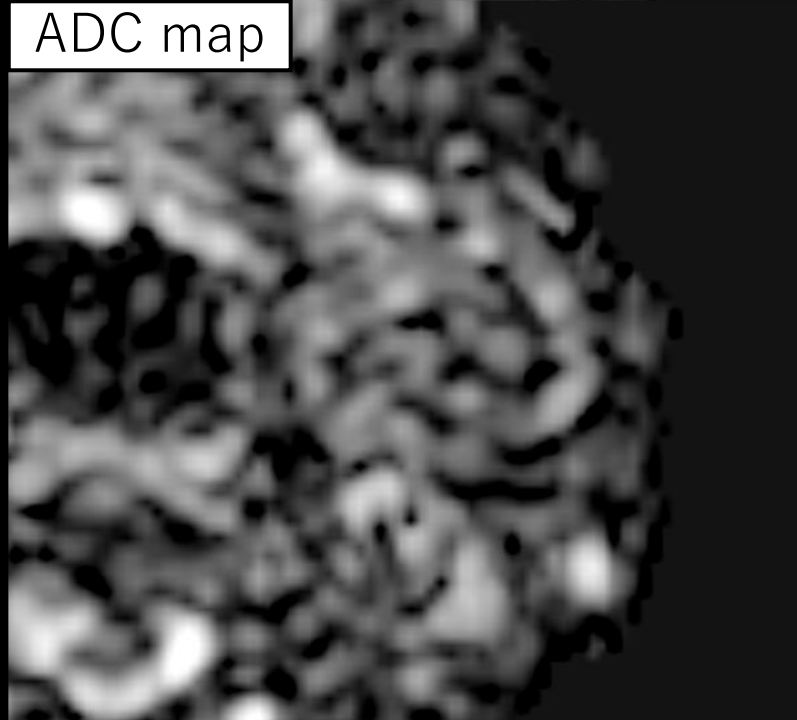

CE-FS T1WI

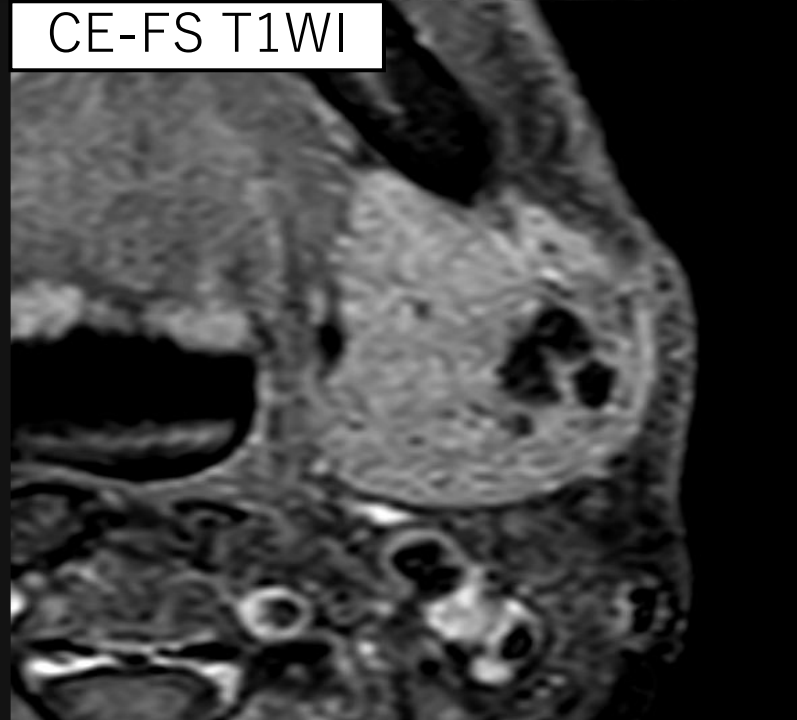

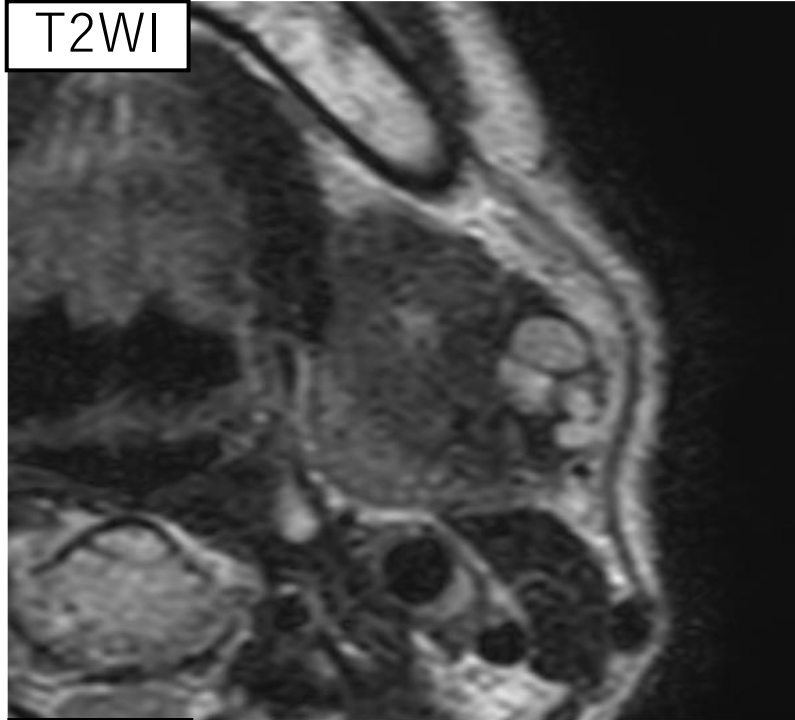

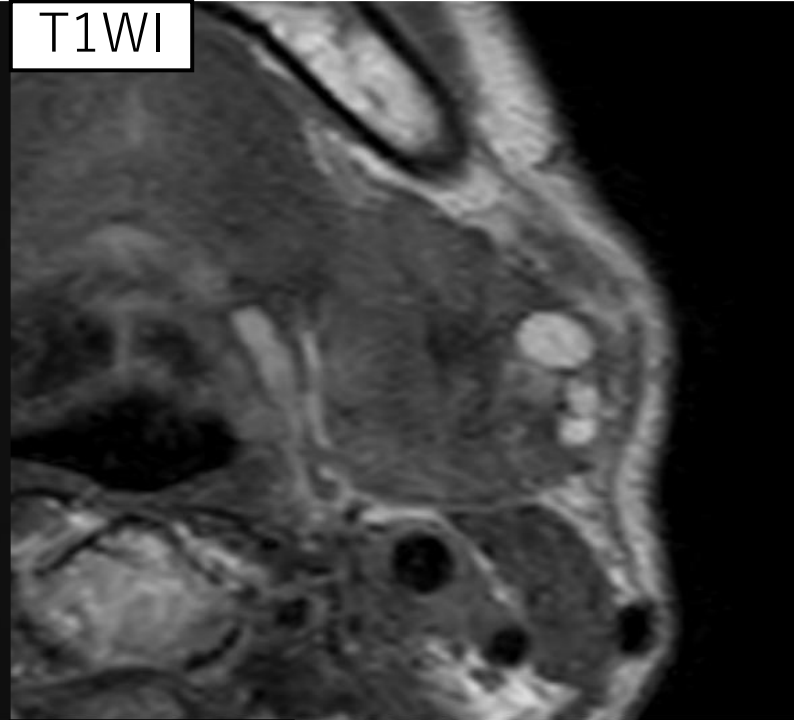

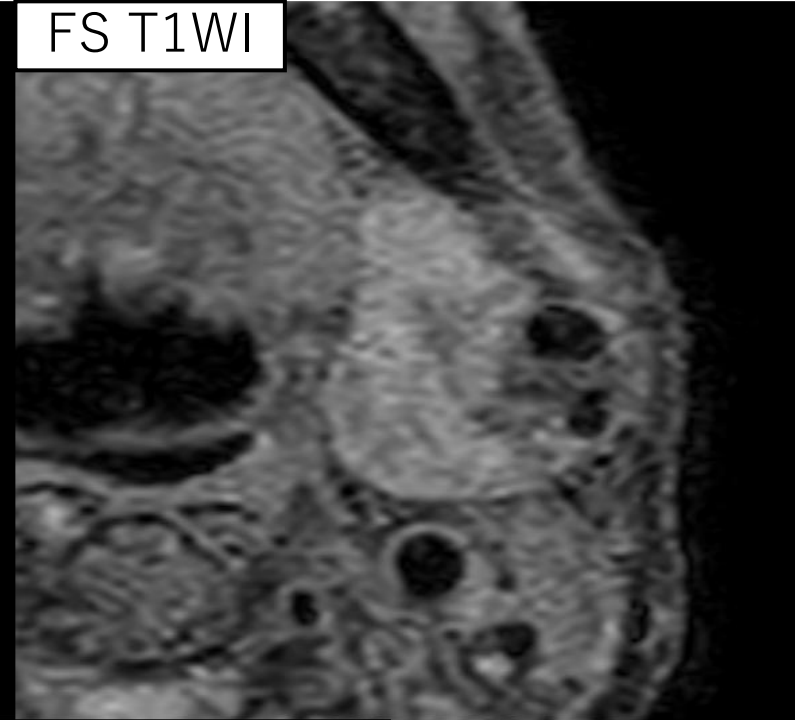

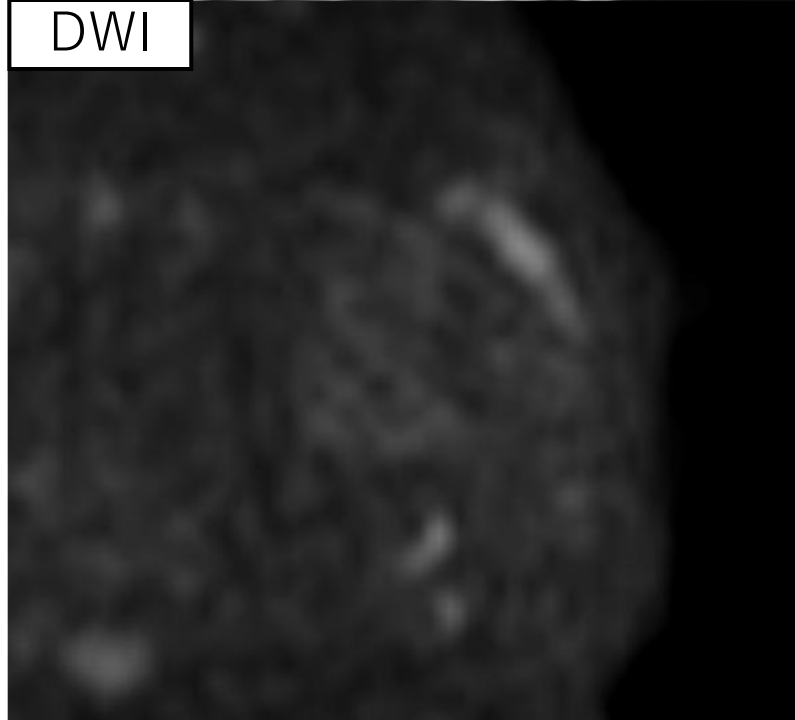

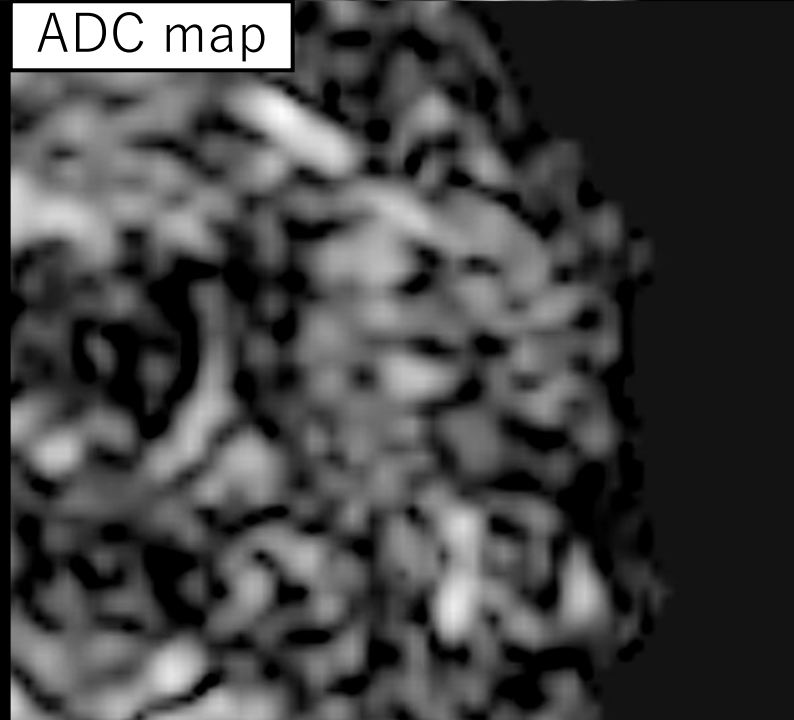

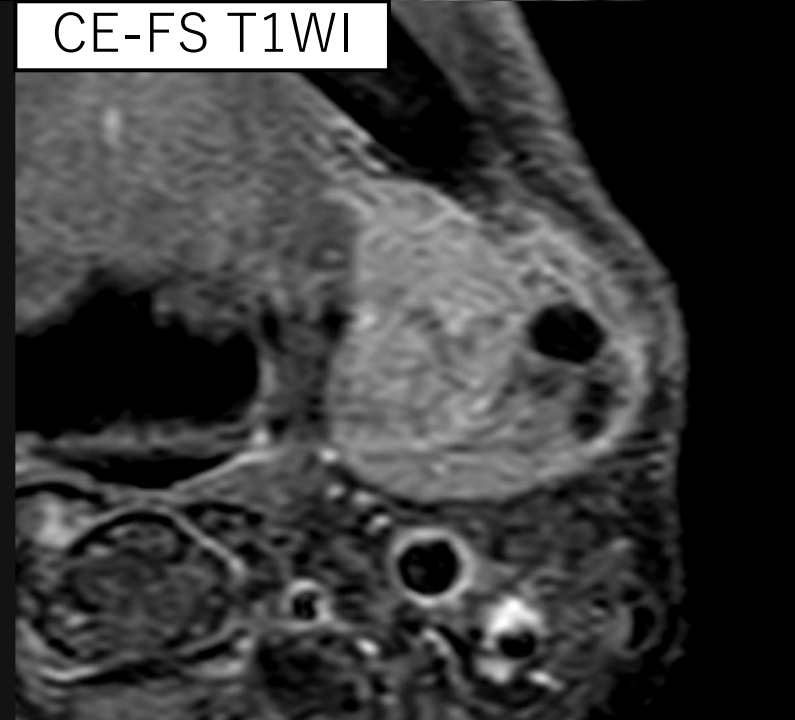

T2WI



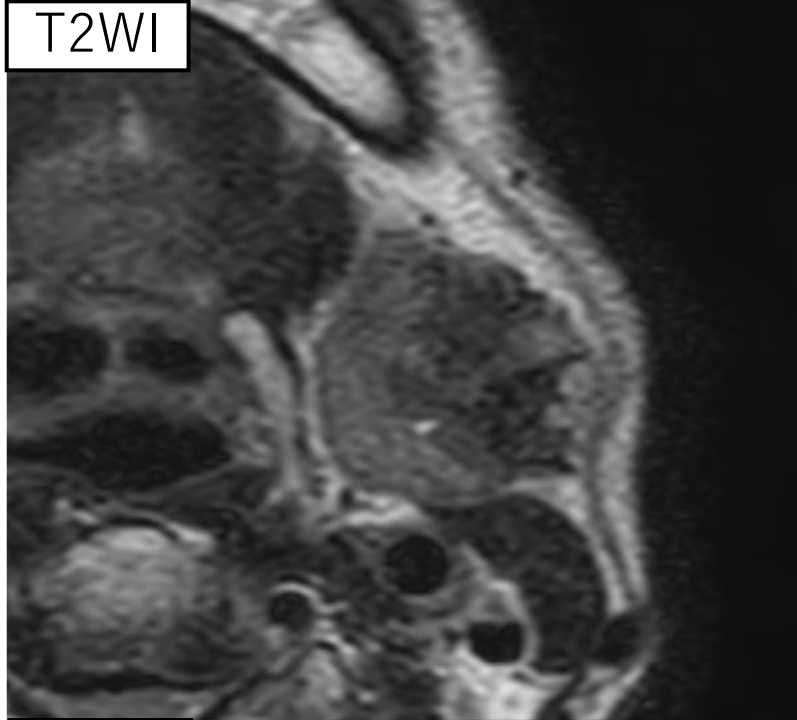

T1WI



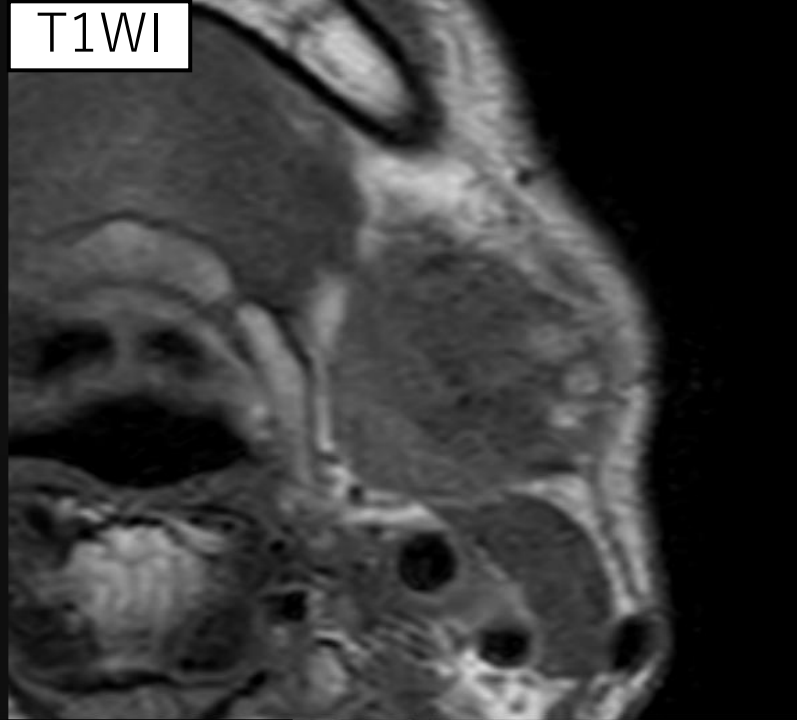

FS T1WI



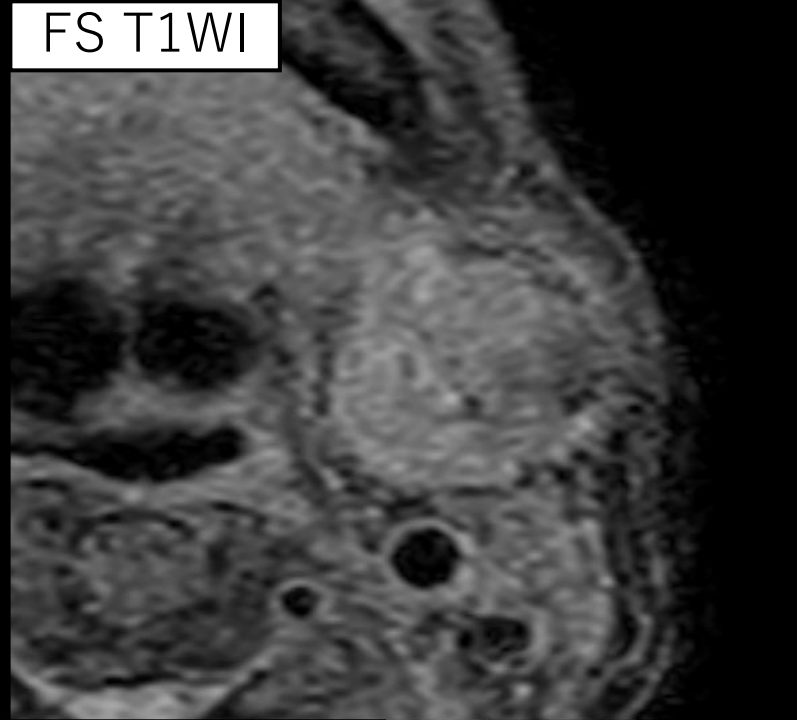

DWI



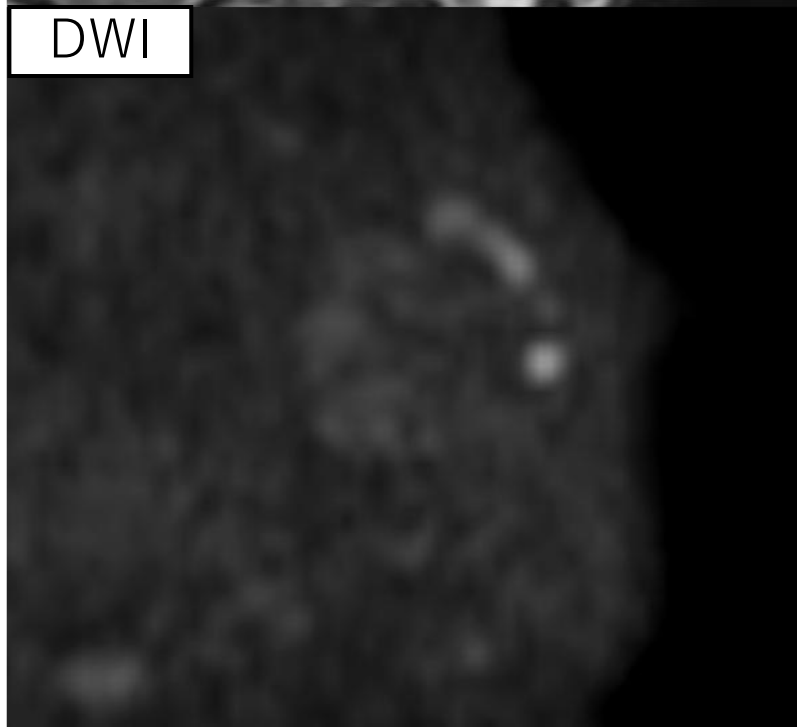

ADC map



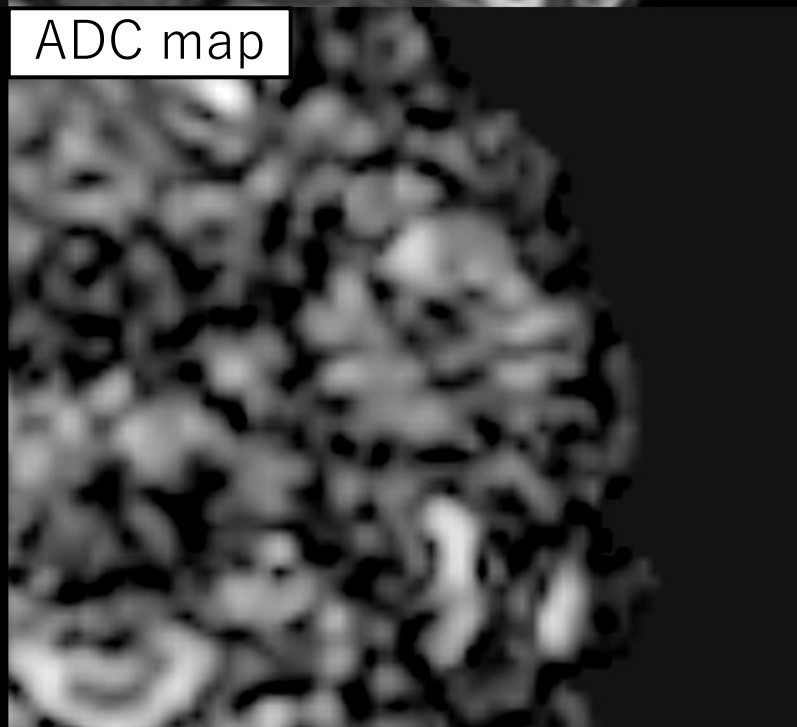

CE-FS T1WI

