1.脳神経

第62回日本医学放射線学会秋季臨床大会 イメージ・インタープリテーション・セッション出題症例

主訴	頭痛、めまい、嘔吐
現病歴	X日より頭痛、めまい、嘔吐が出現。X+2日に開業医受診、対症療法を受けるも症状持続あり。X+6日に総合病院受診し施行されたCT、MRIを提示する。
既往歴	高血圧、脂質異常症、糖尿病、心房細胞
その他	50代女性。 体幹部に腫瘍性病変なし。

頭部CT

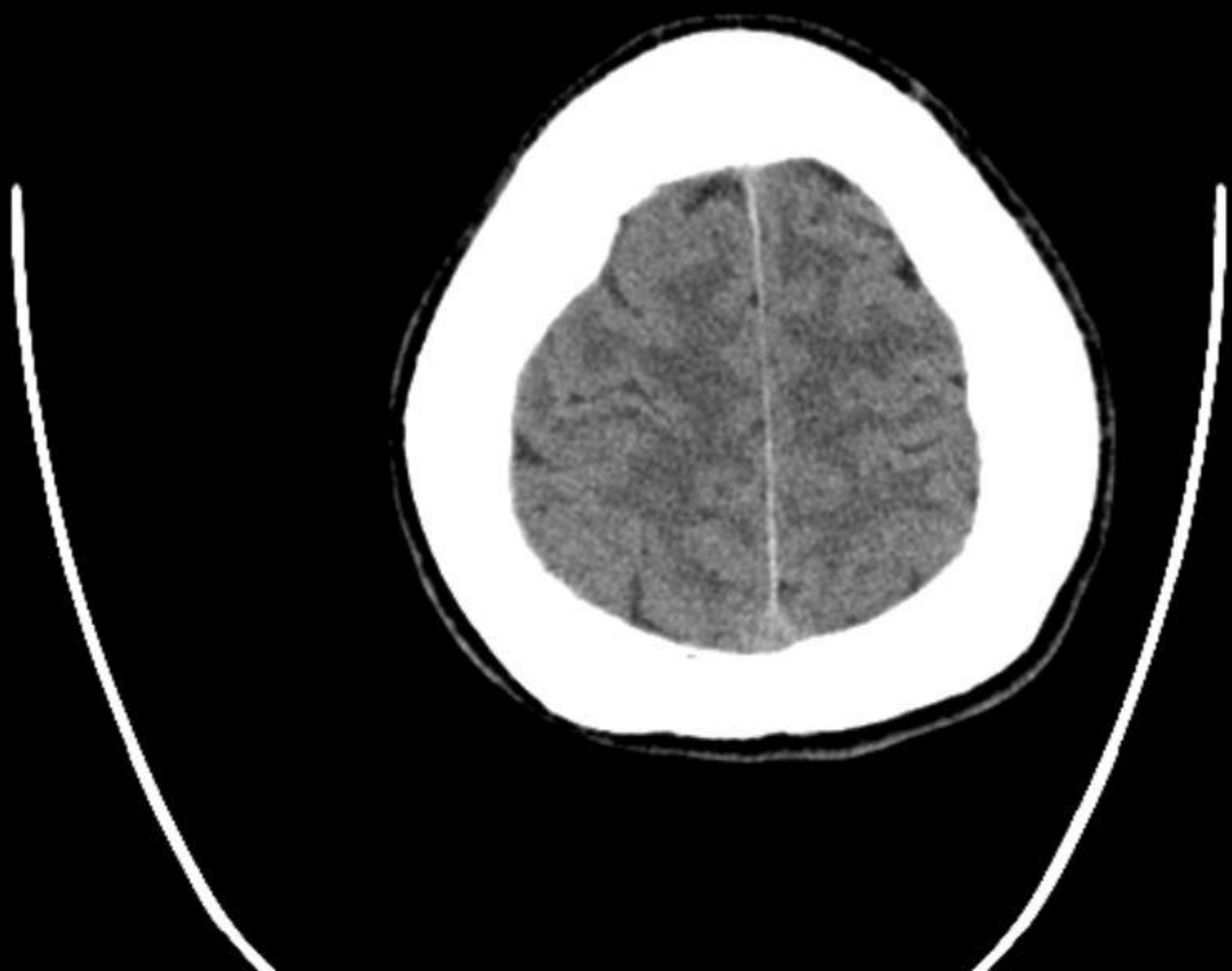

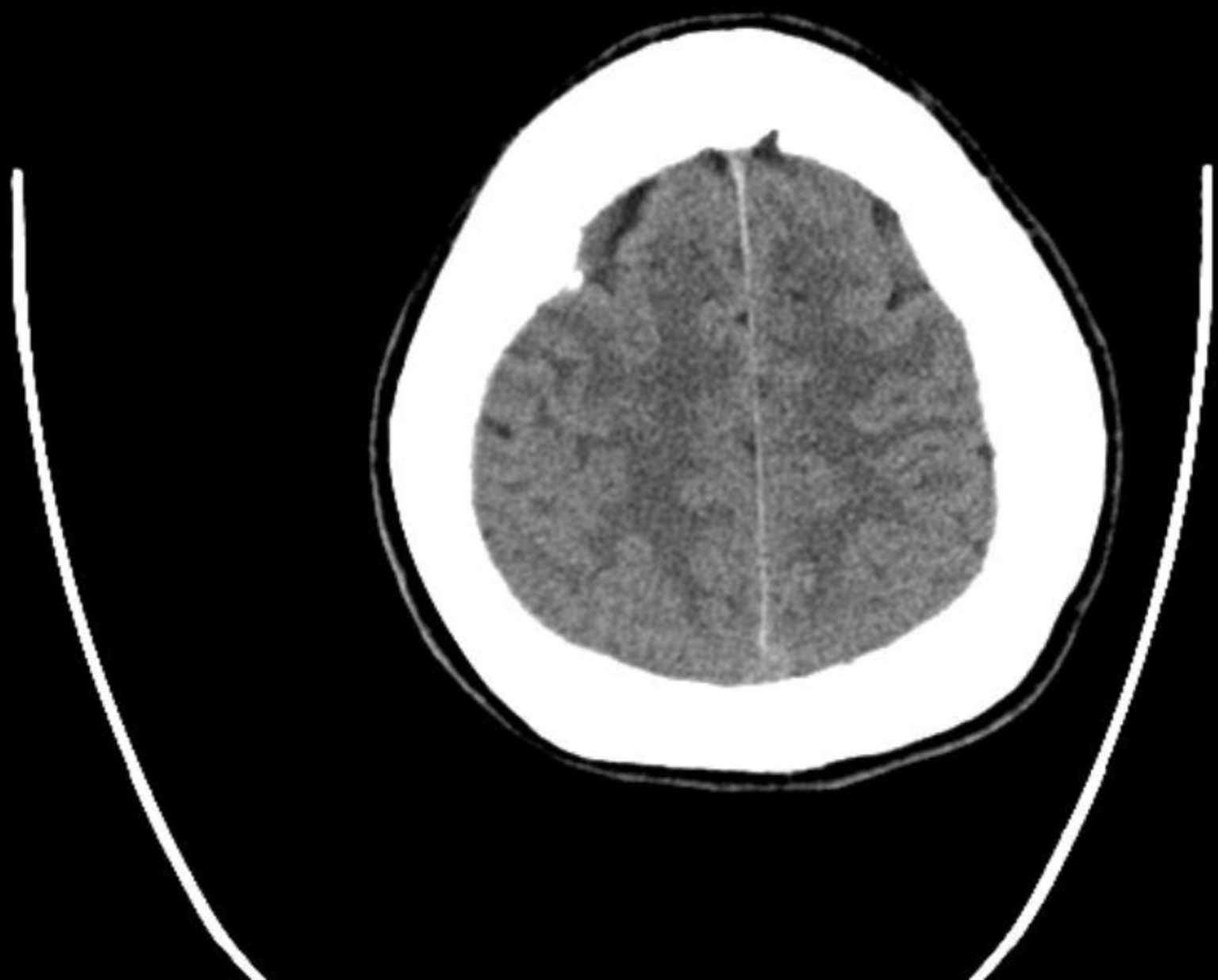

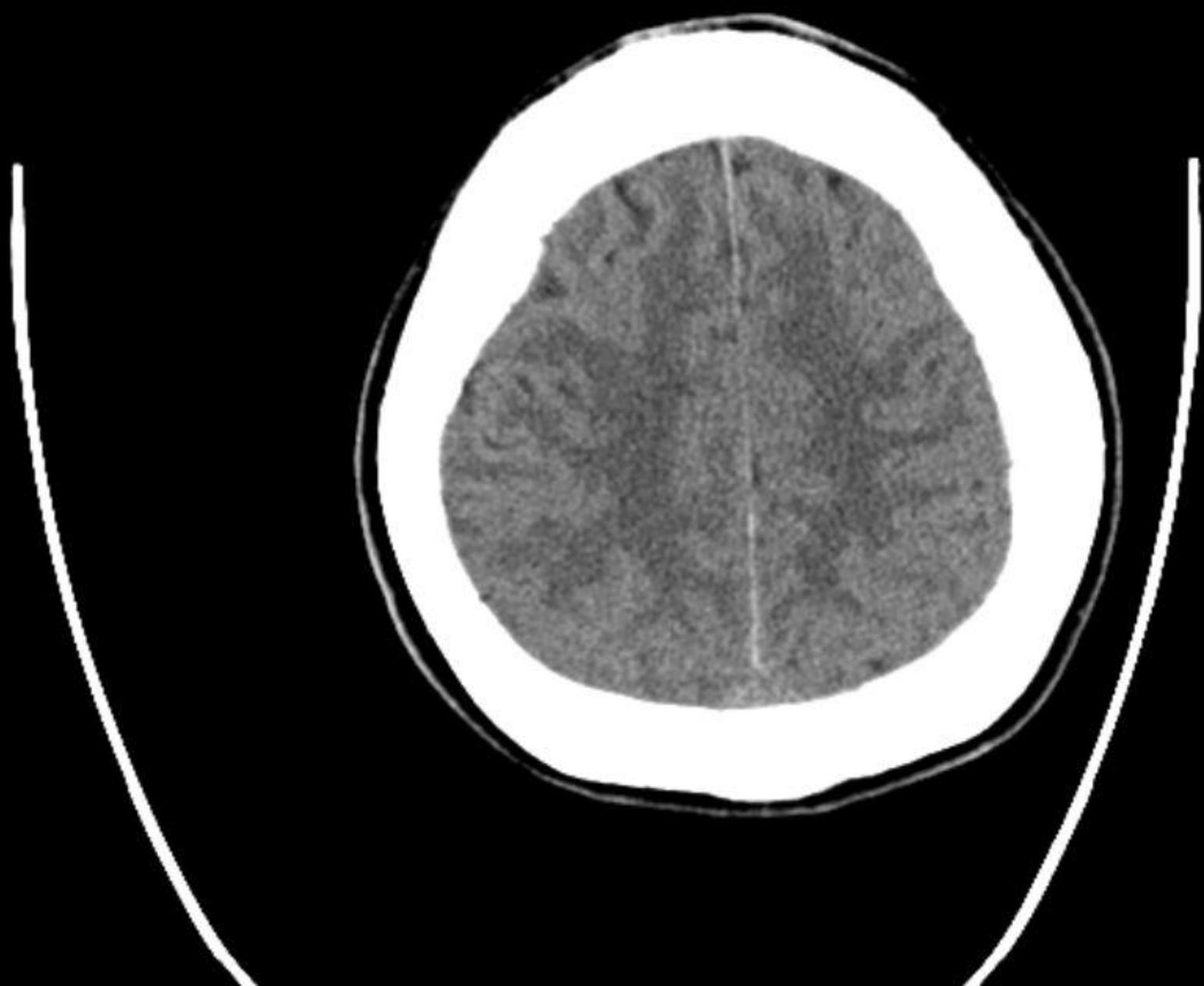

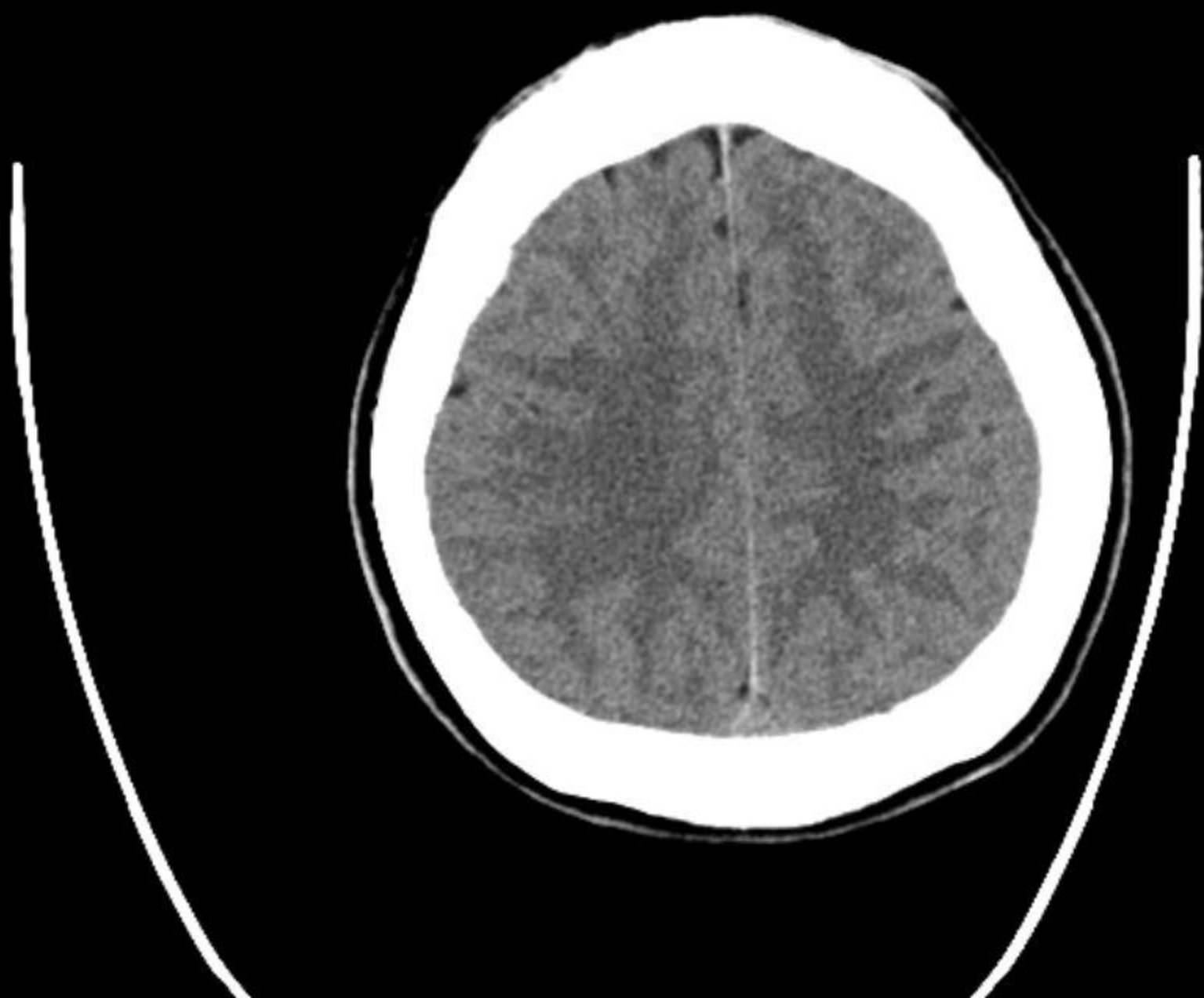

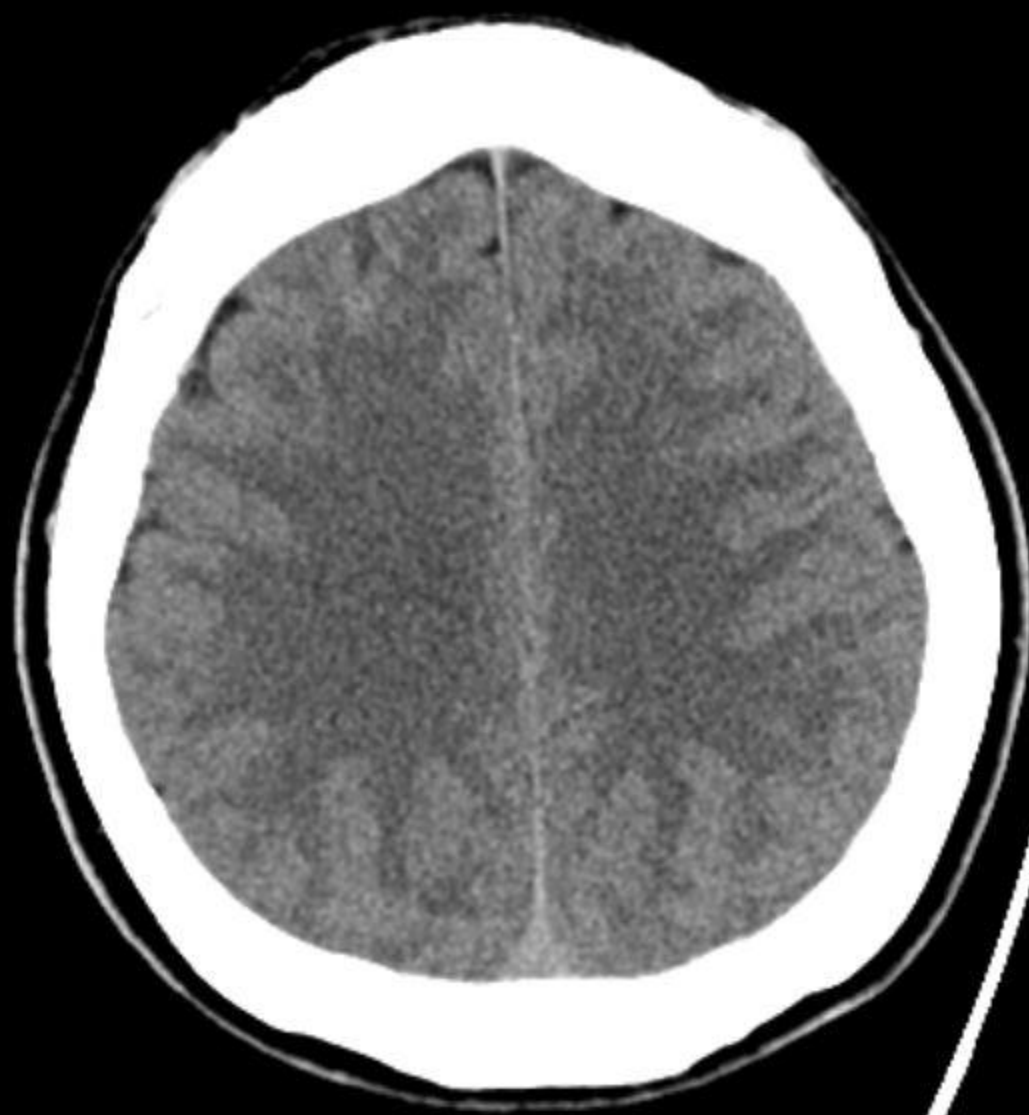

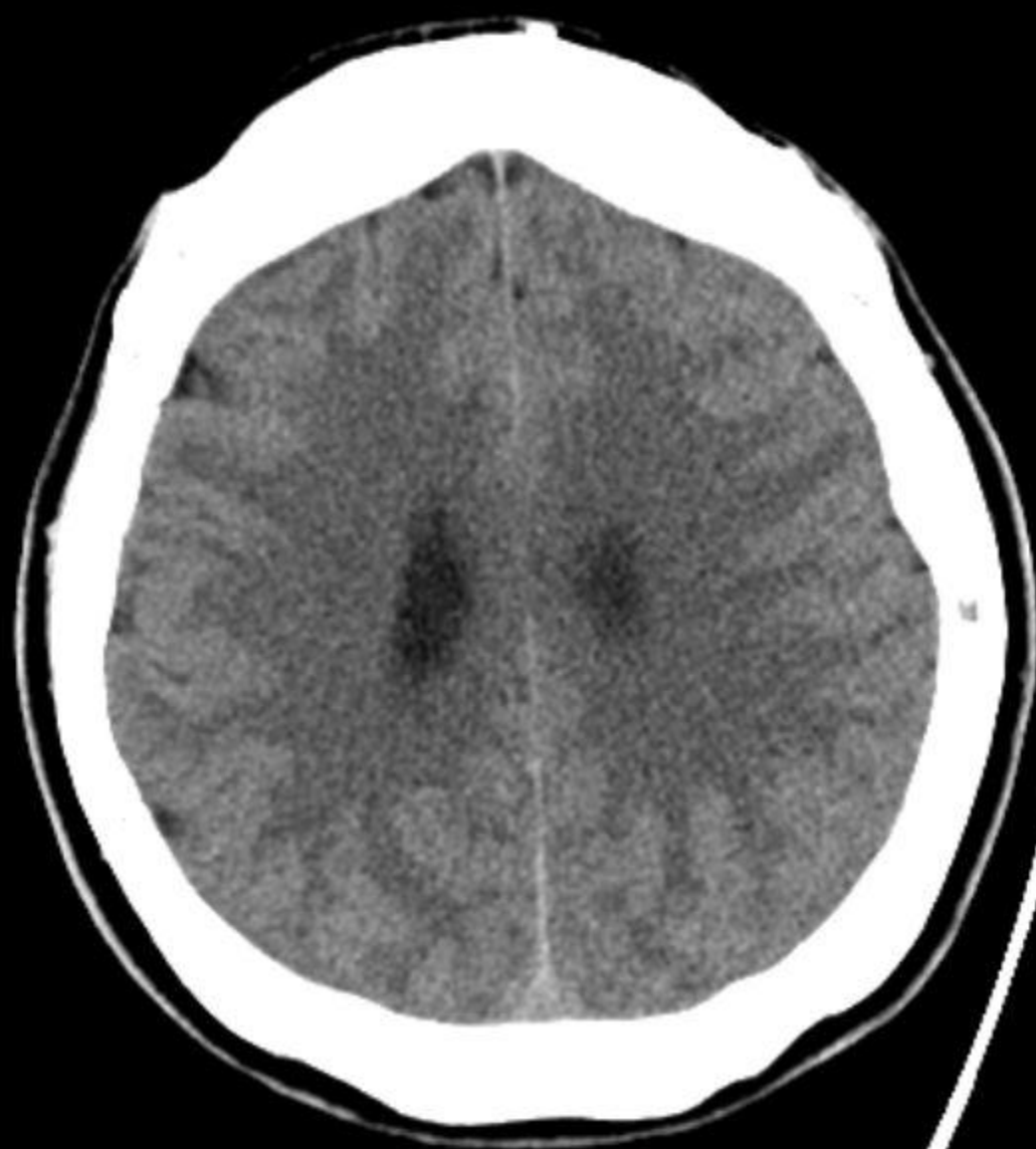

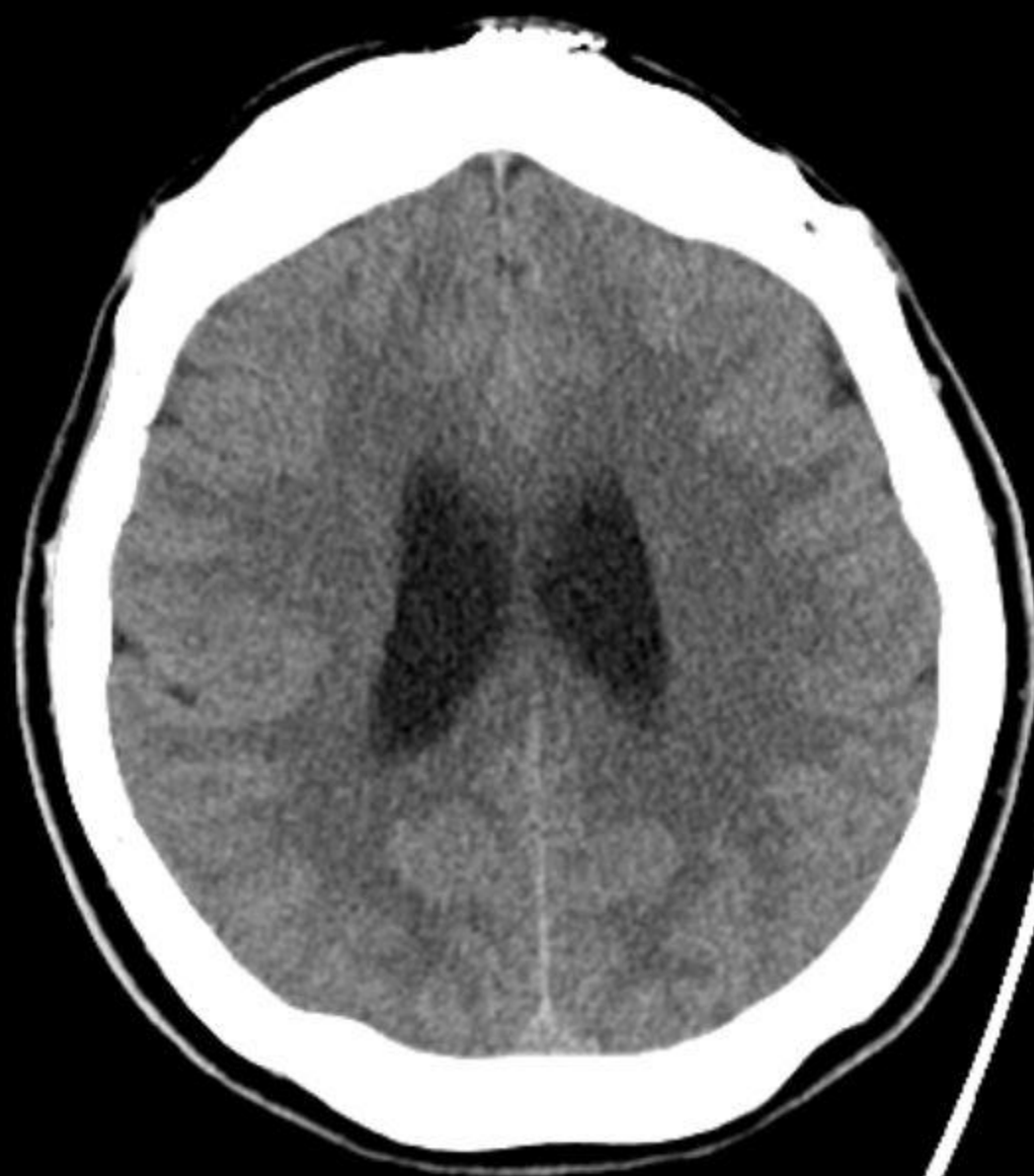

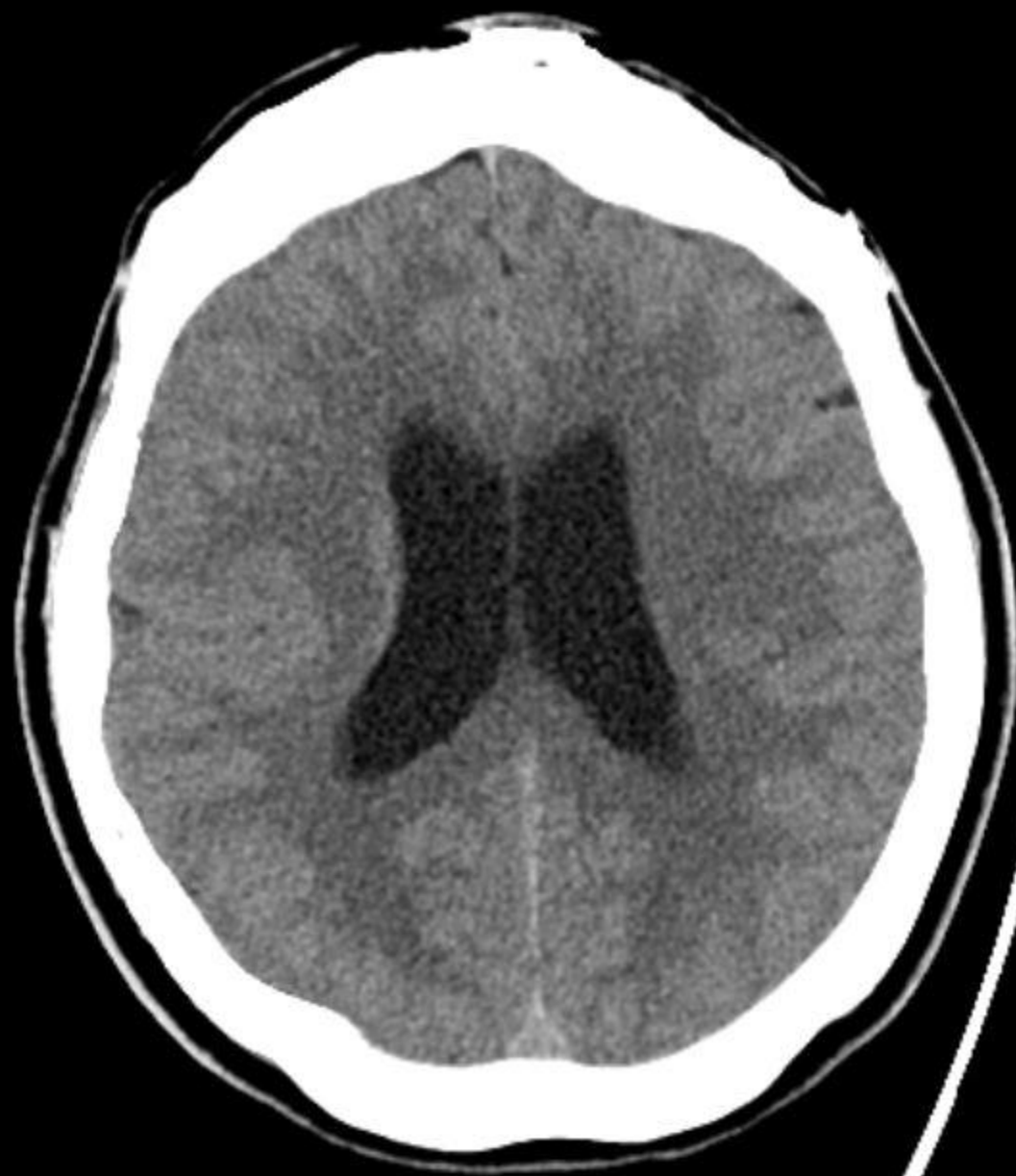

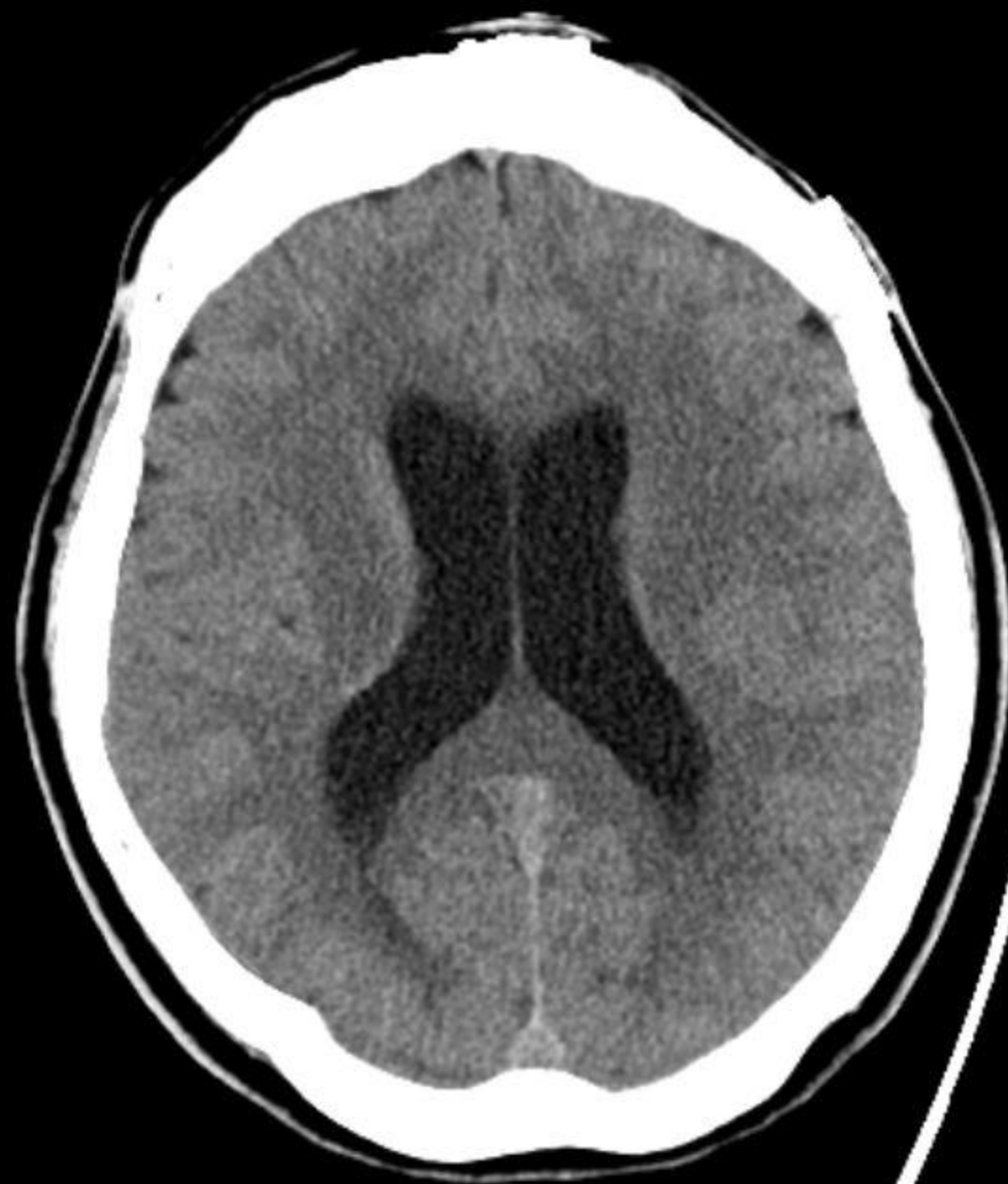

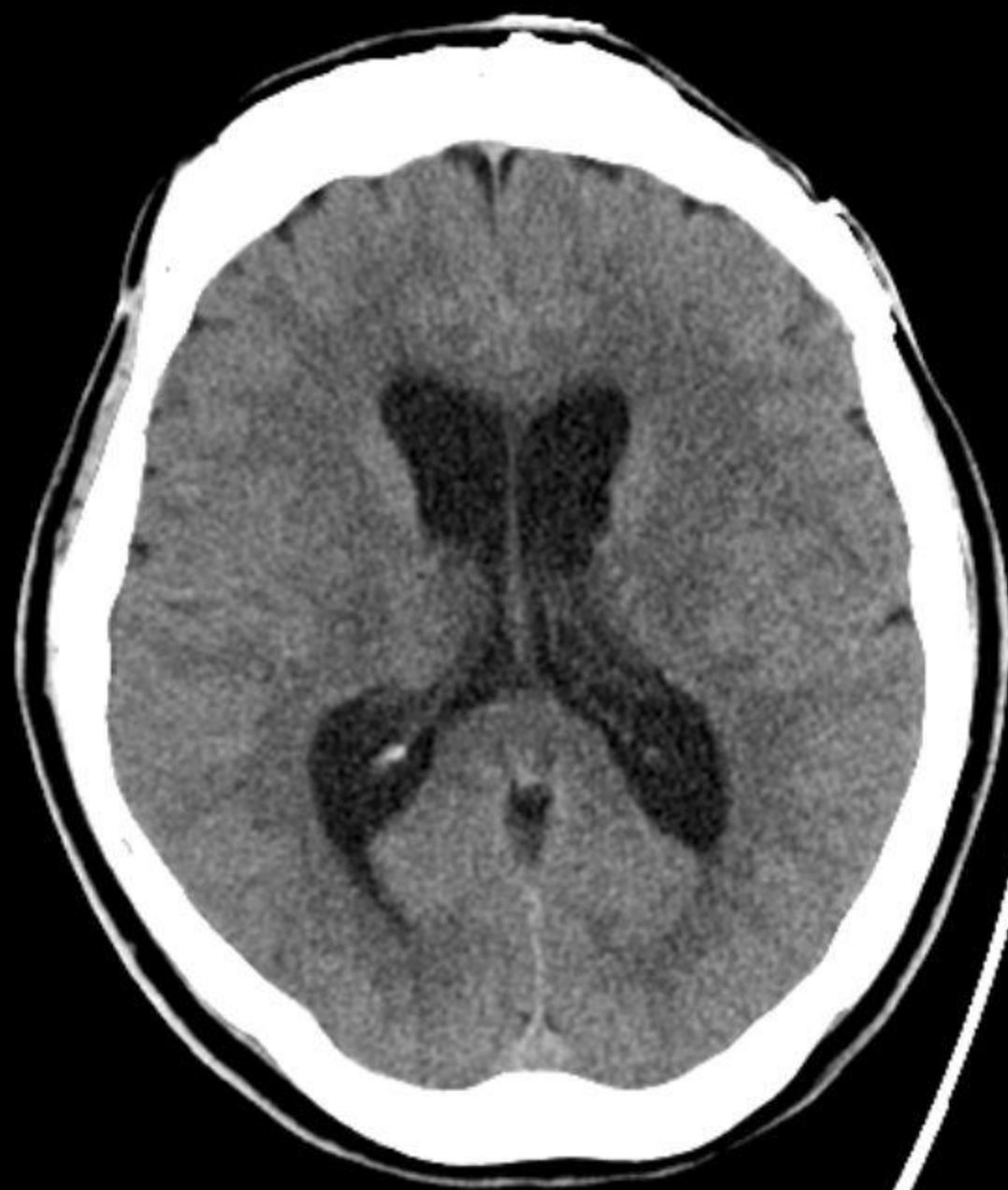

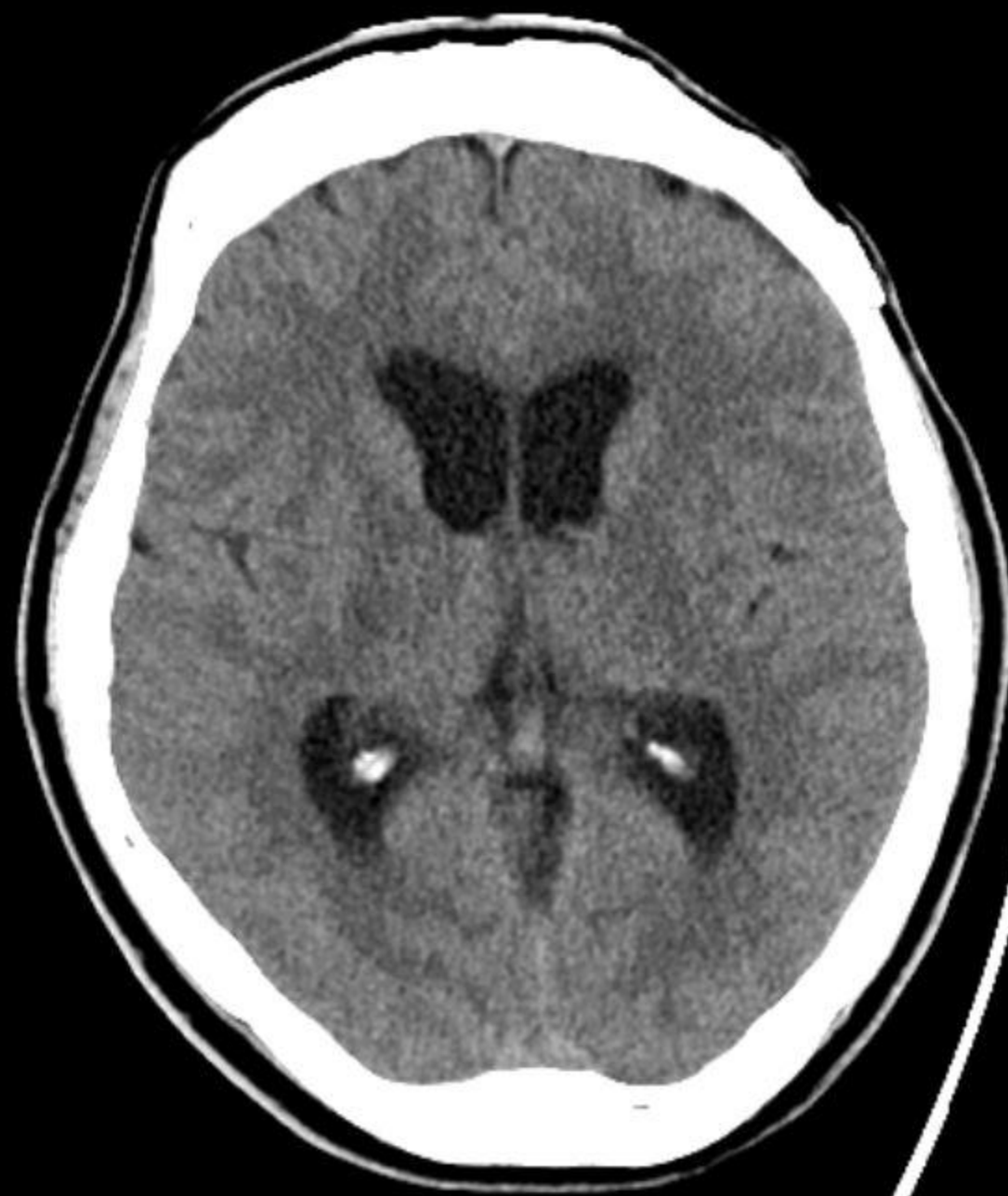

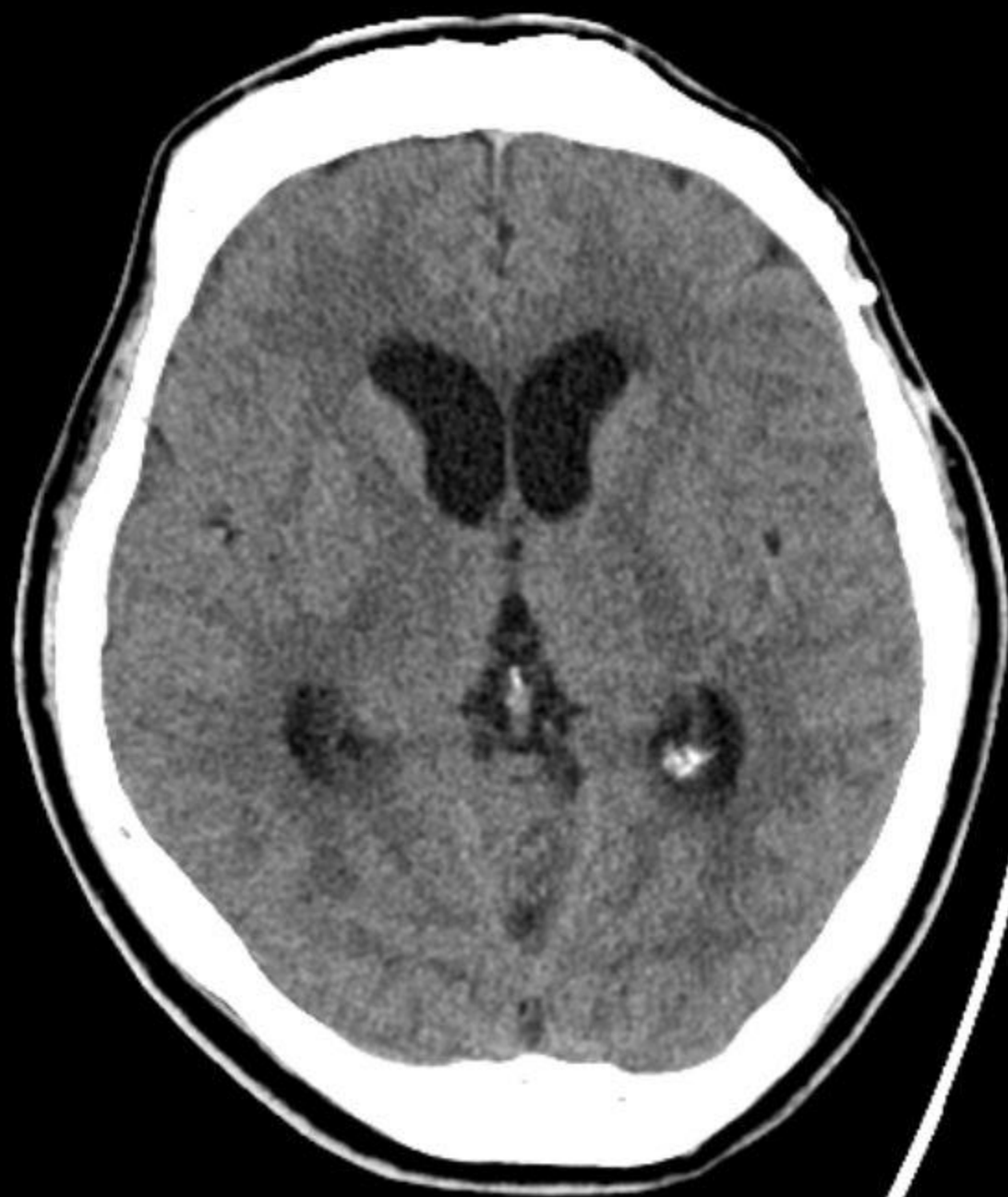

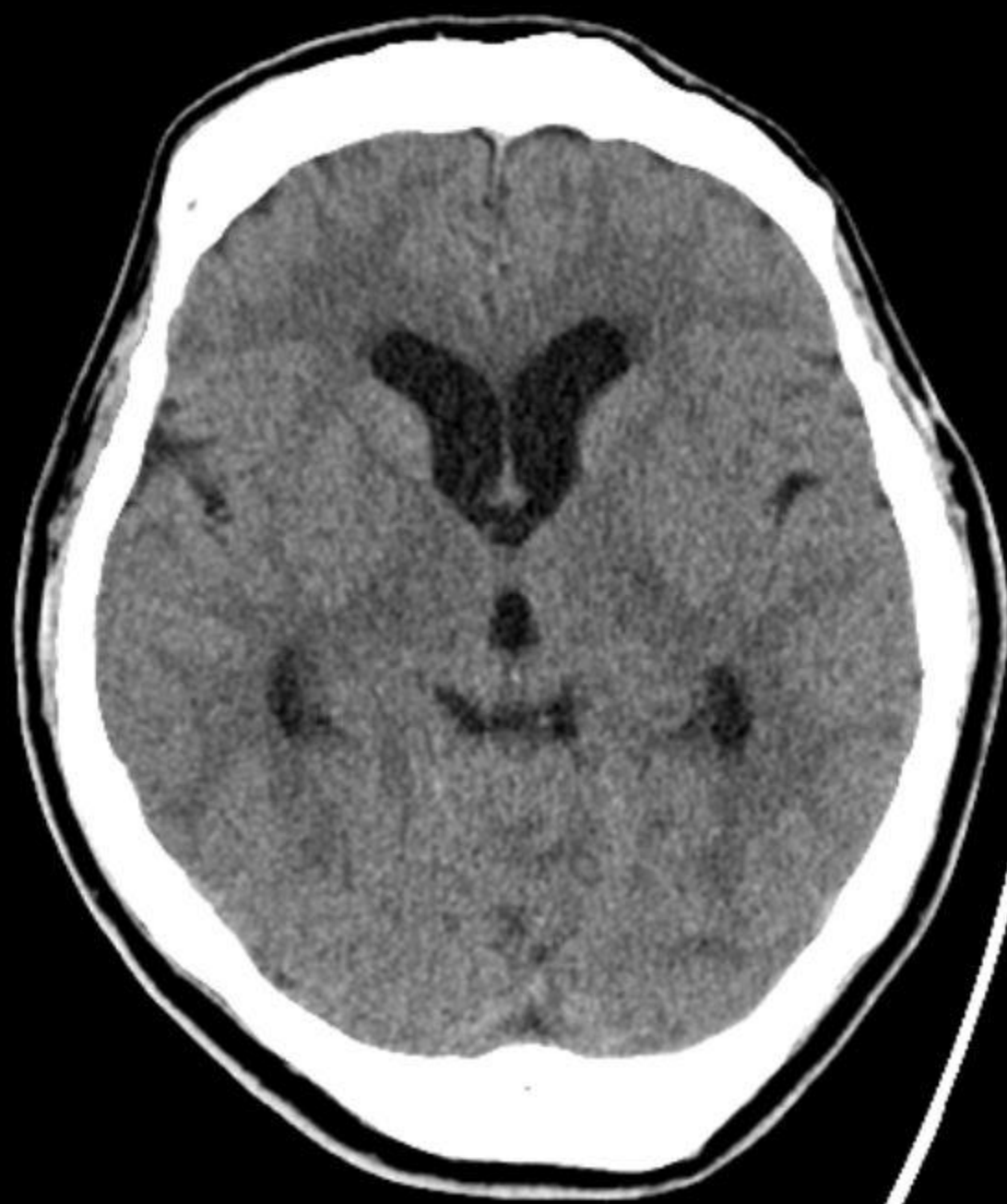

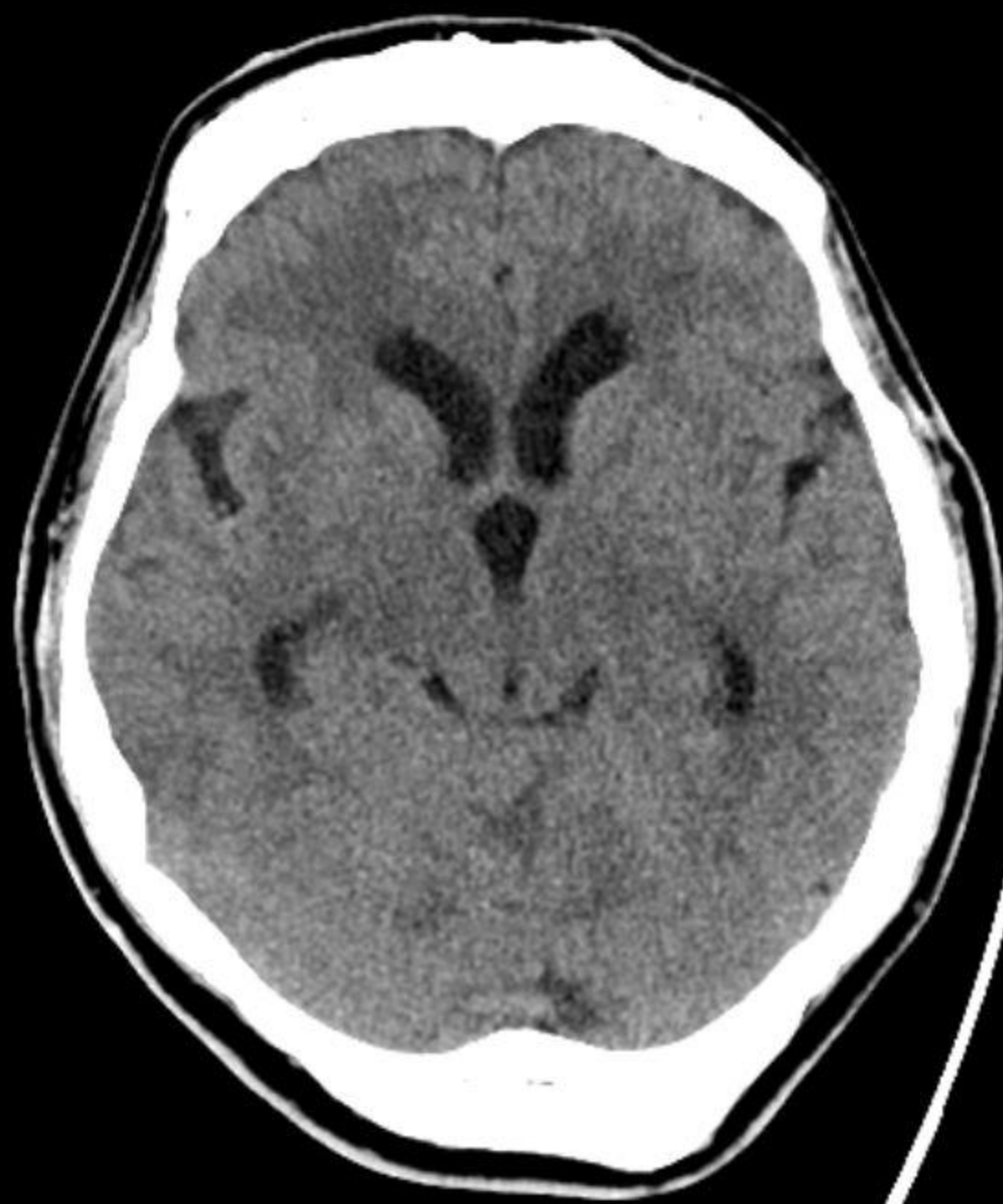

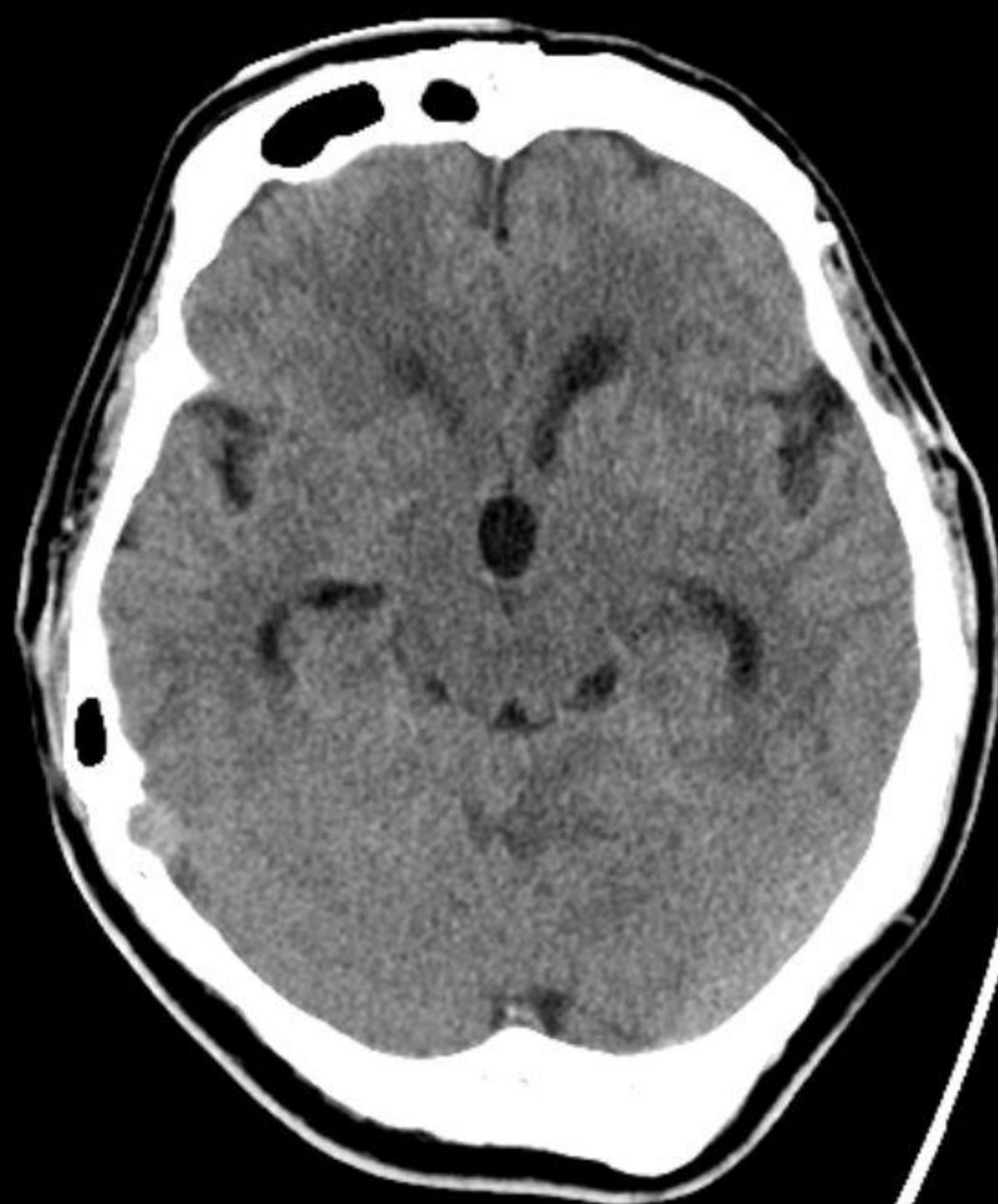

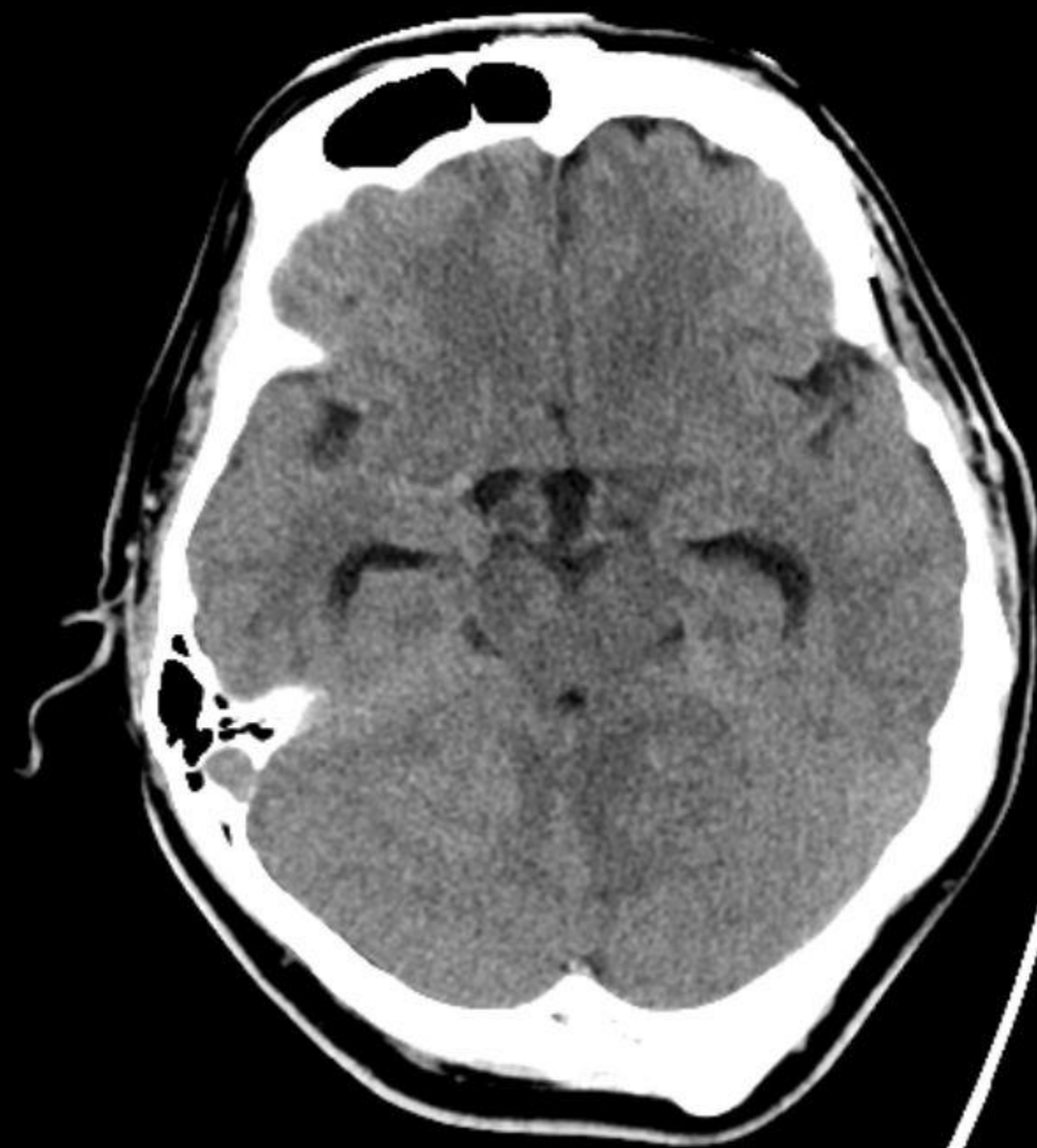

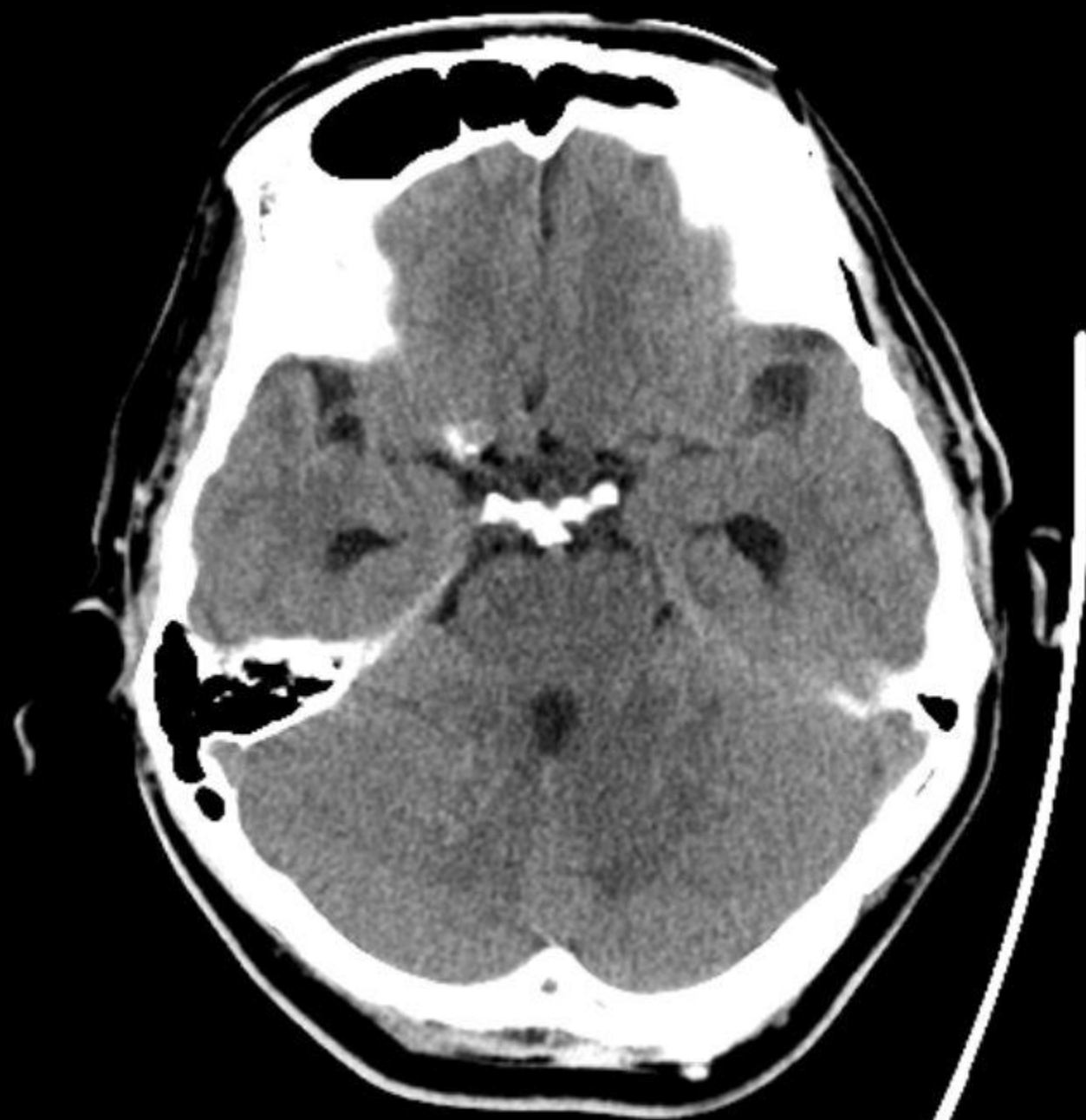

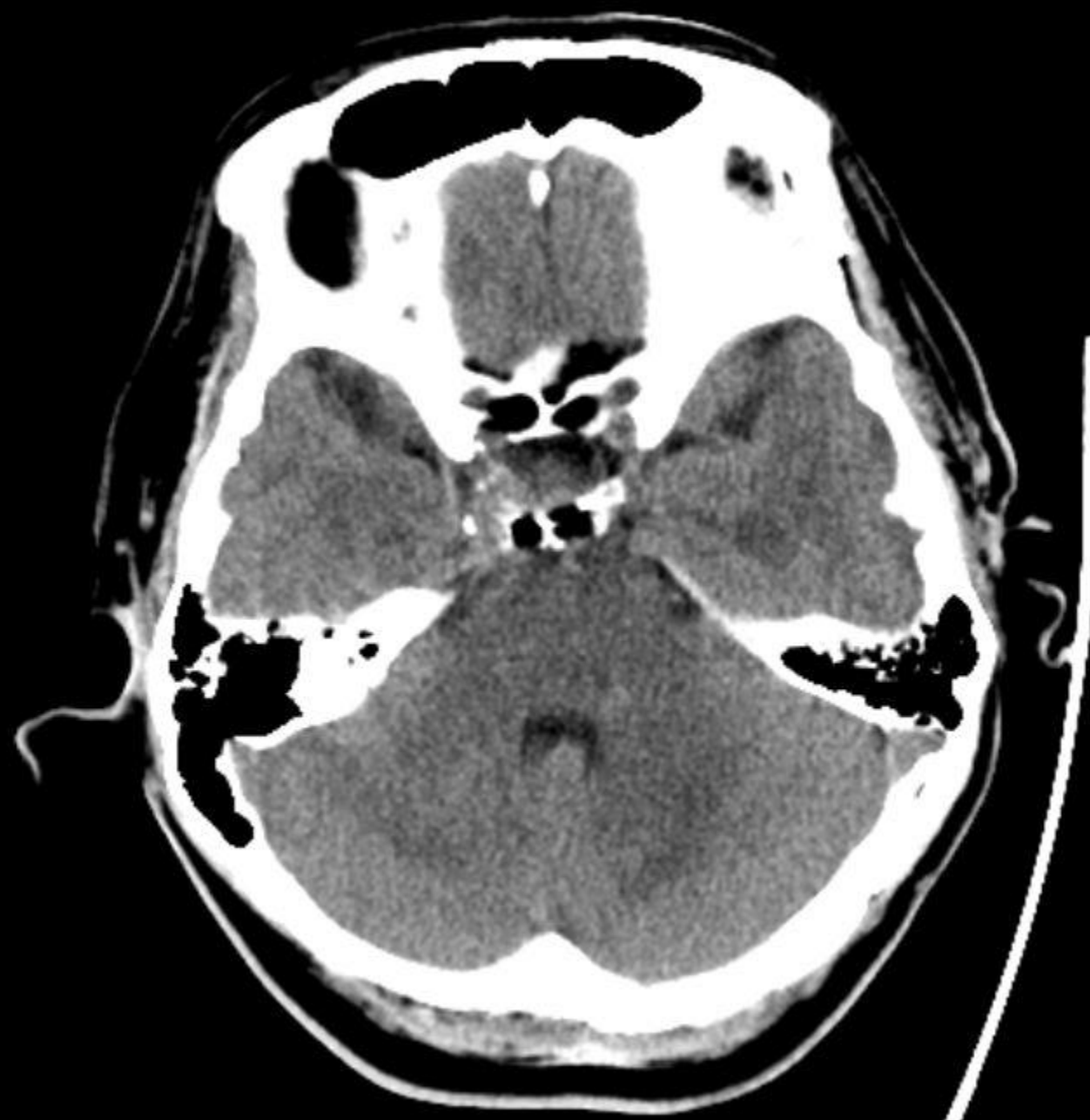

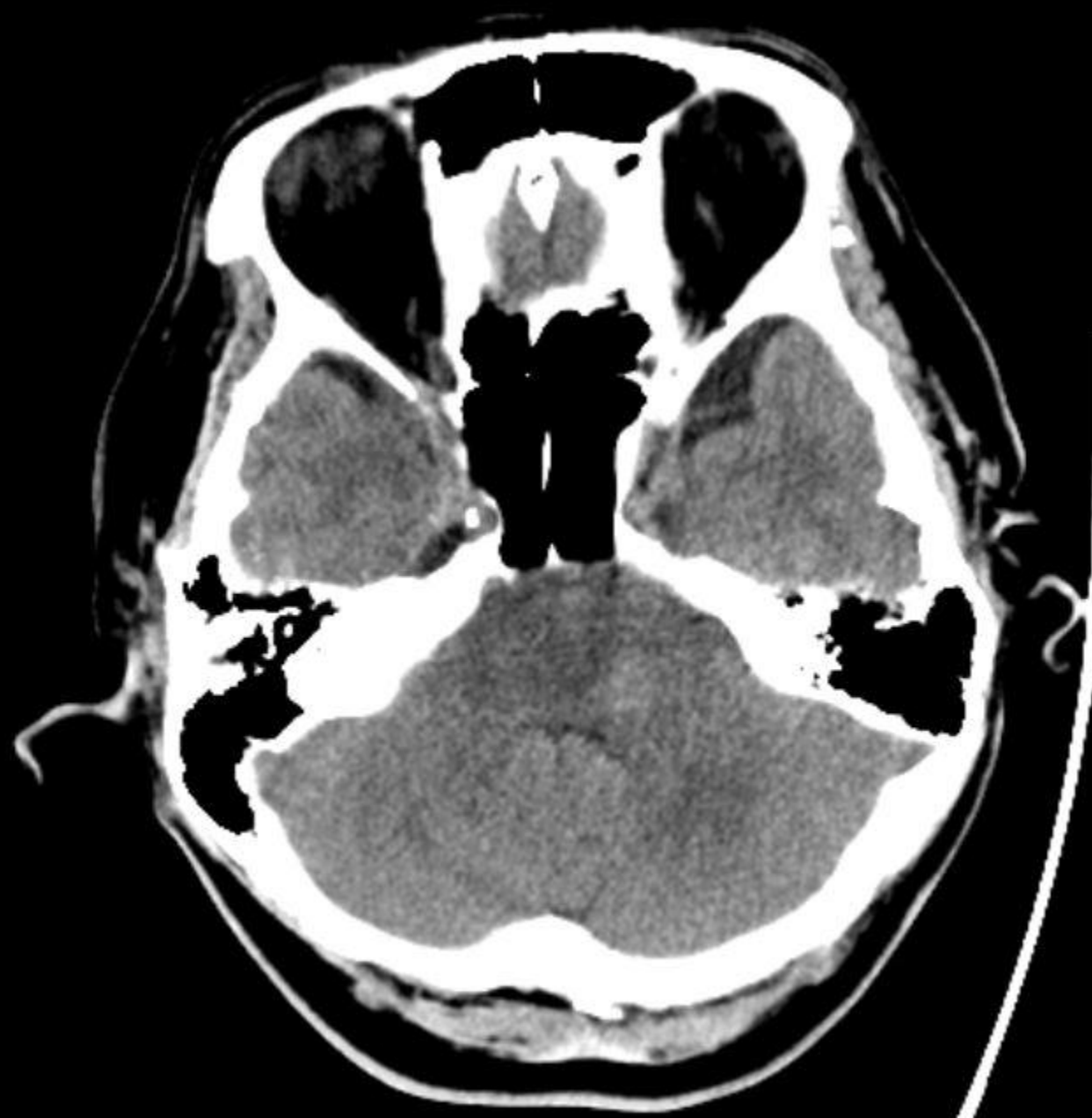

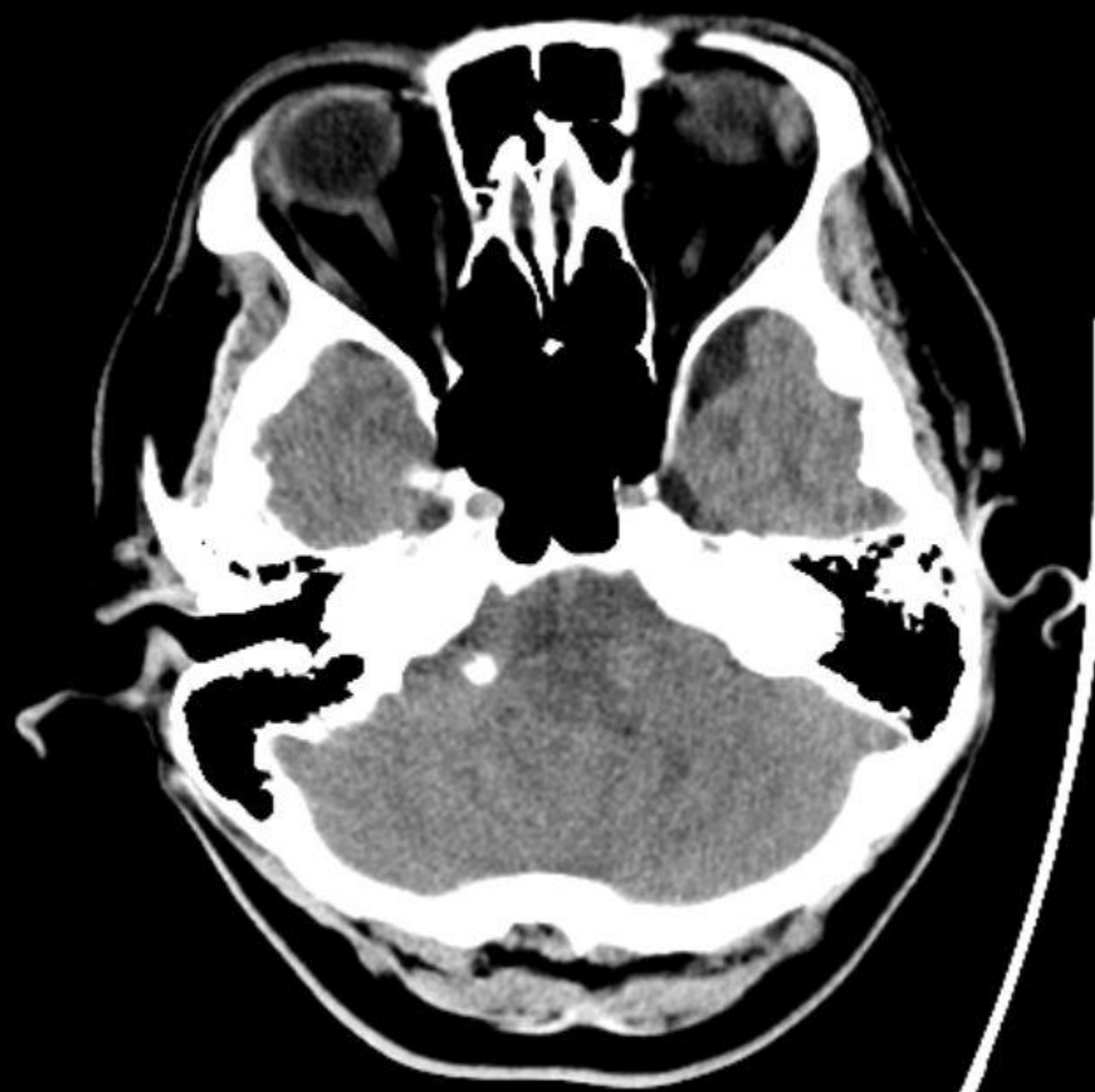

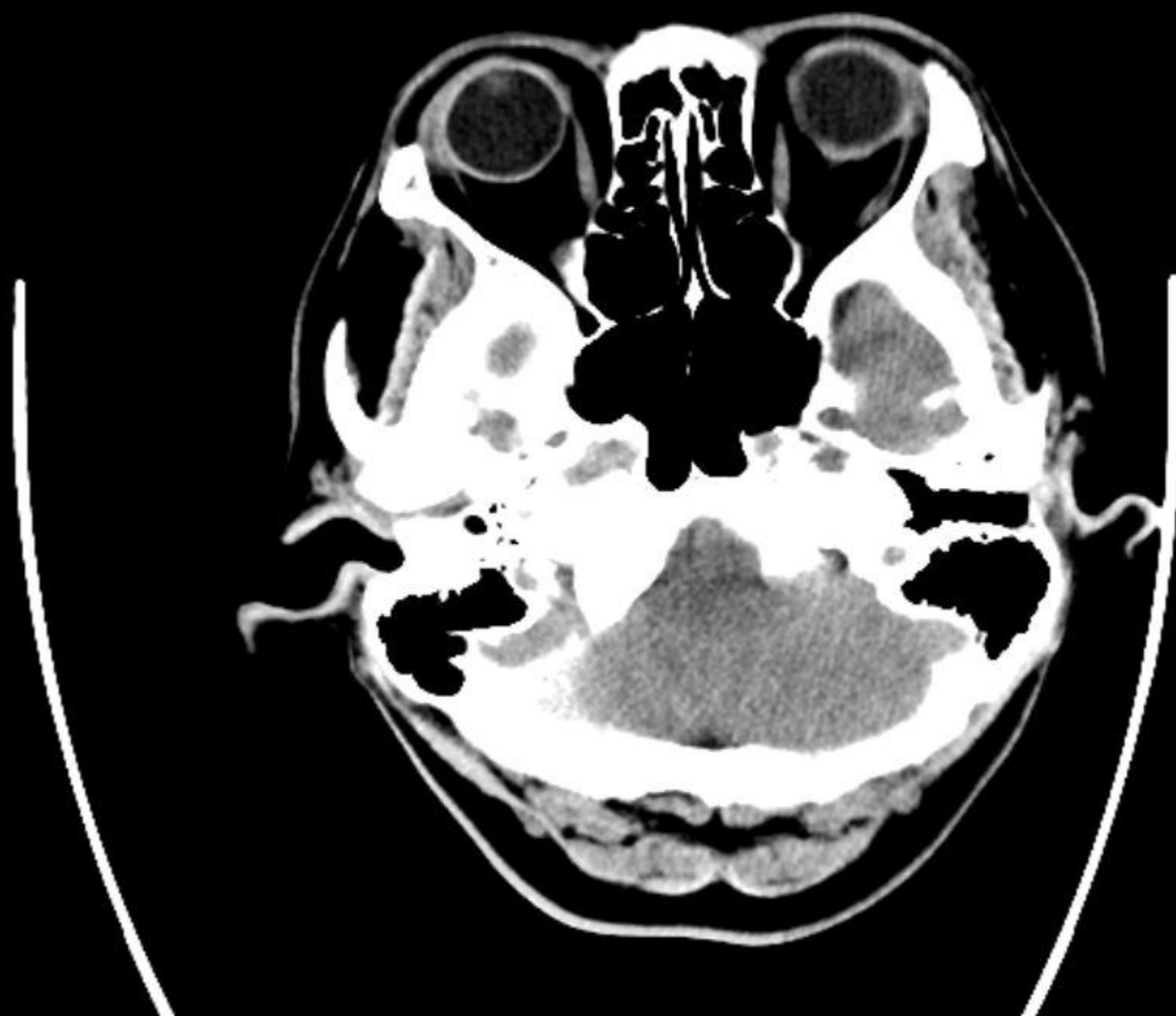

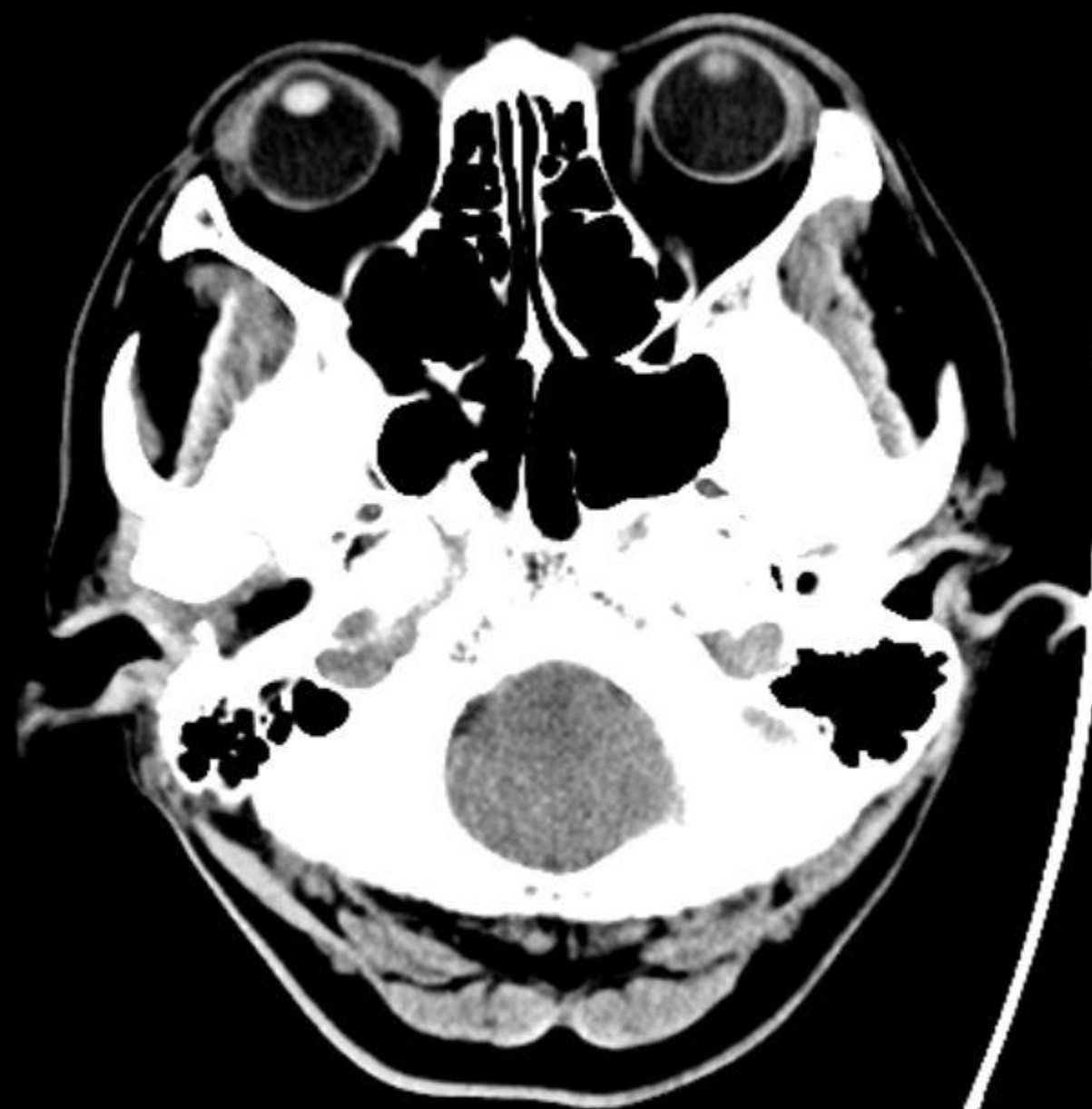

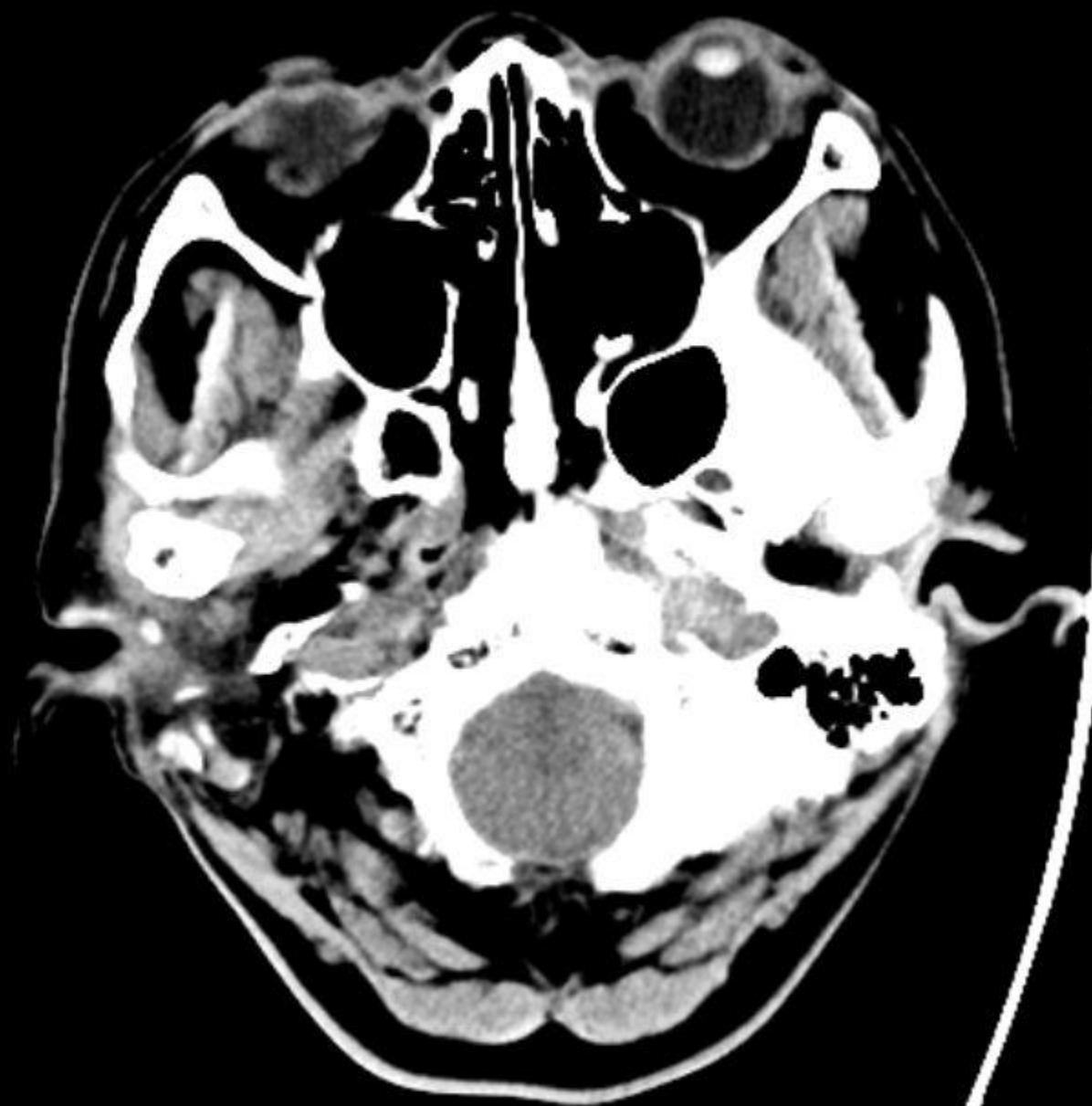

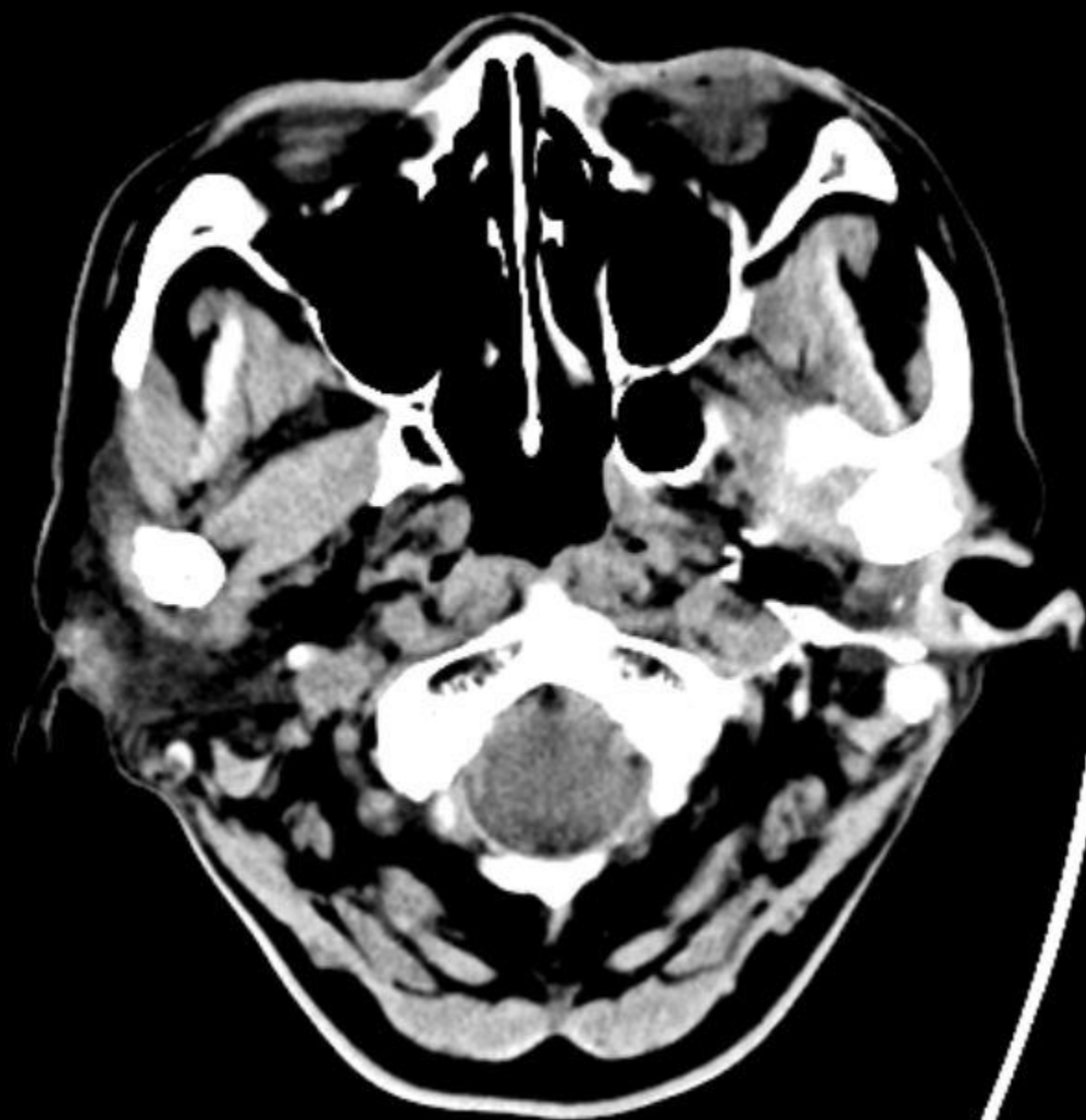

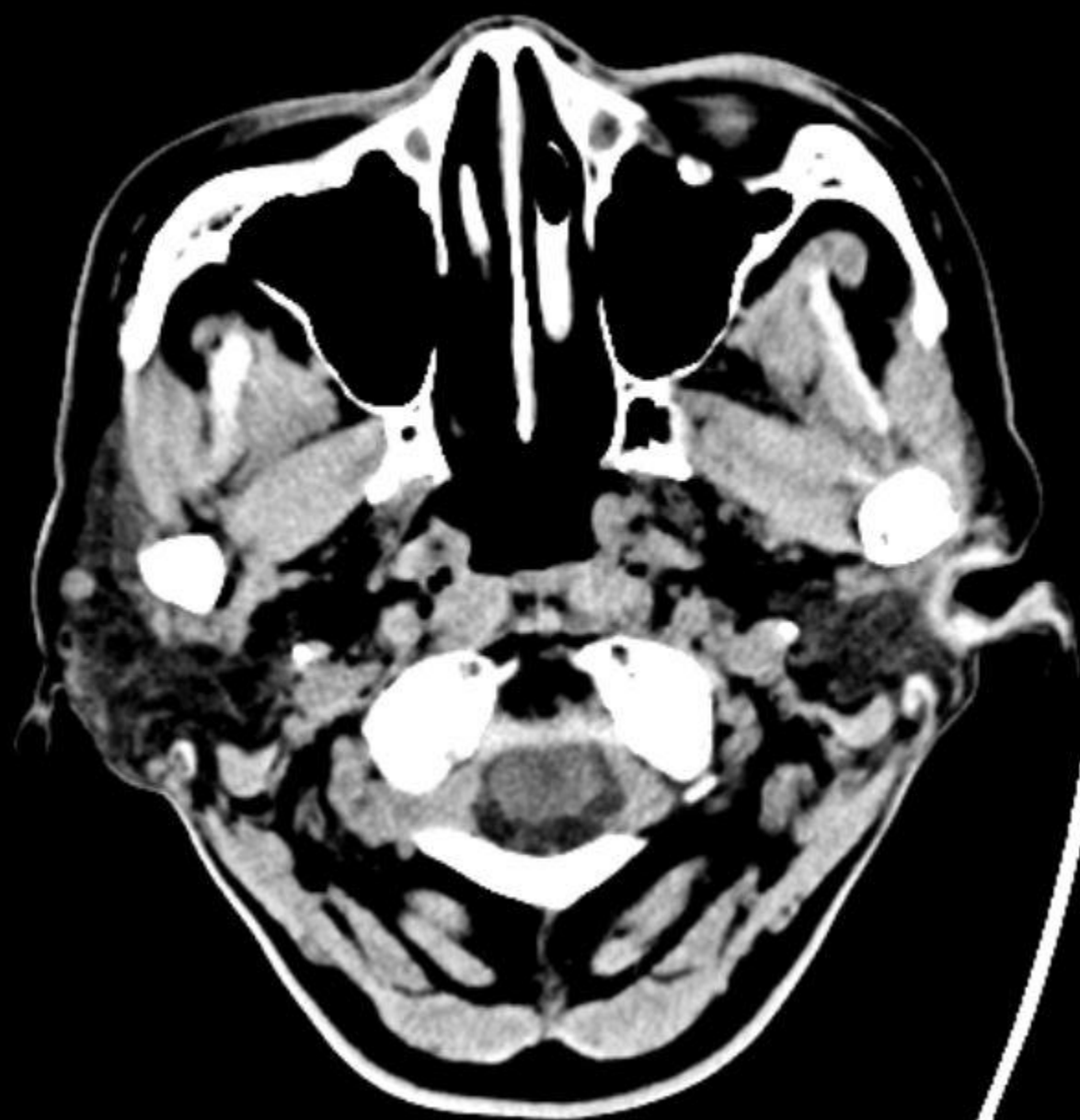

頭部MRI

T2WI

FLAIR

DWI

ADC

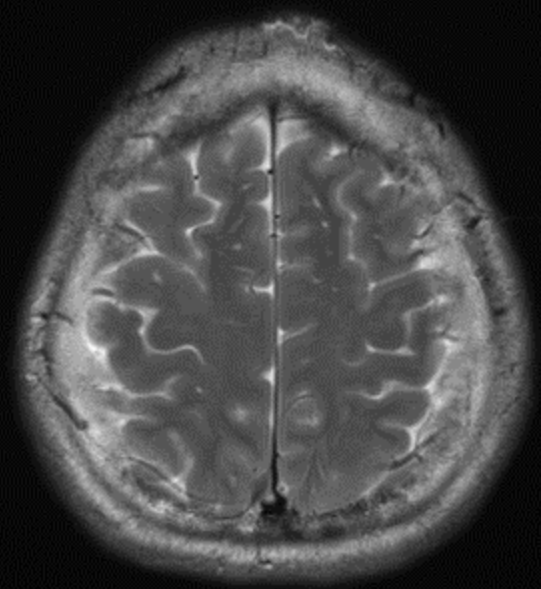

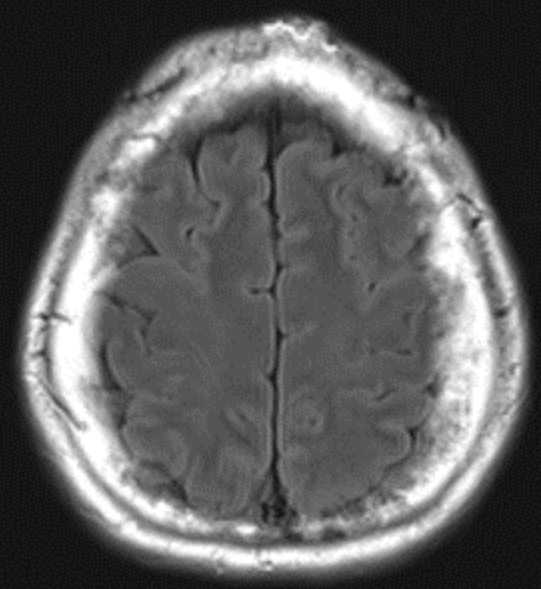

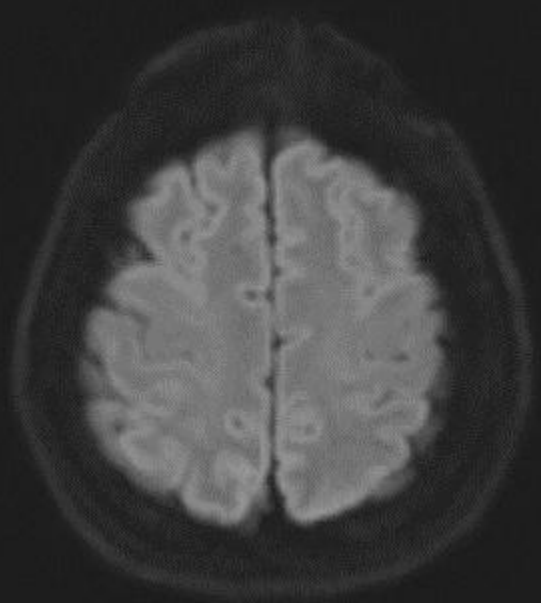

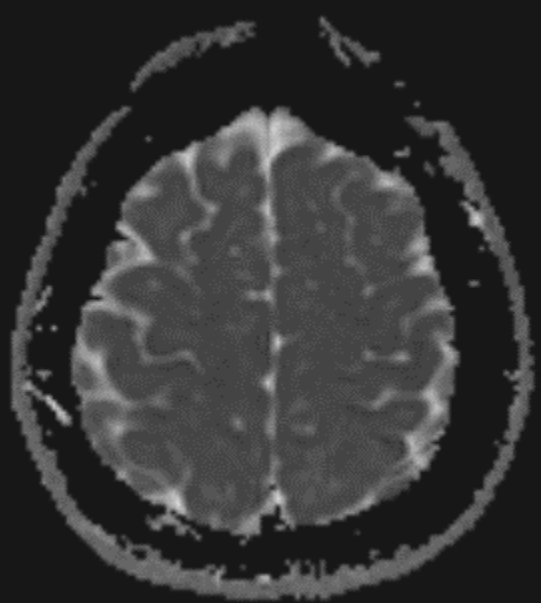

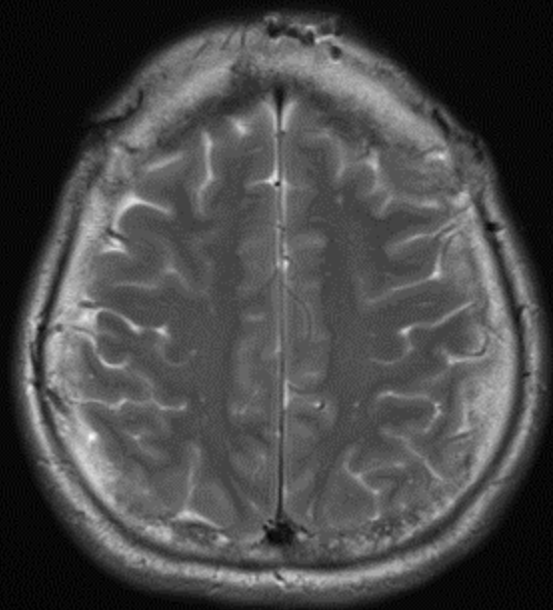

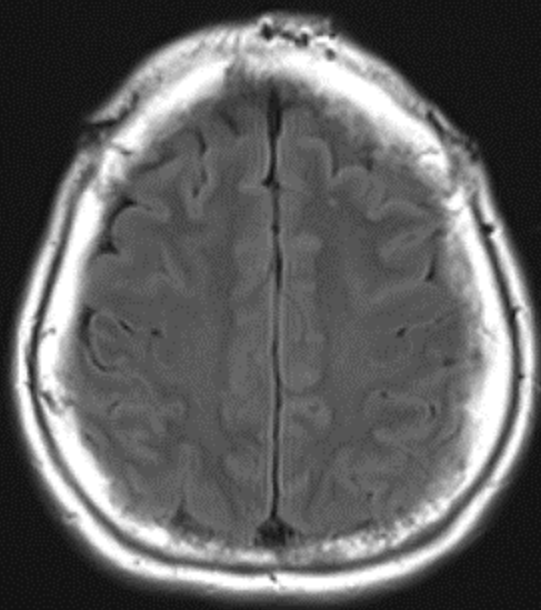

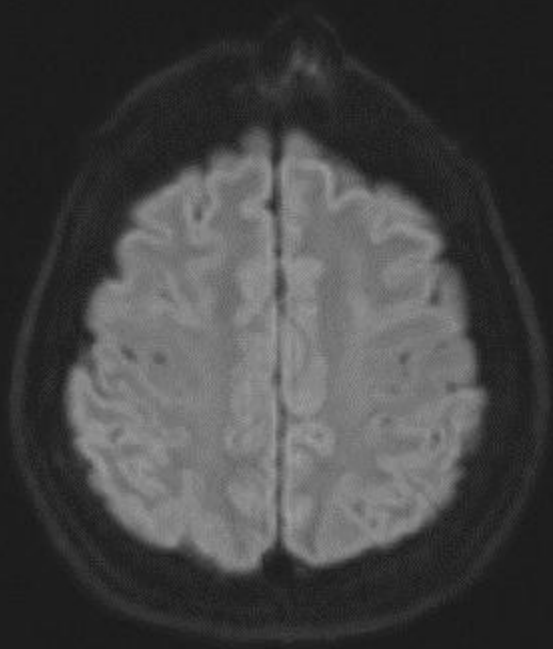

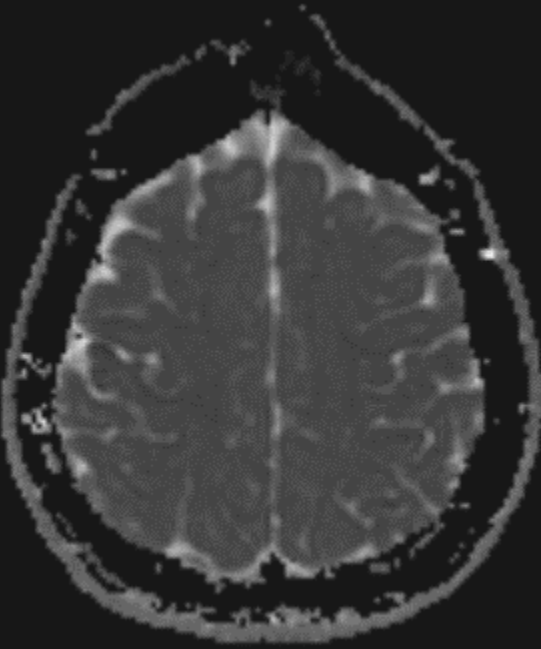

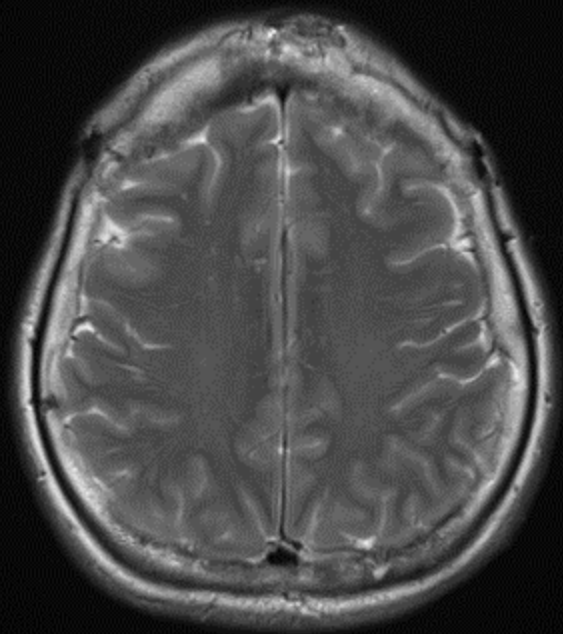

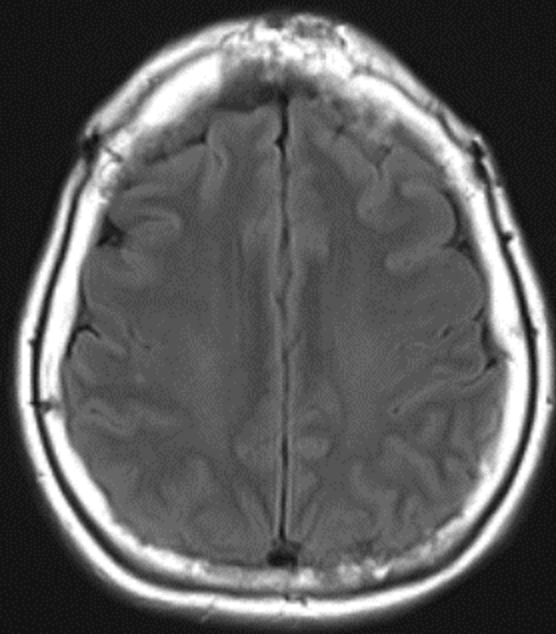

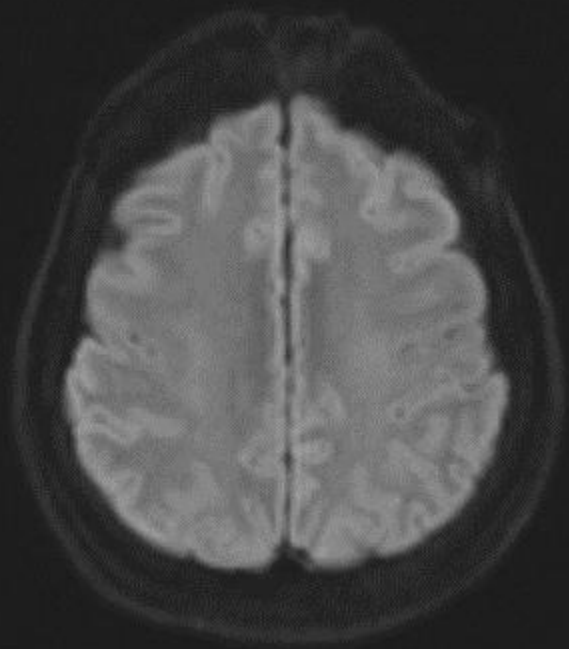

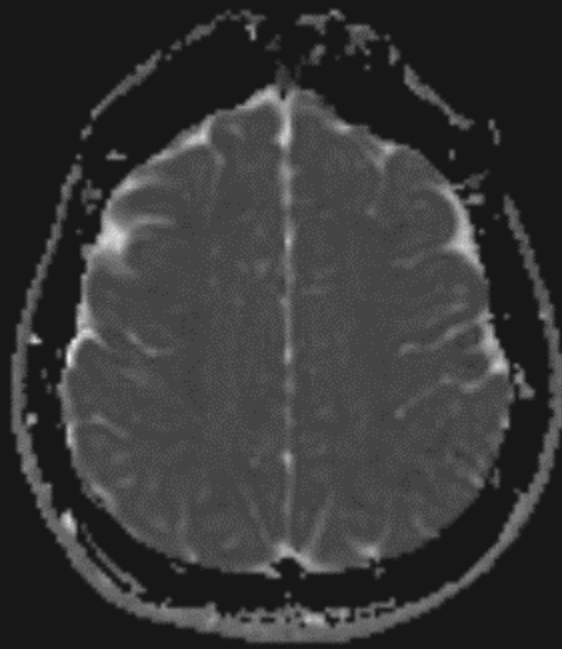

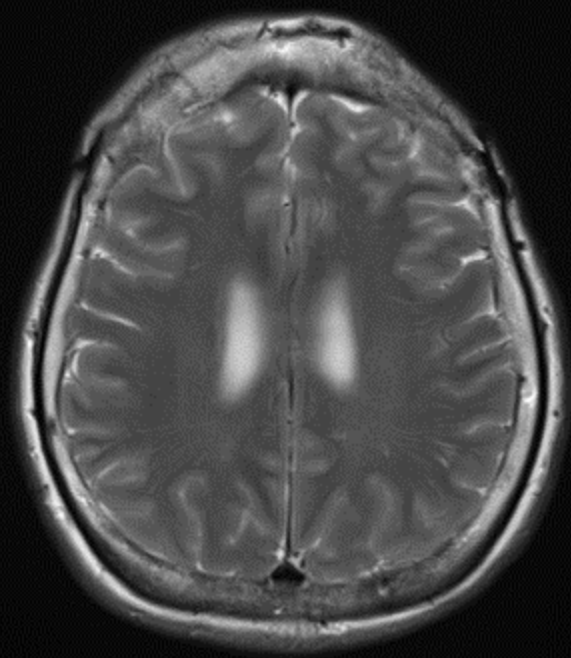

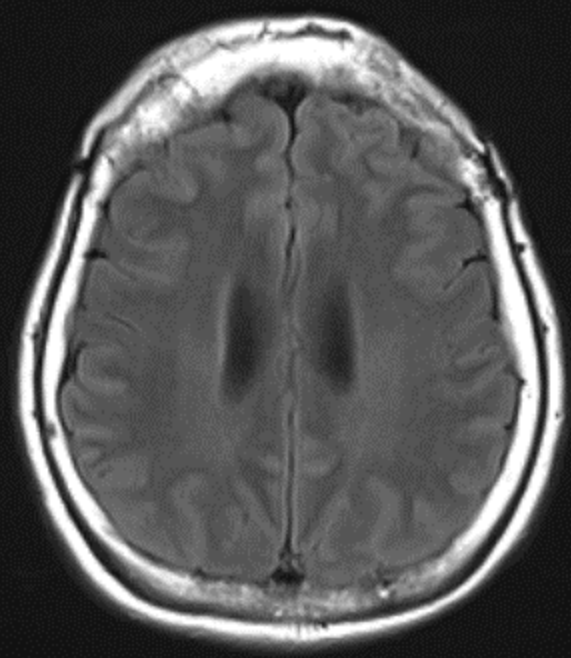

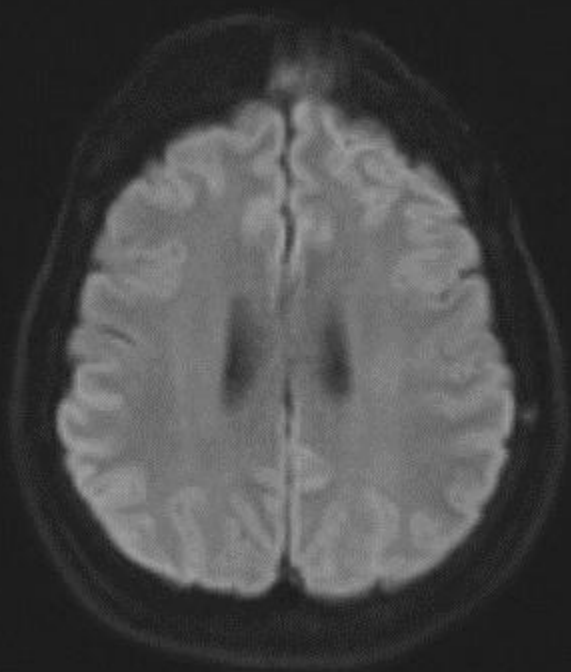

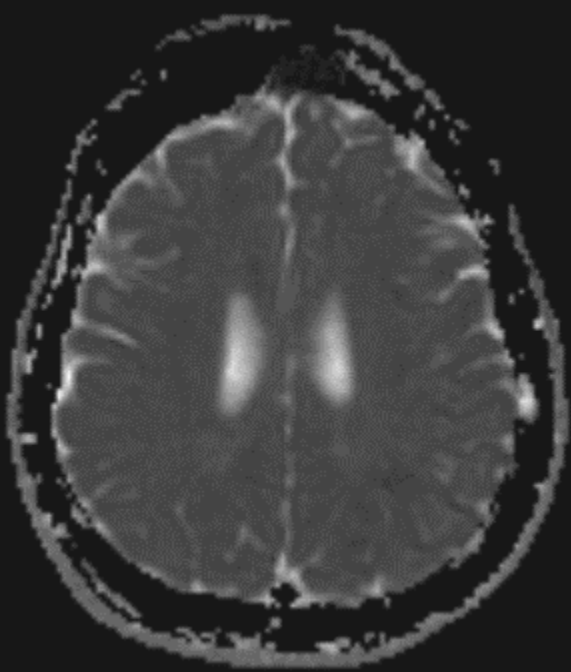

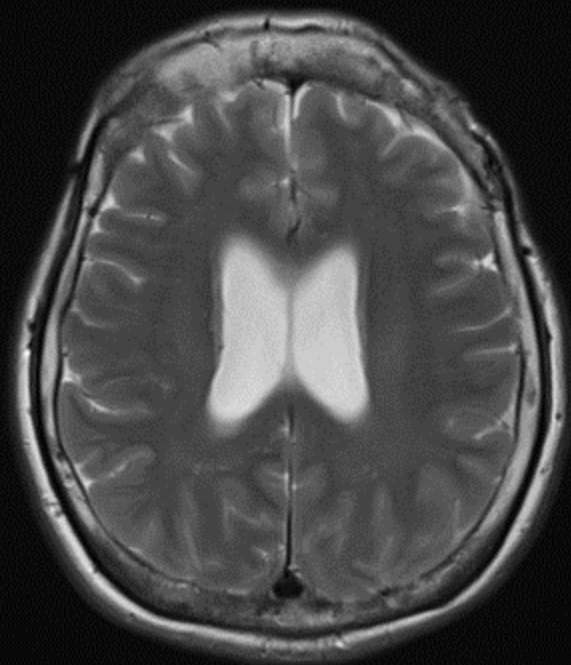

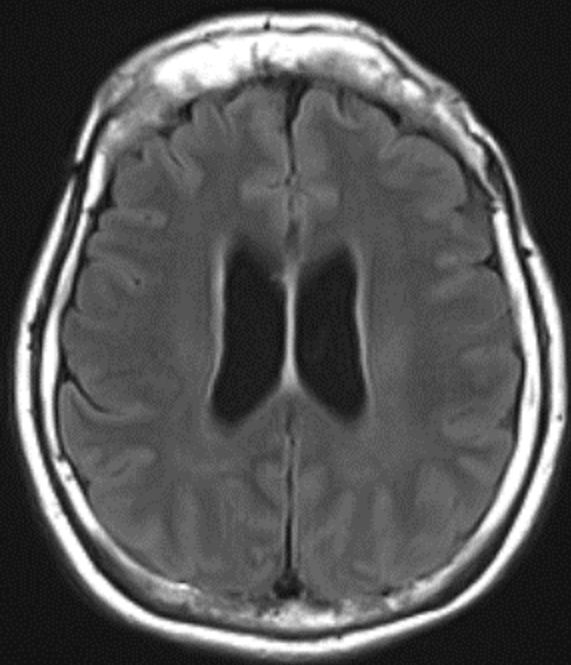

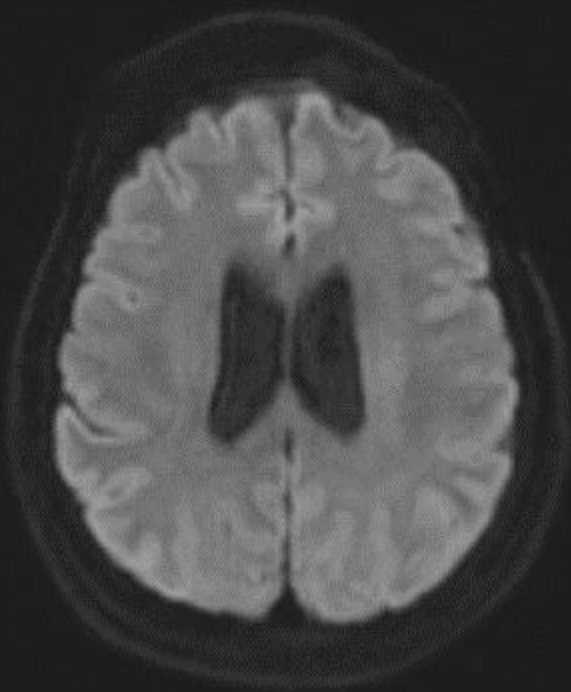

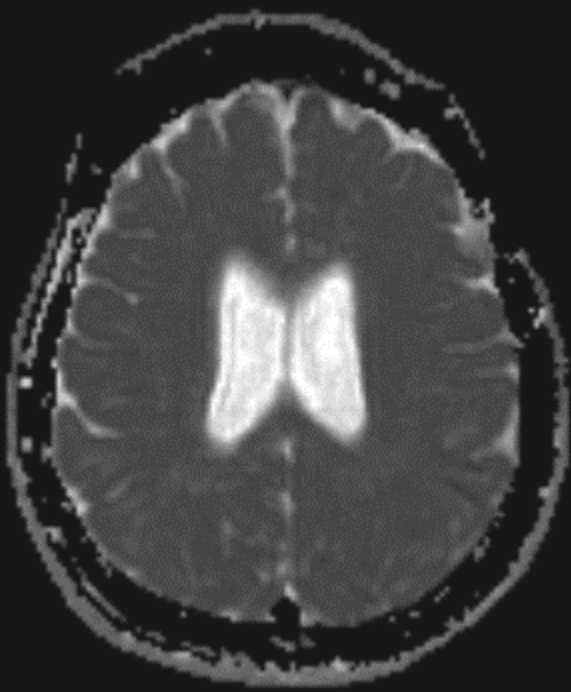

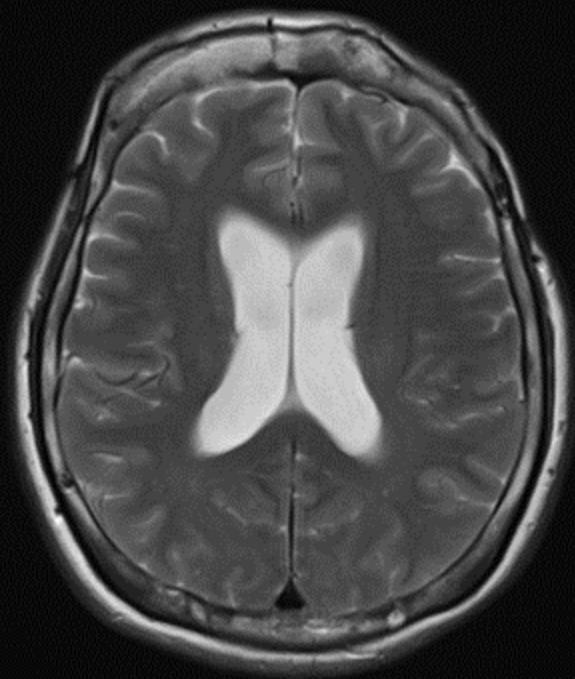

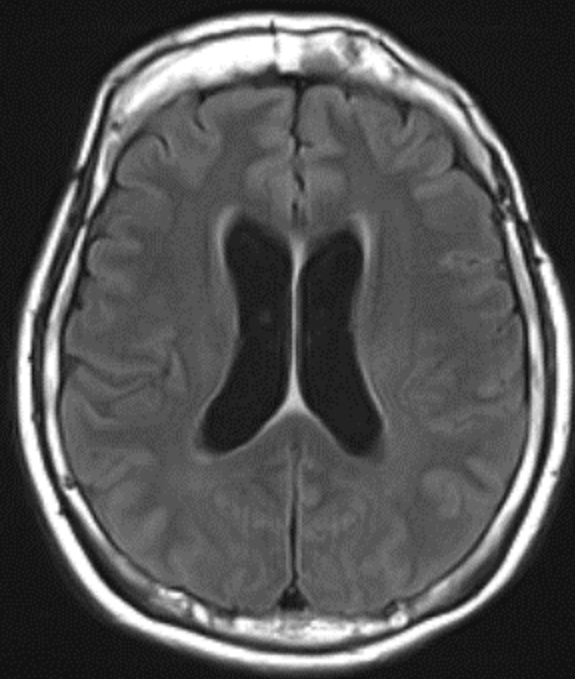

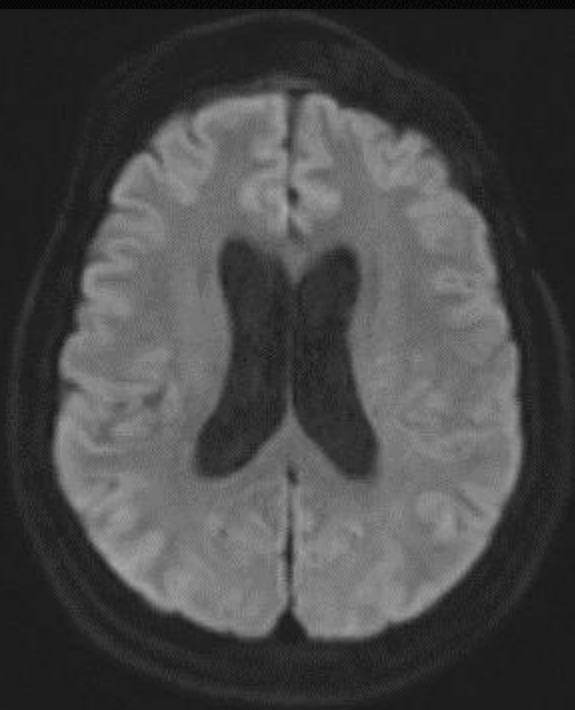

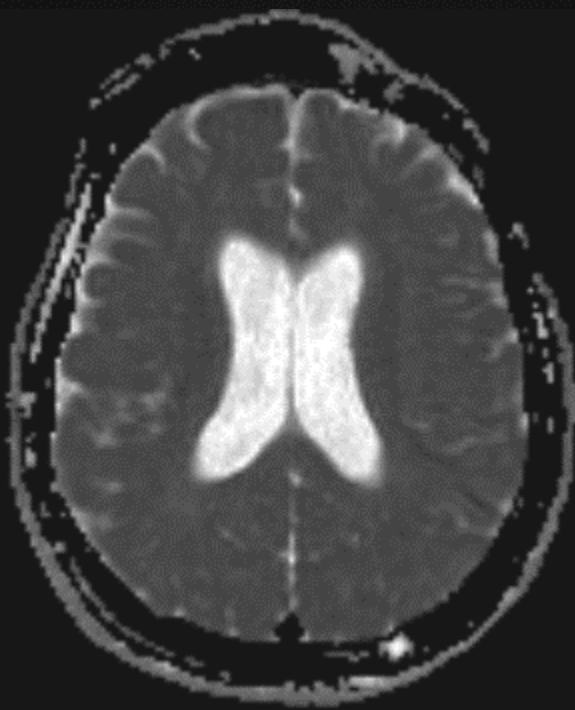

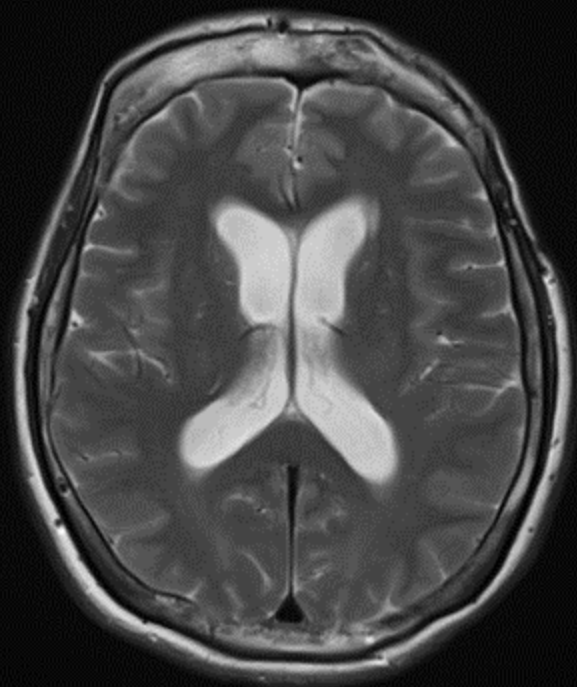

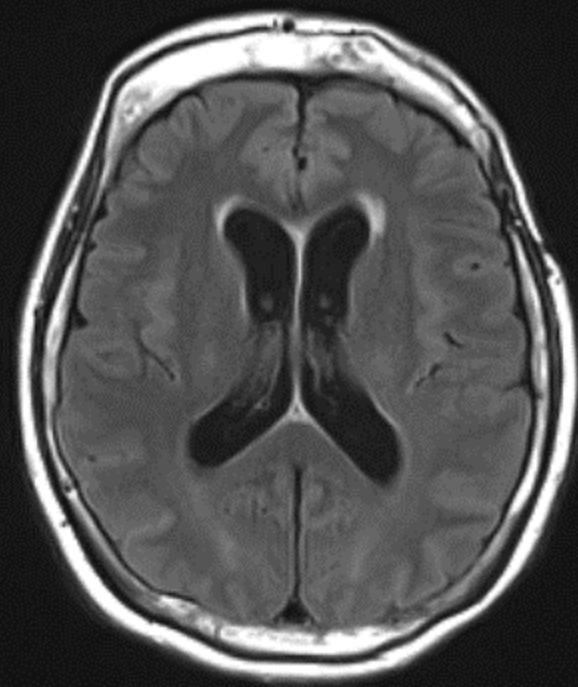

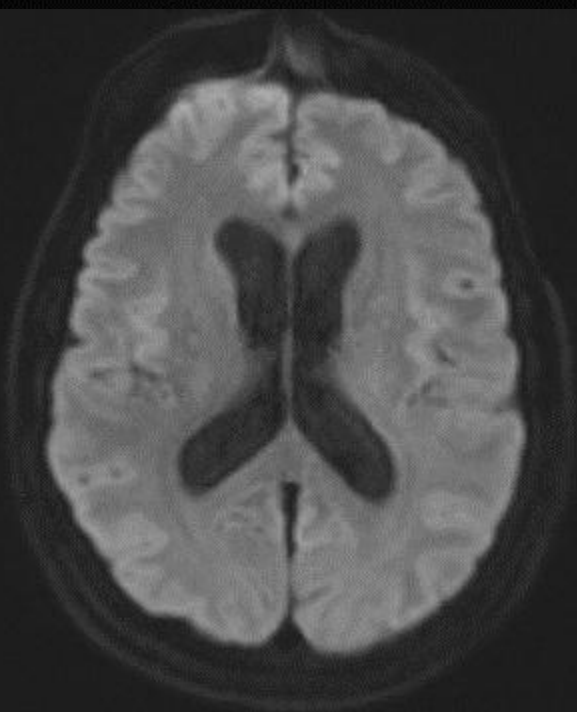

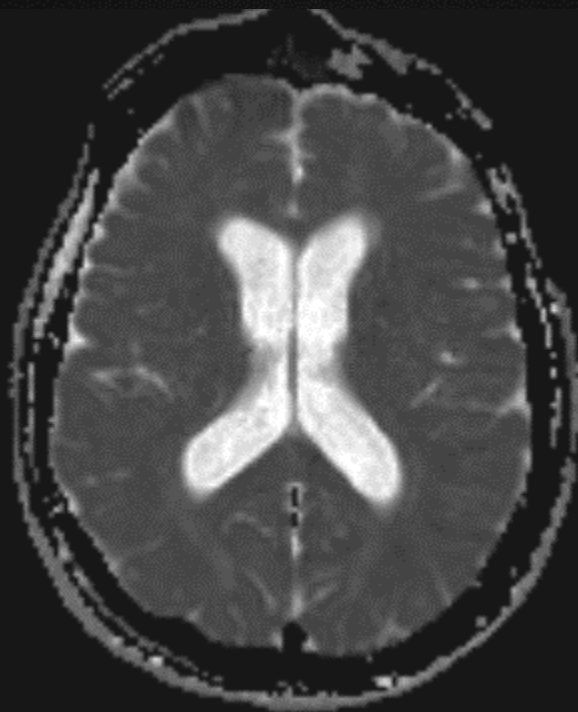

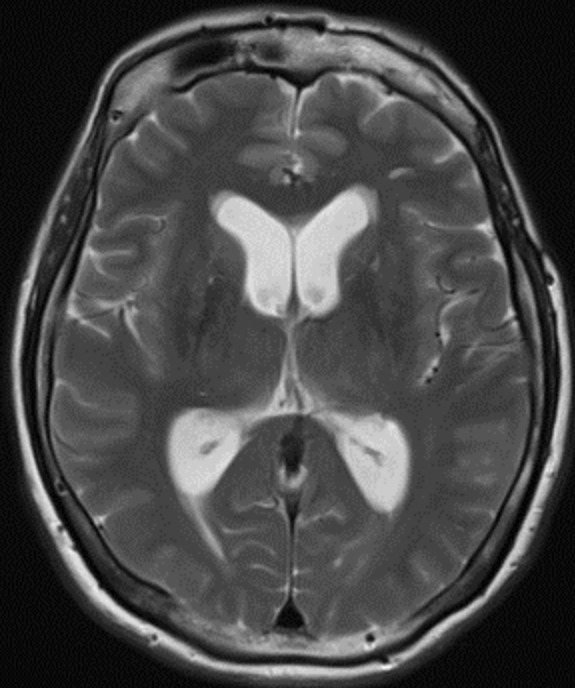

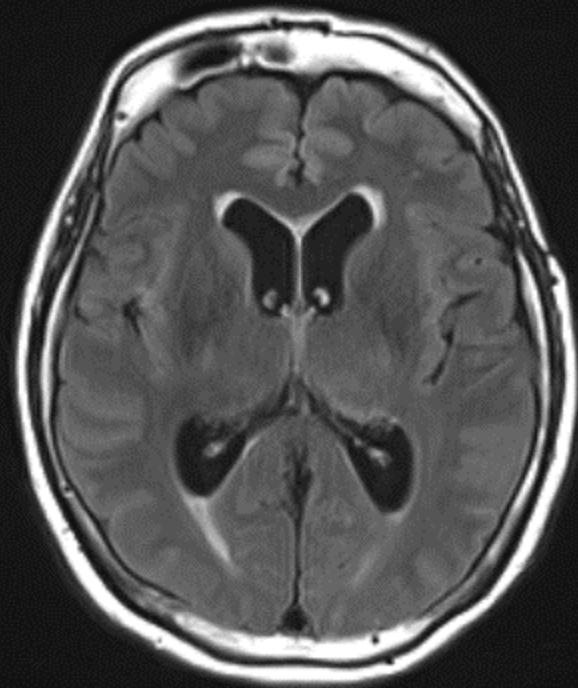

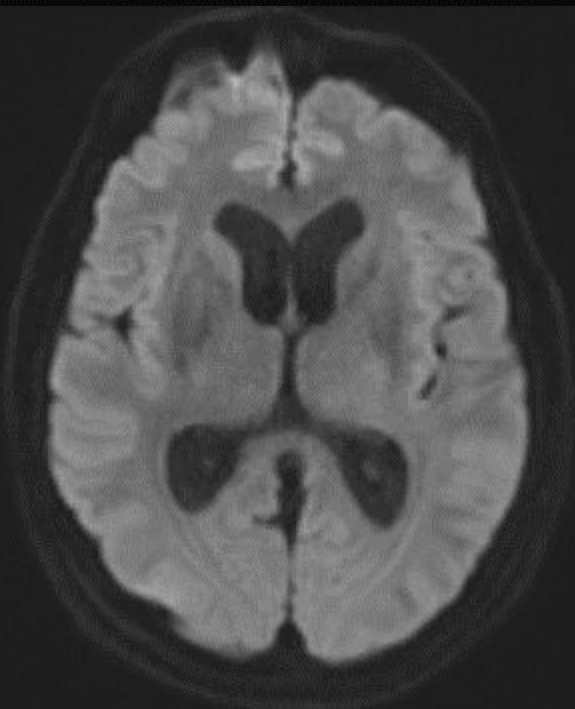

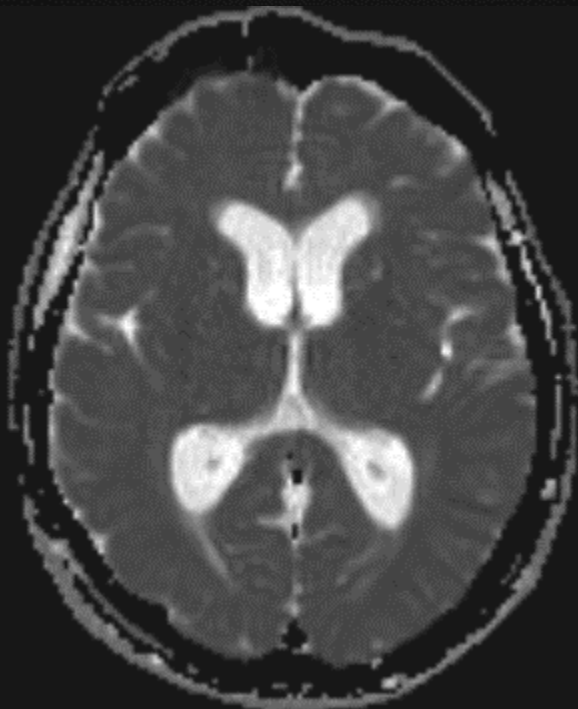

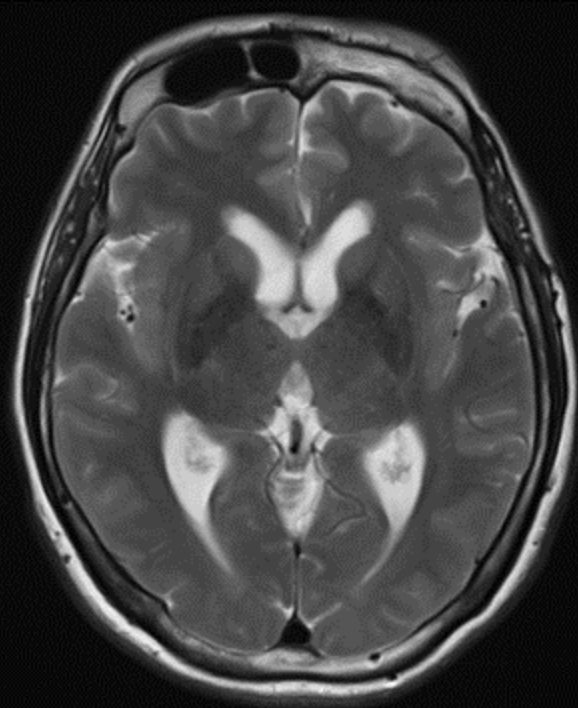

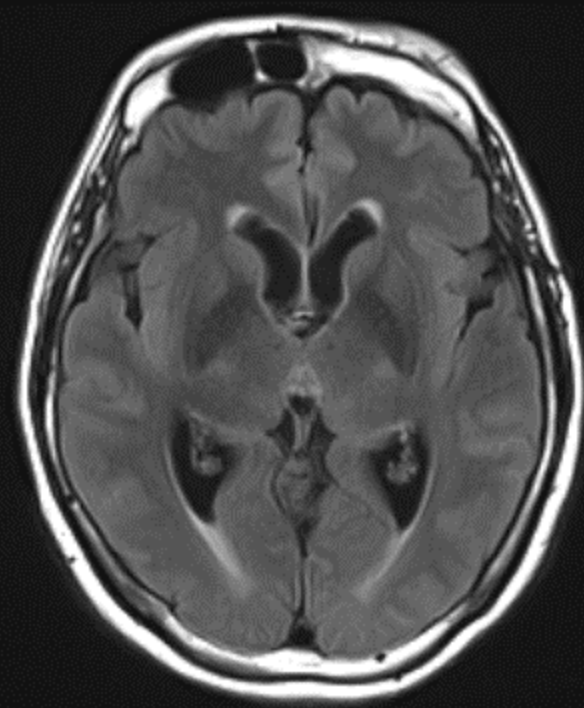

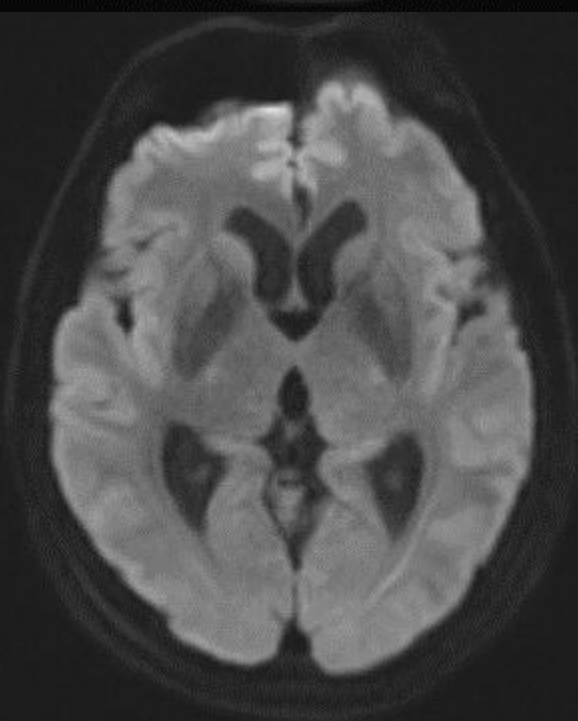

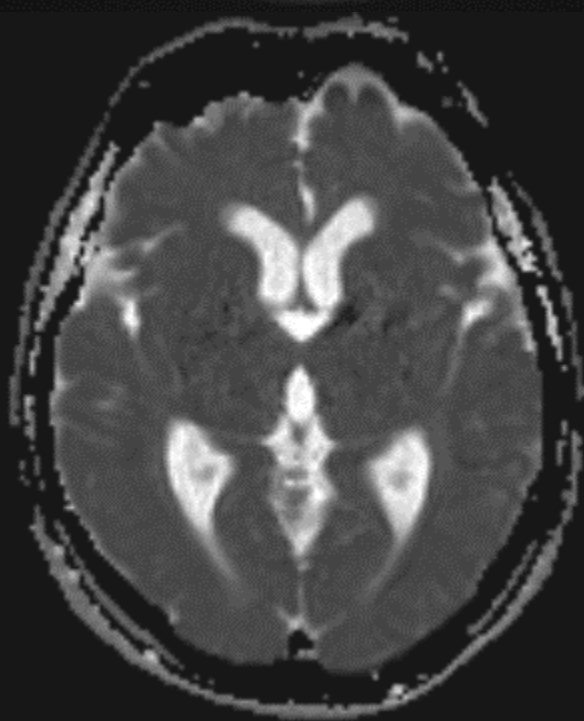

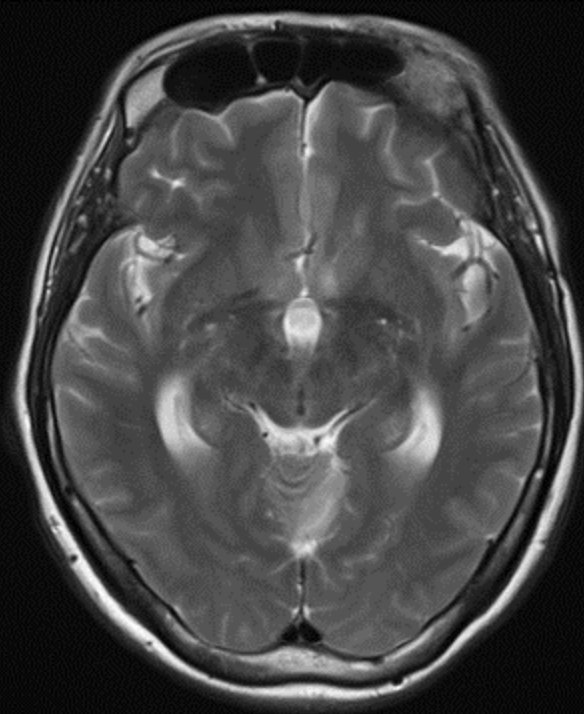

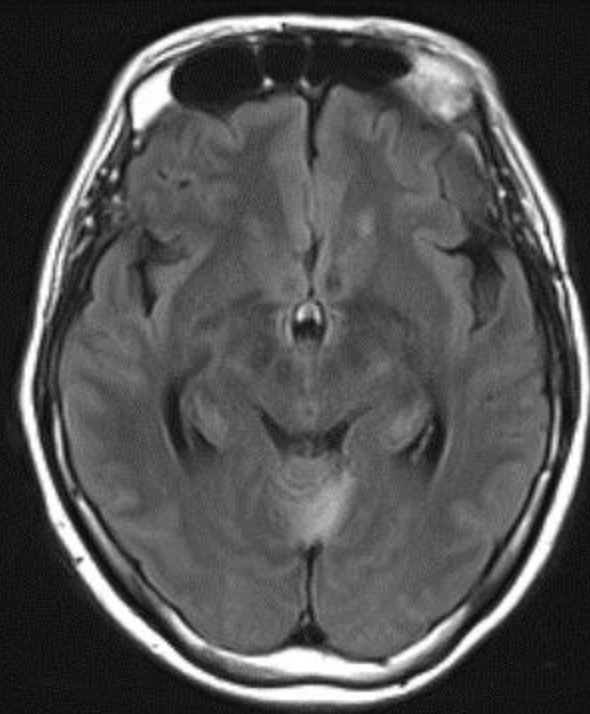

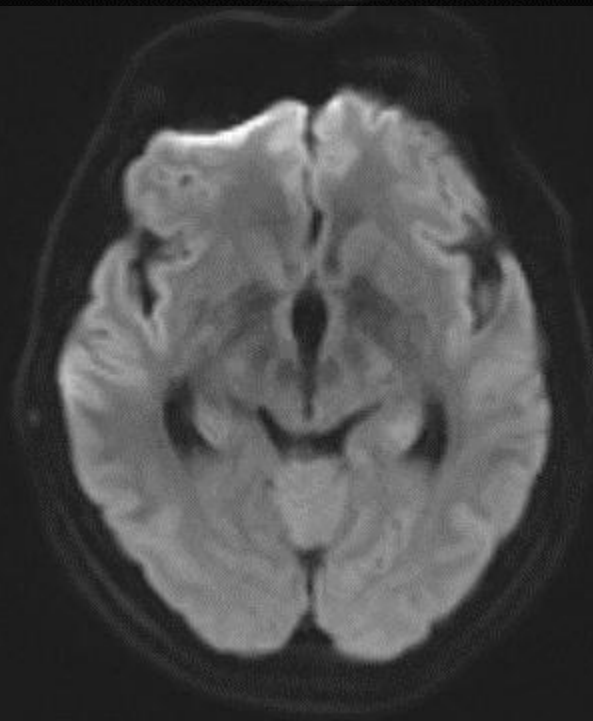

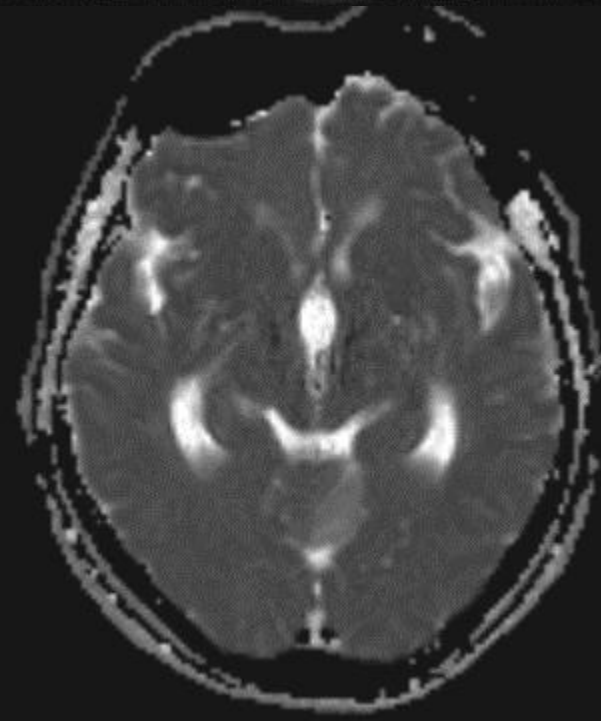

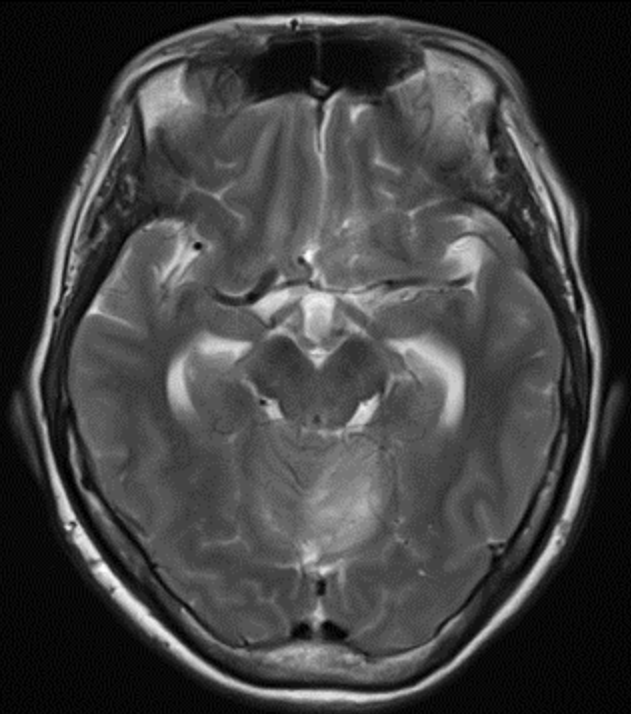

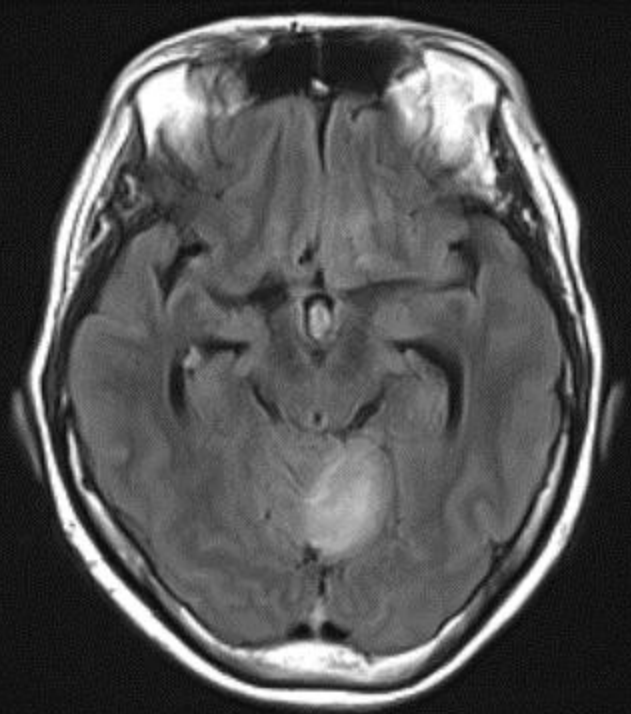

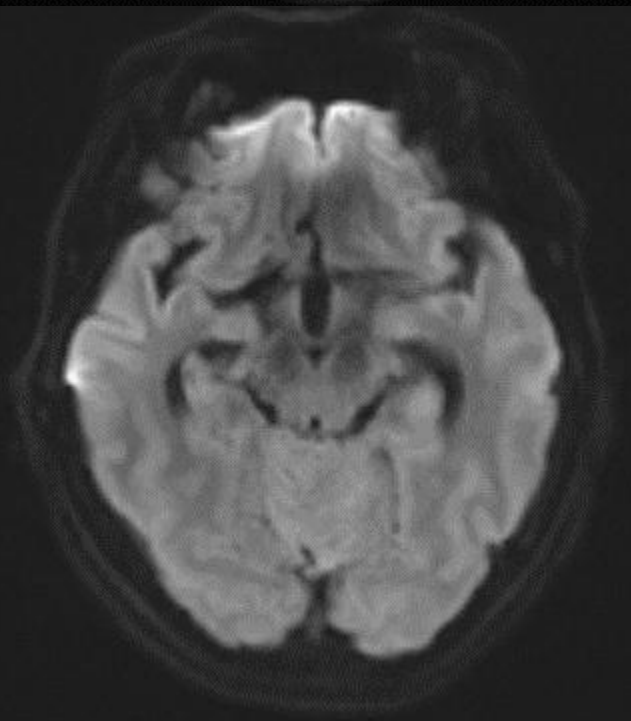

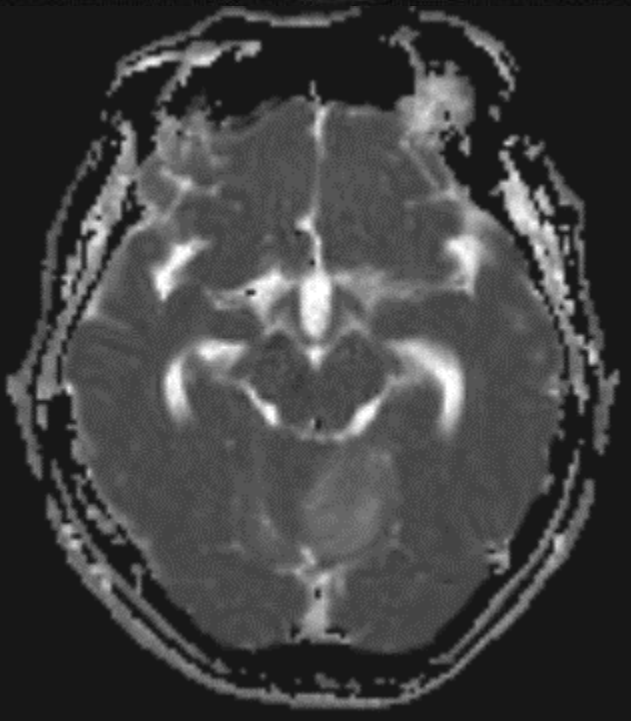

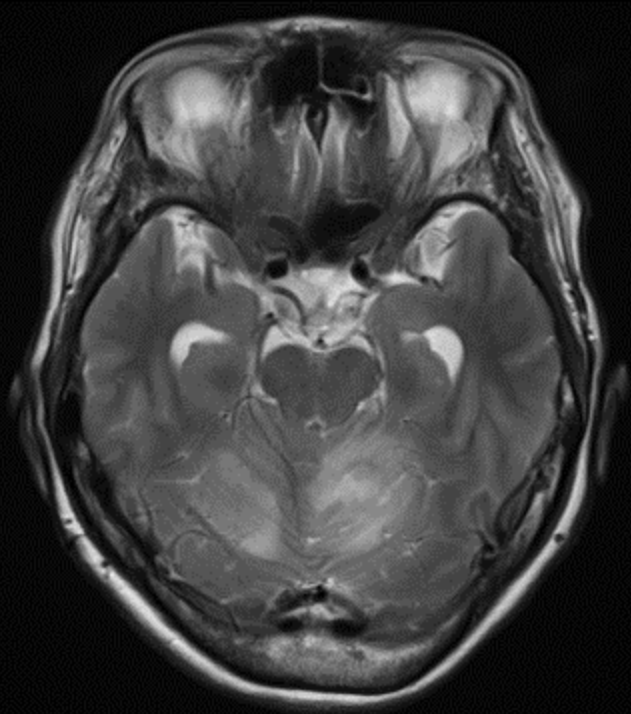

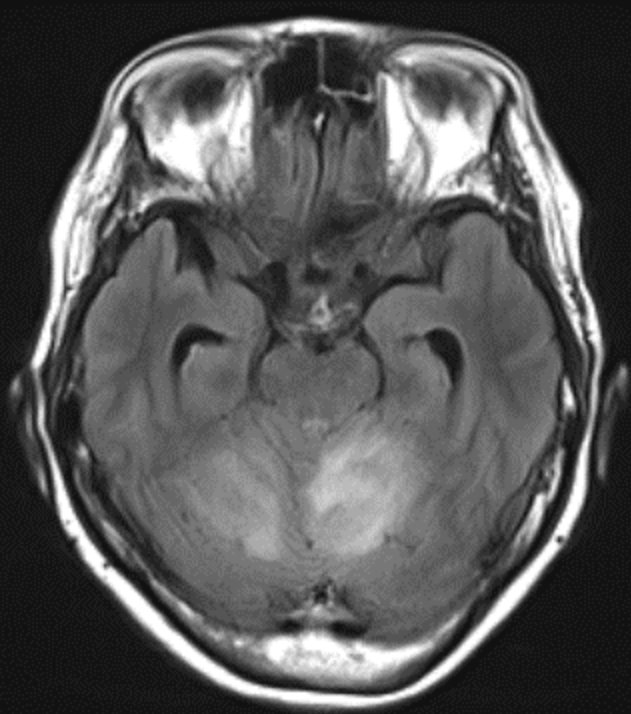

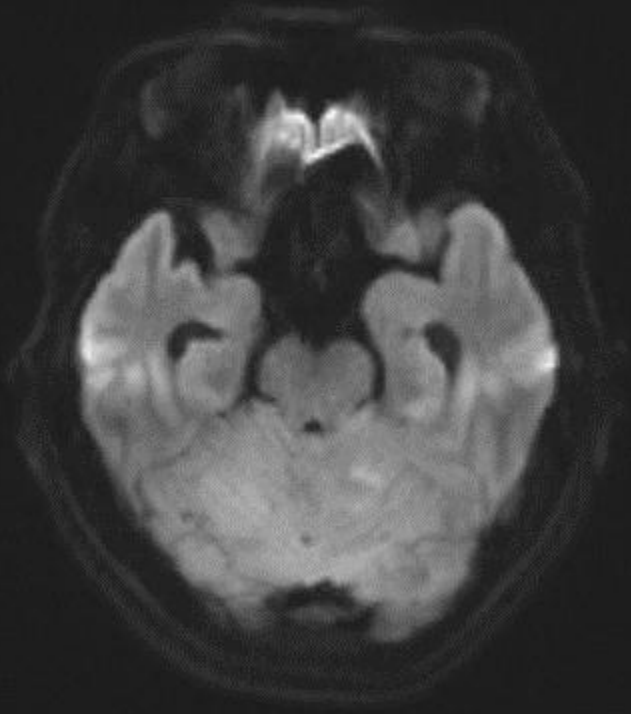

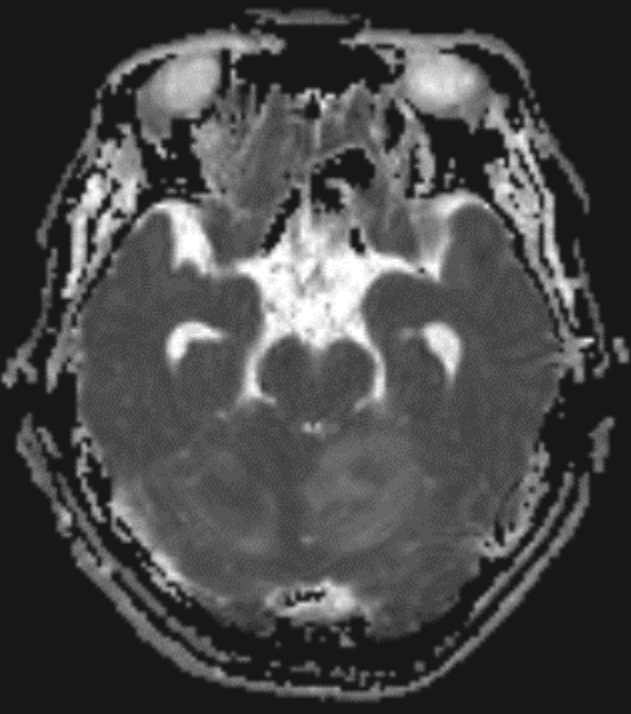

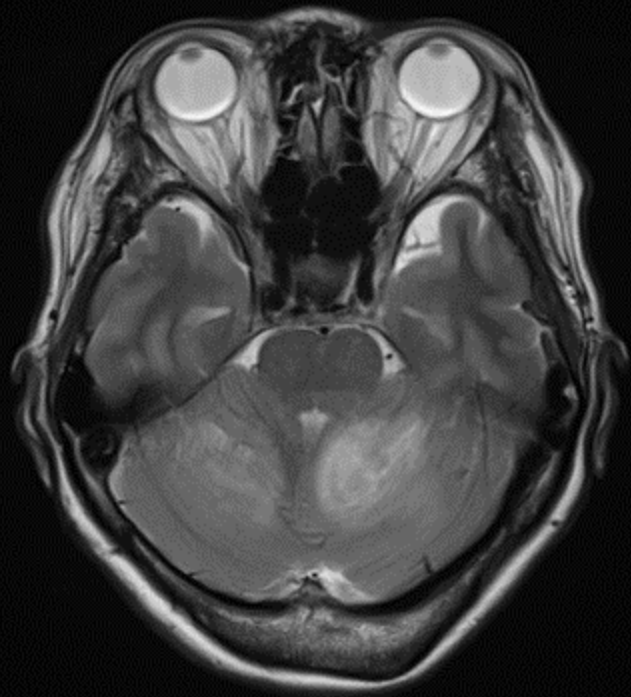

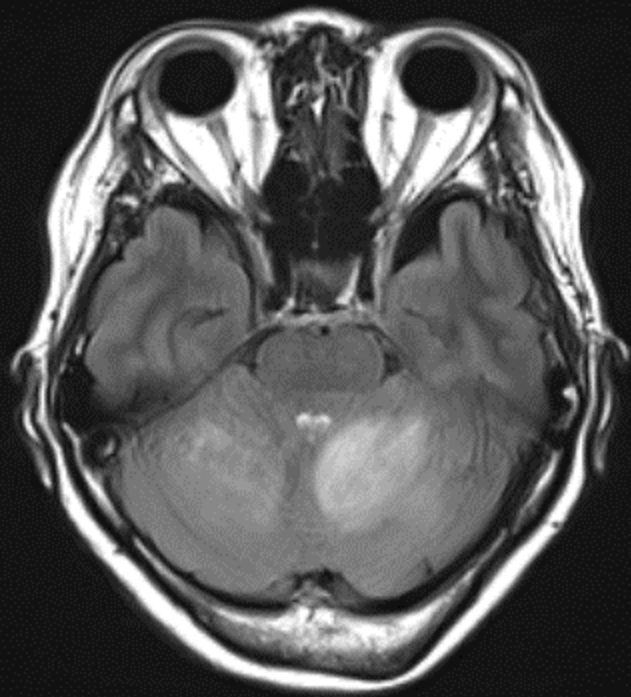

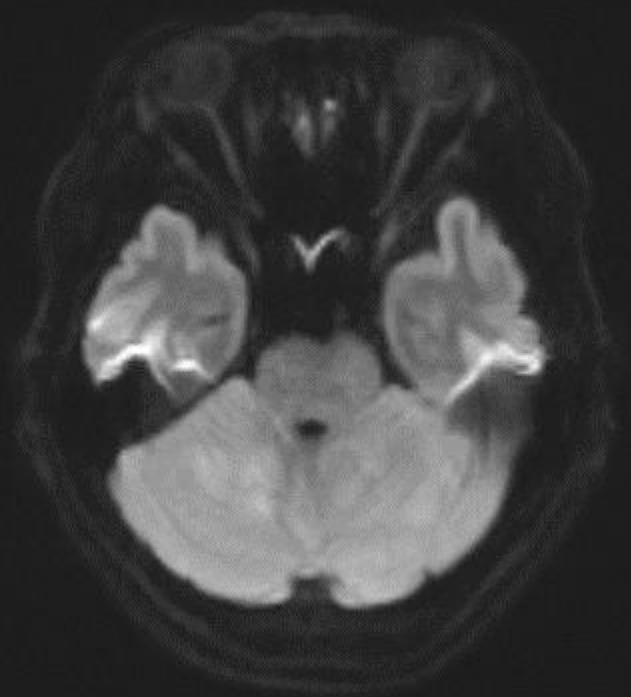

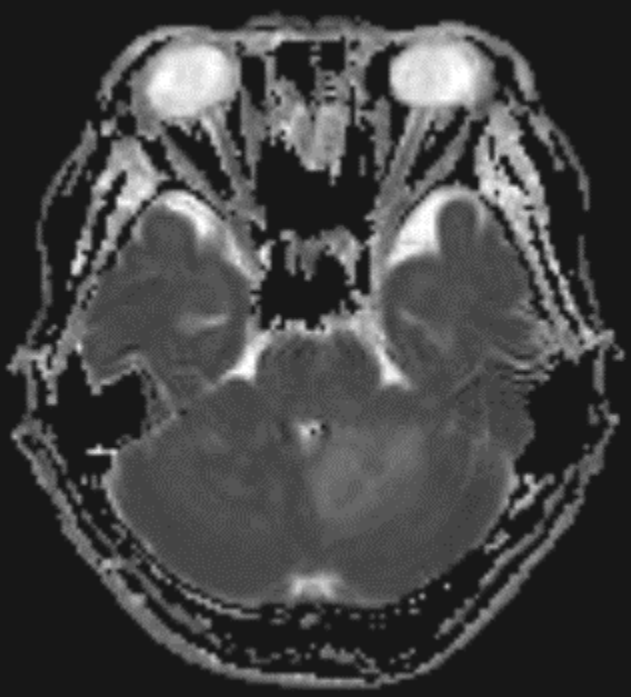

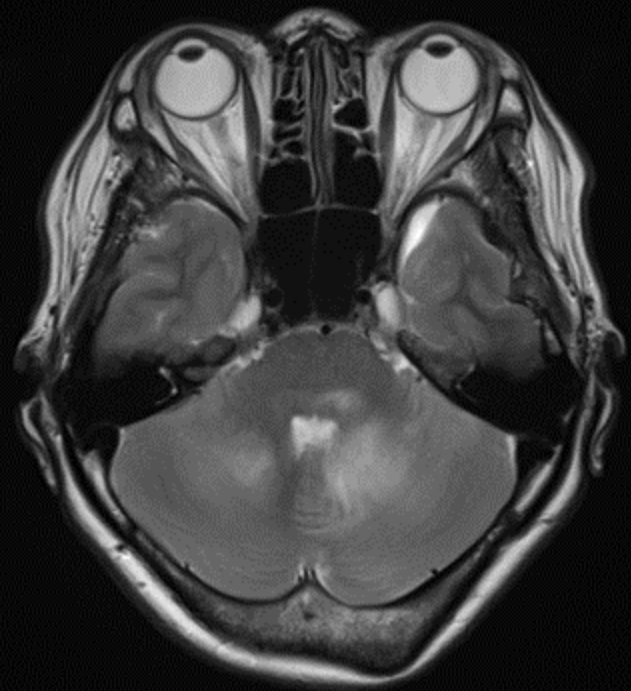

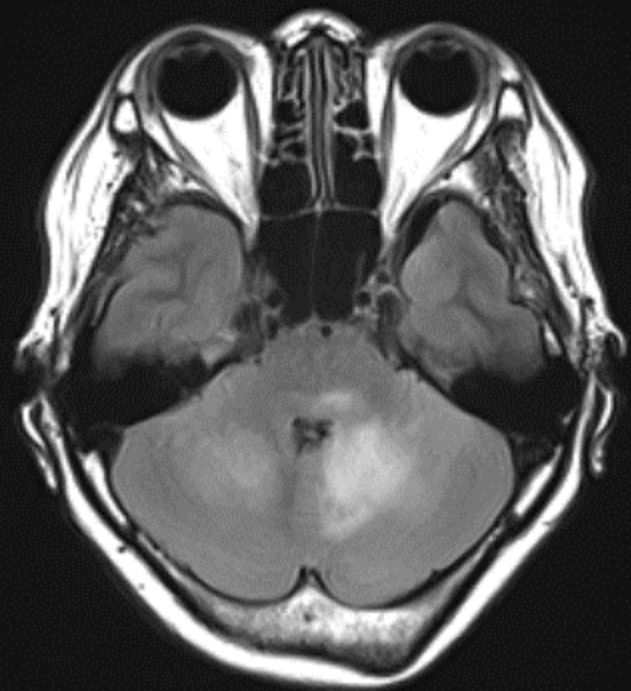

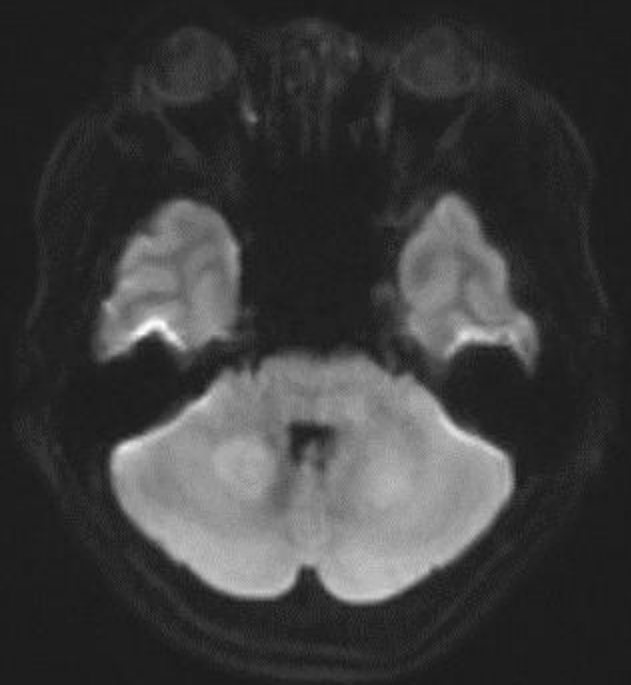

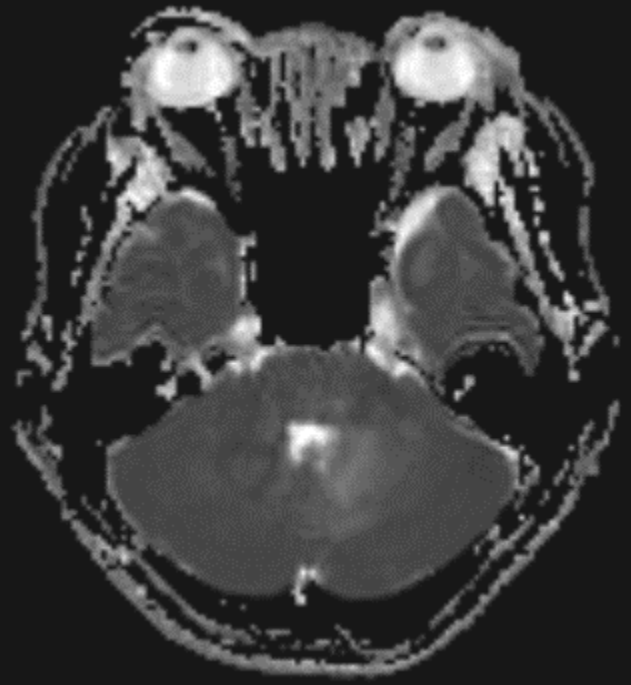

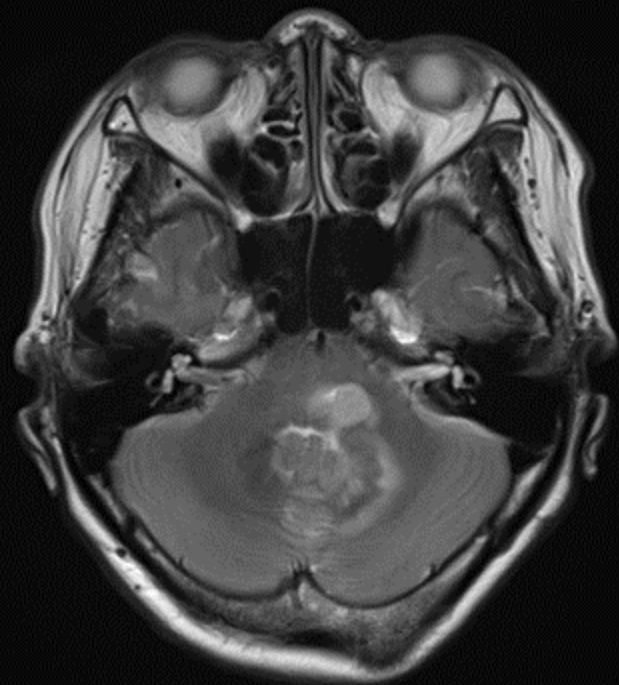

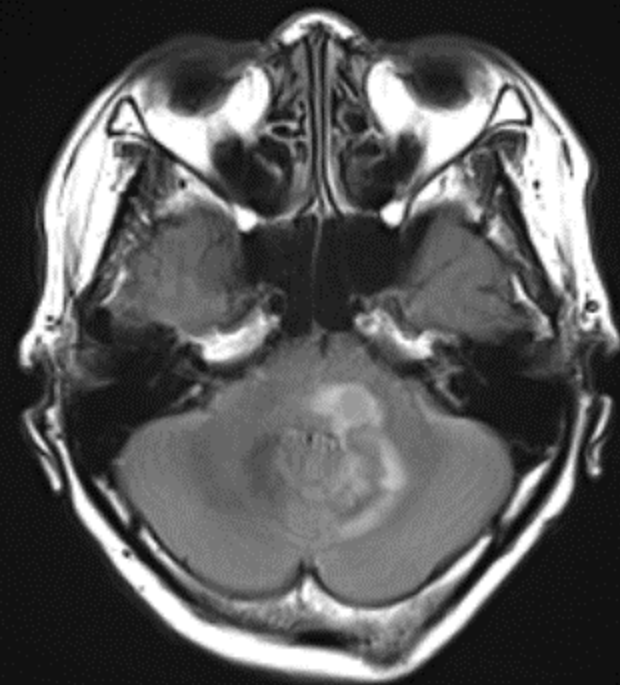

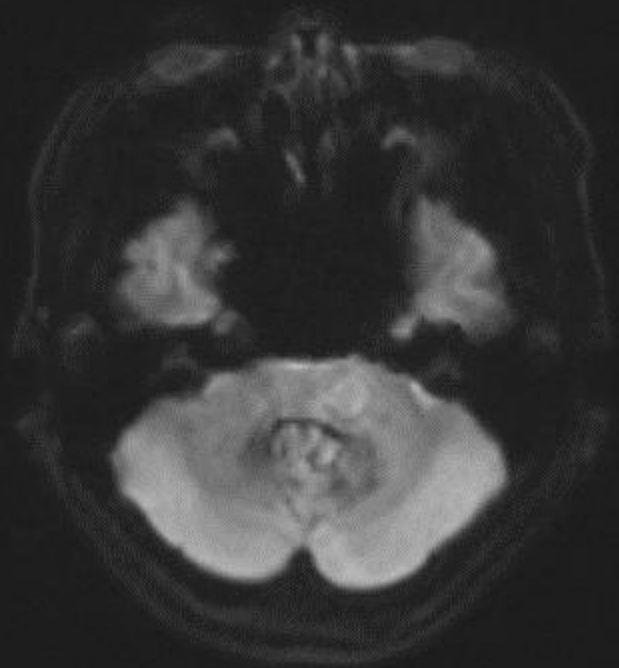

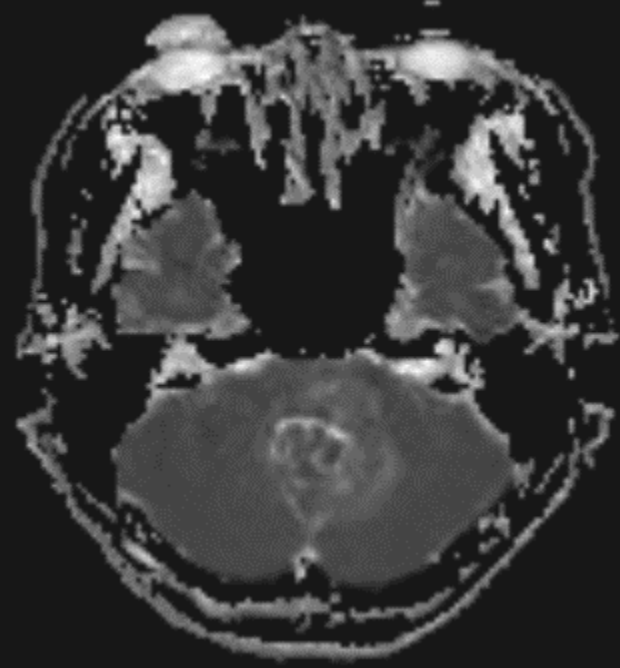

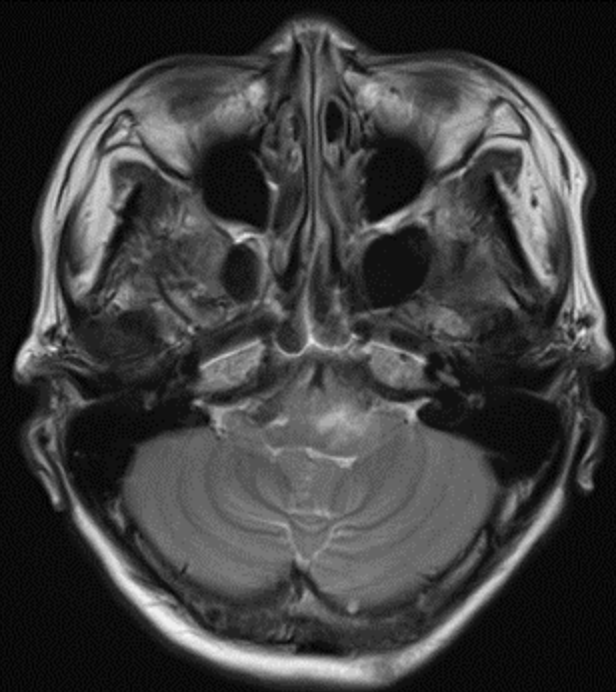

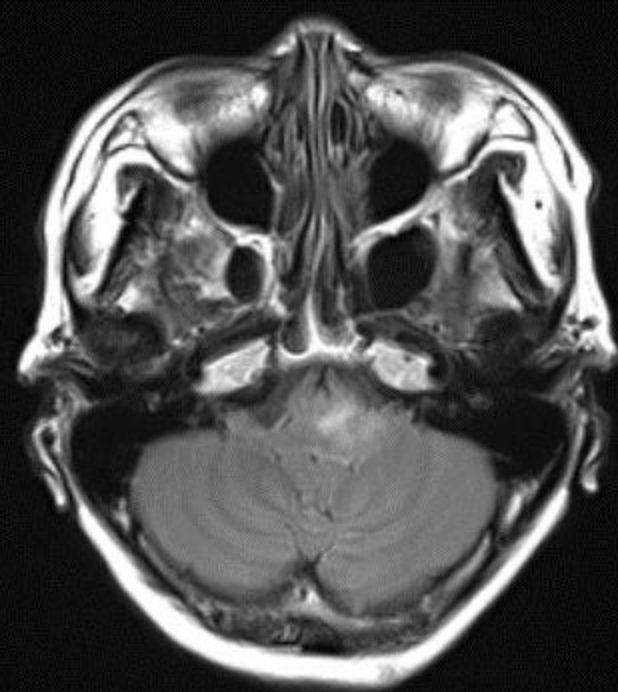

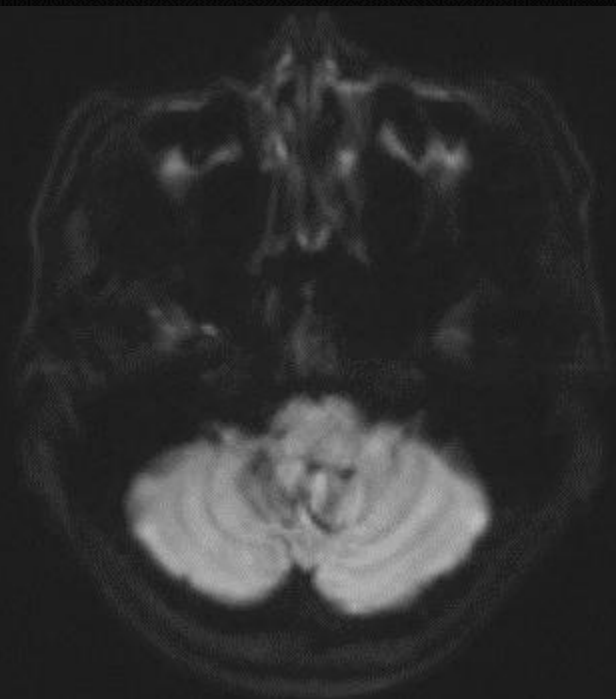

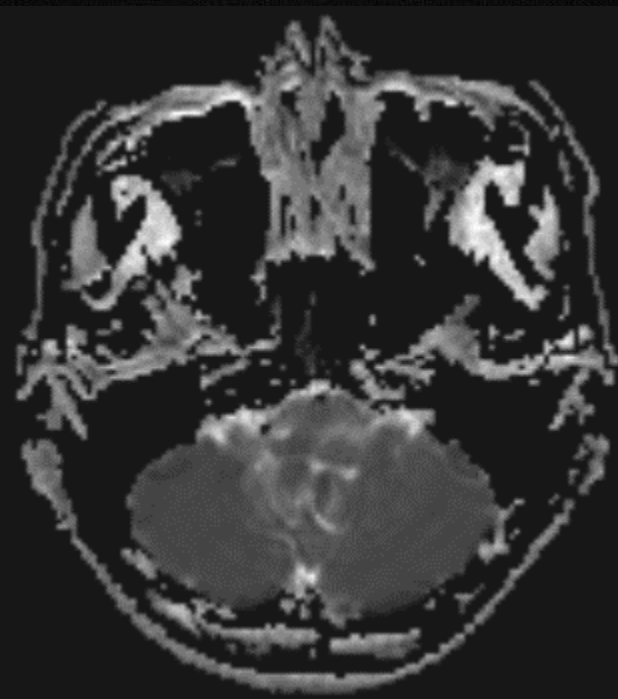

T1WI

造影T1WI

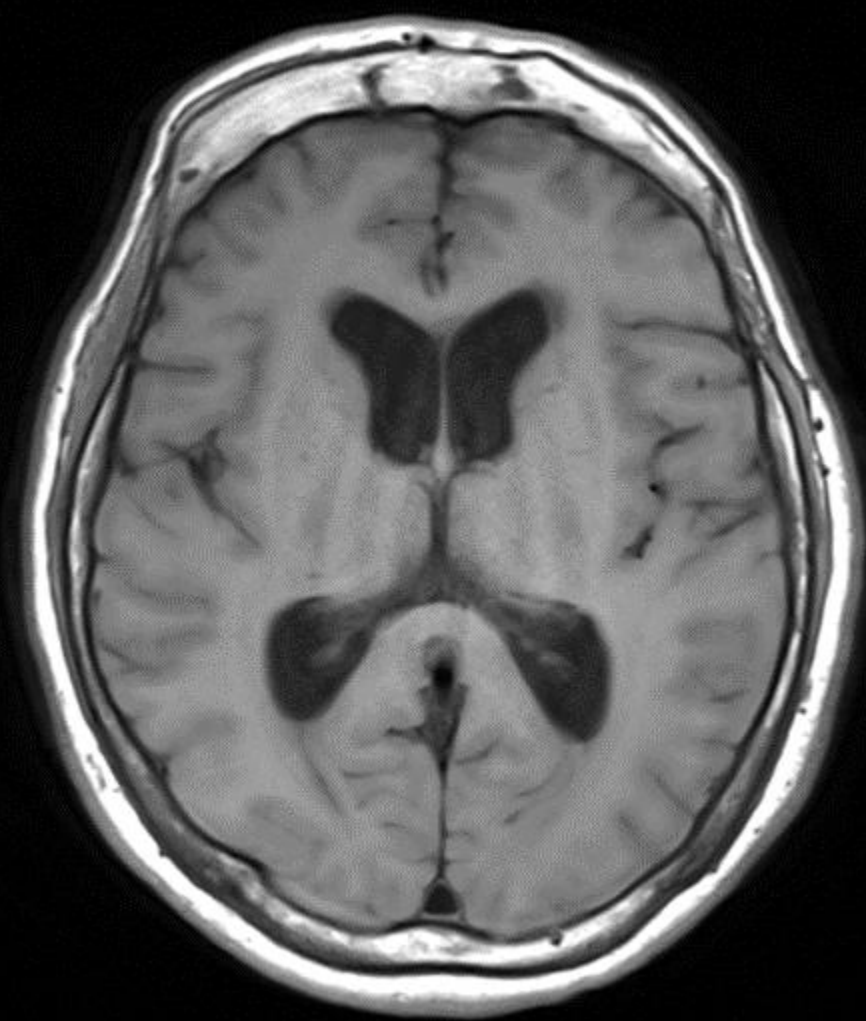

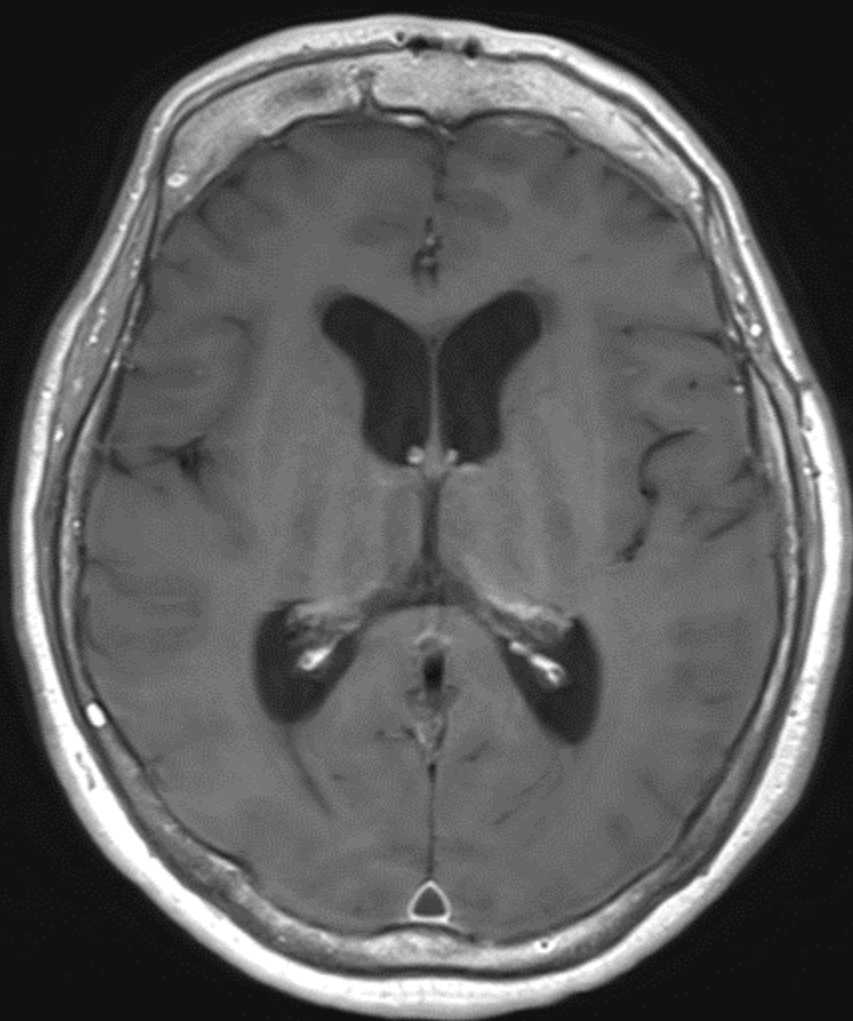

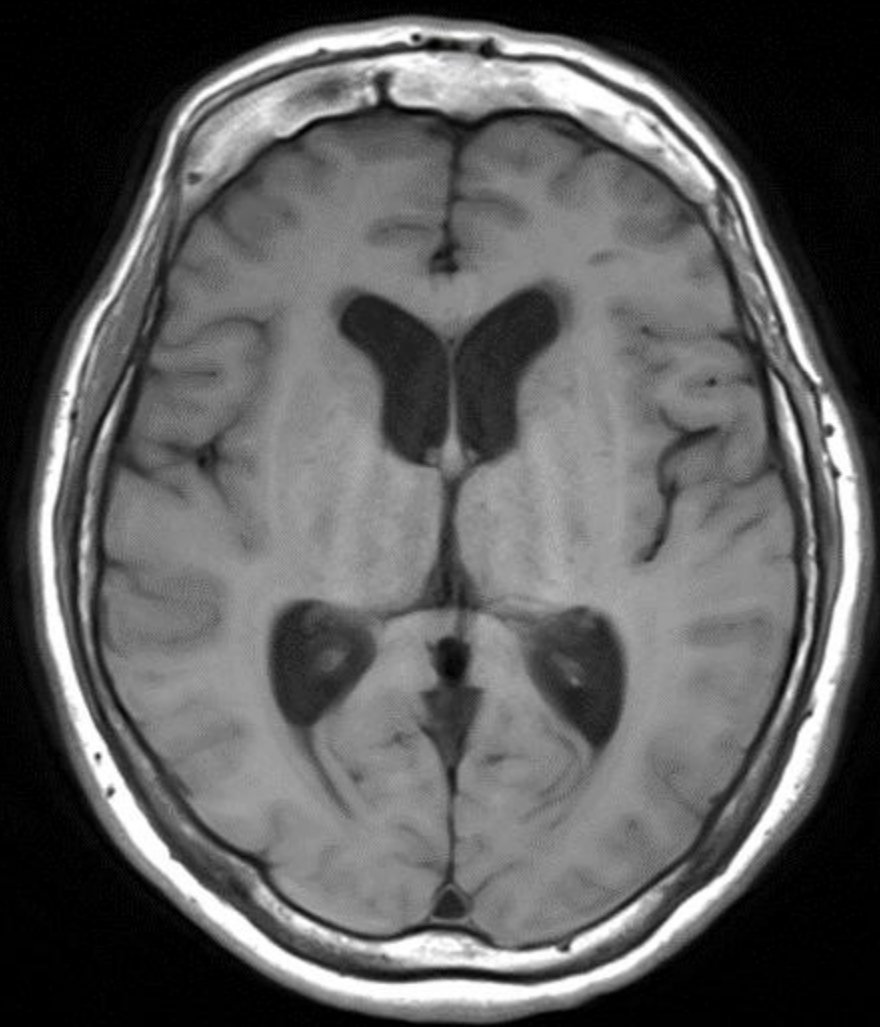

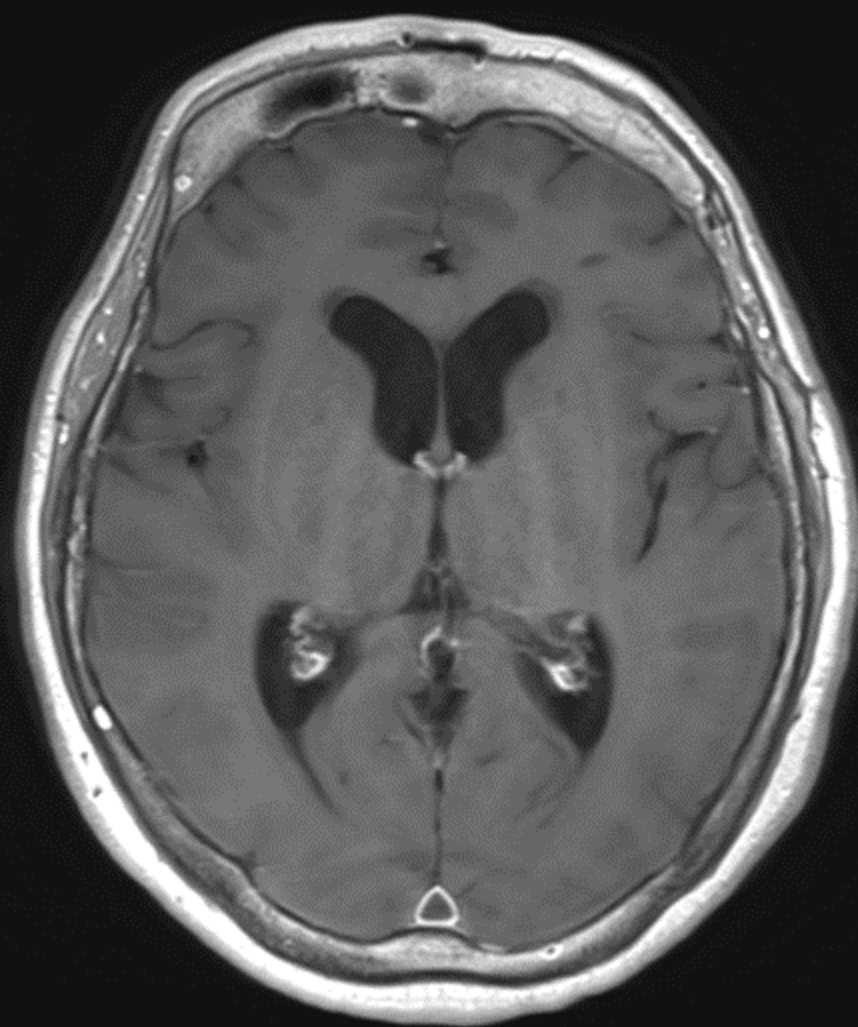

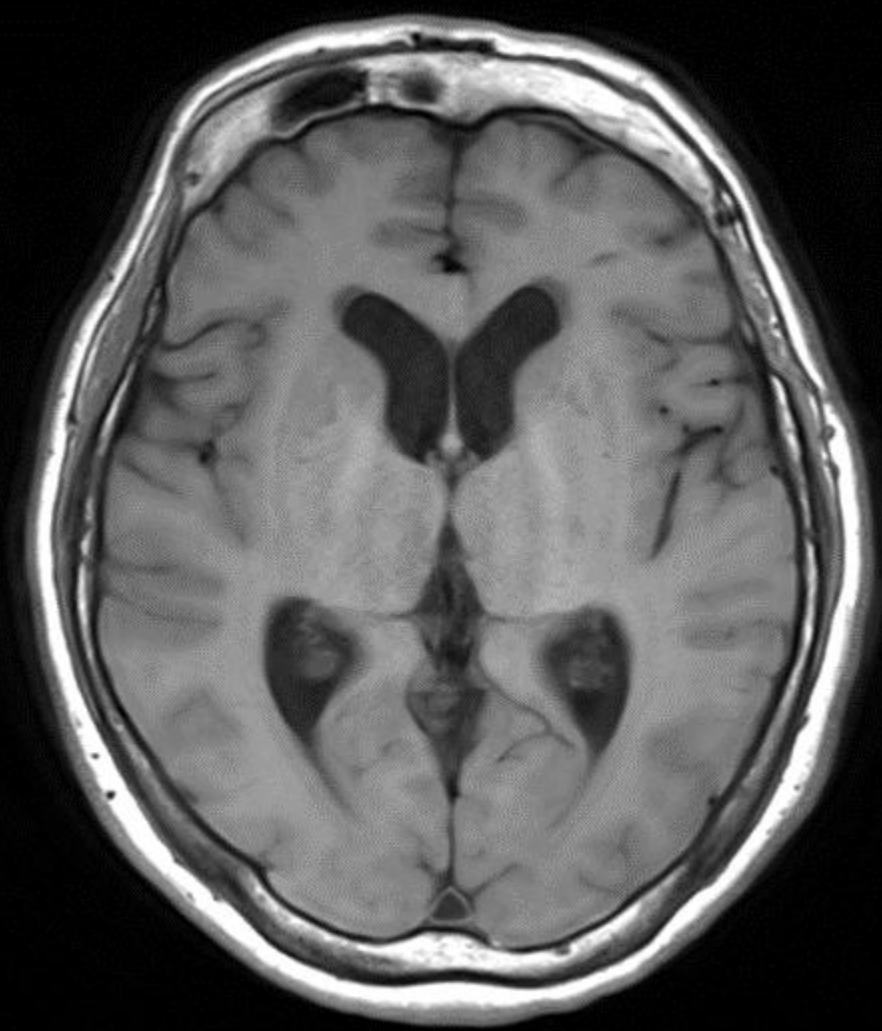

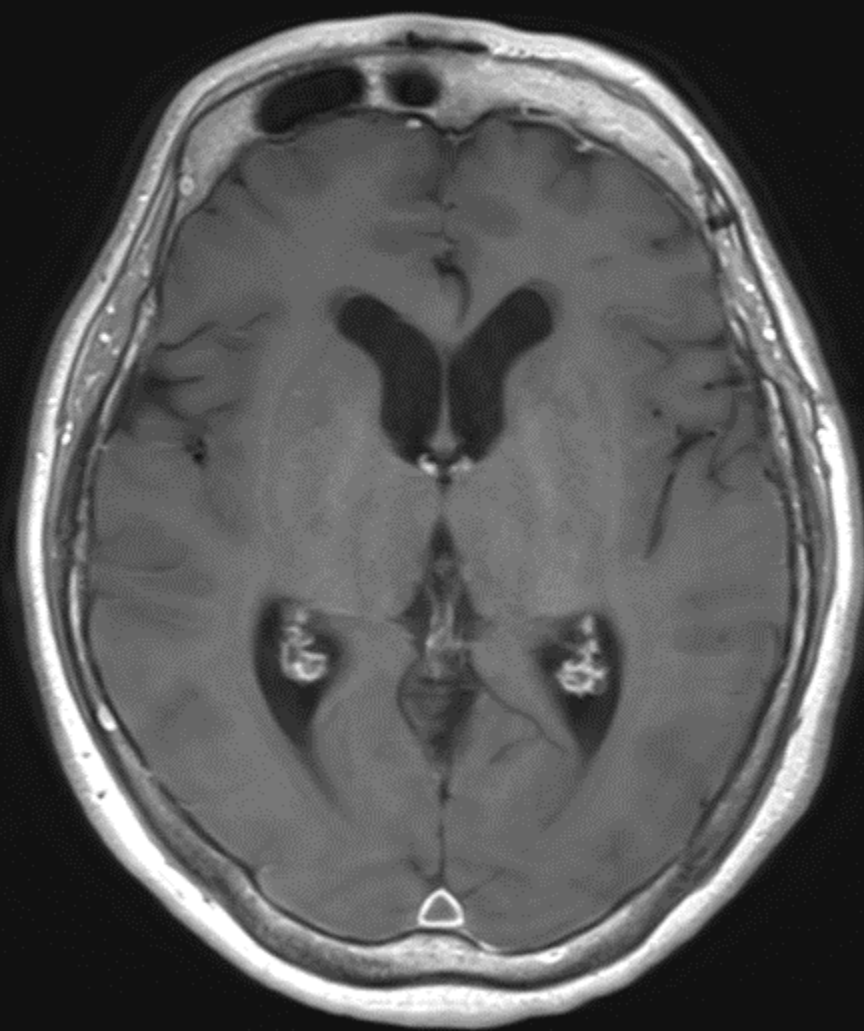

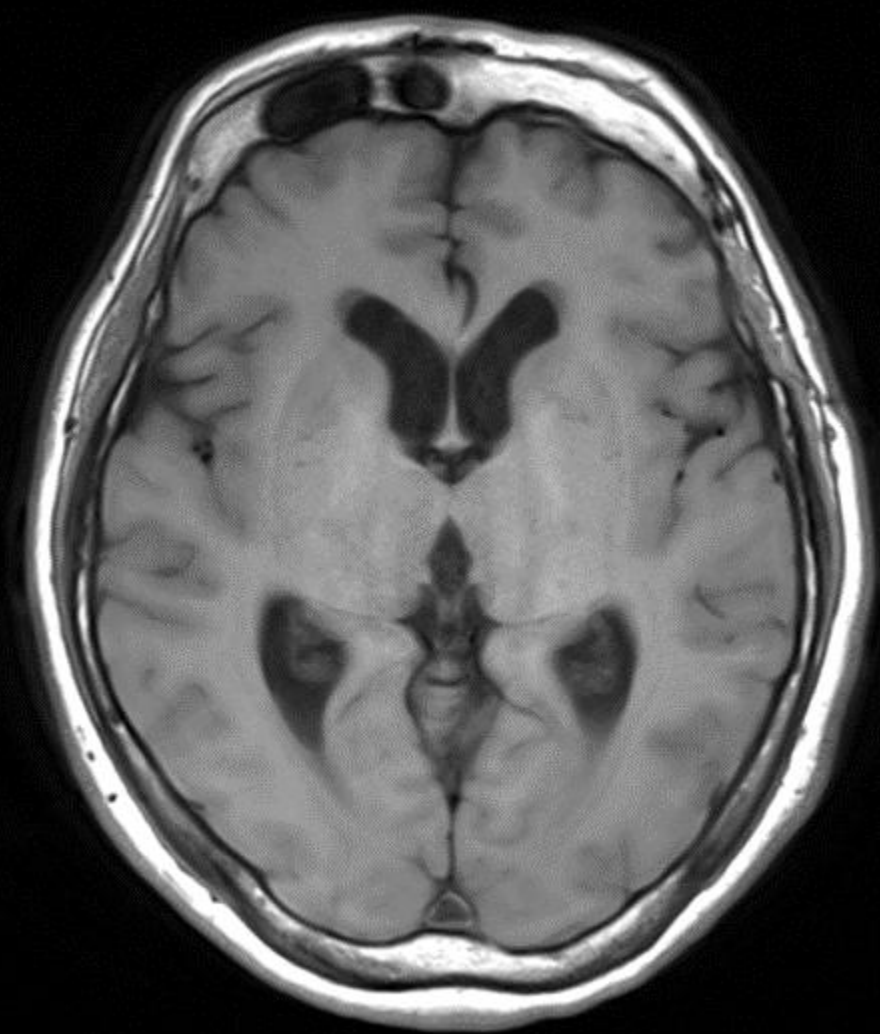

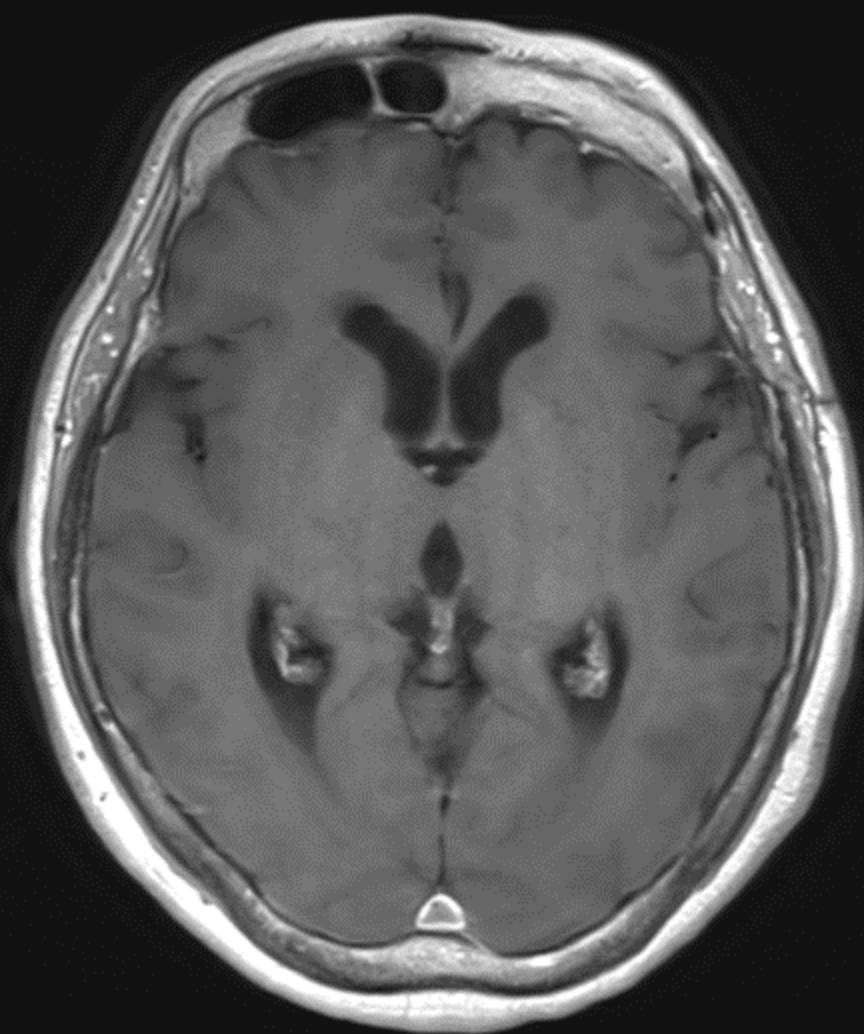

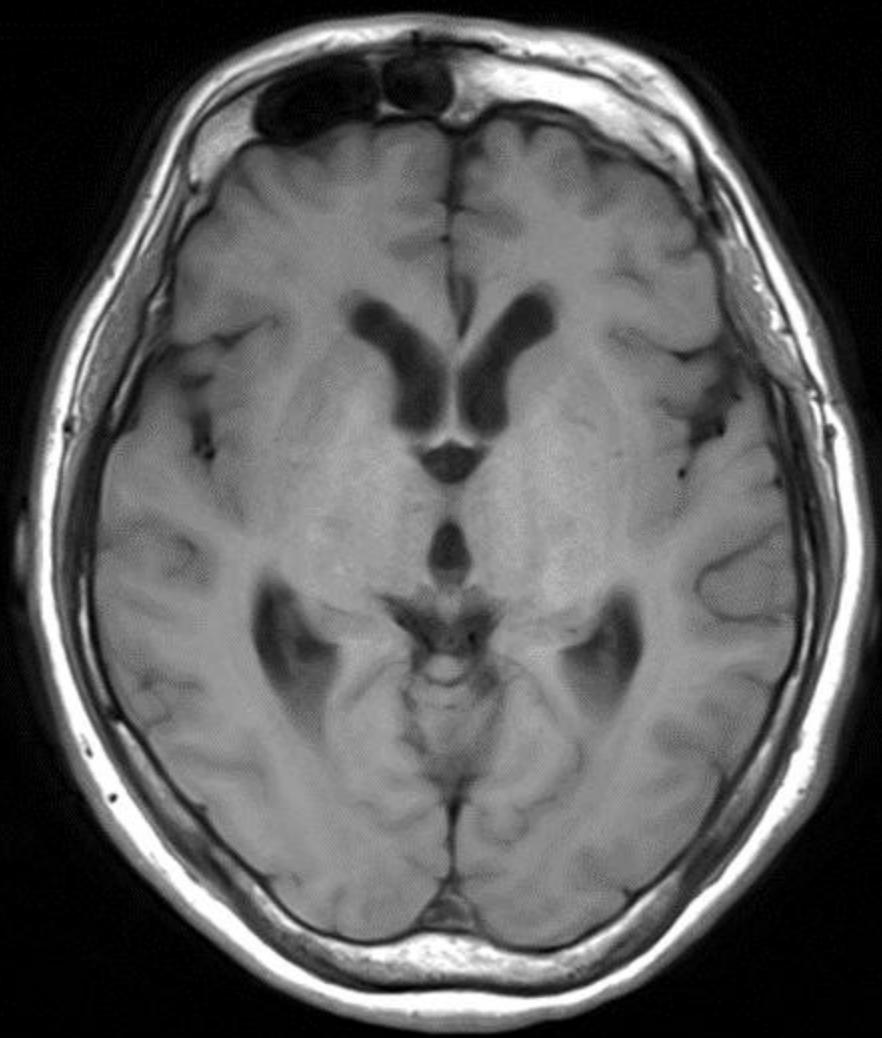

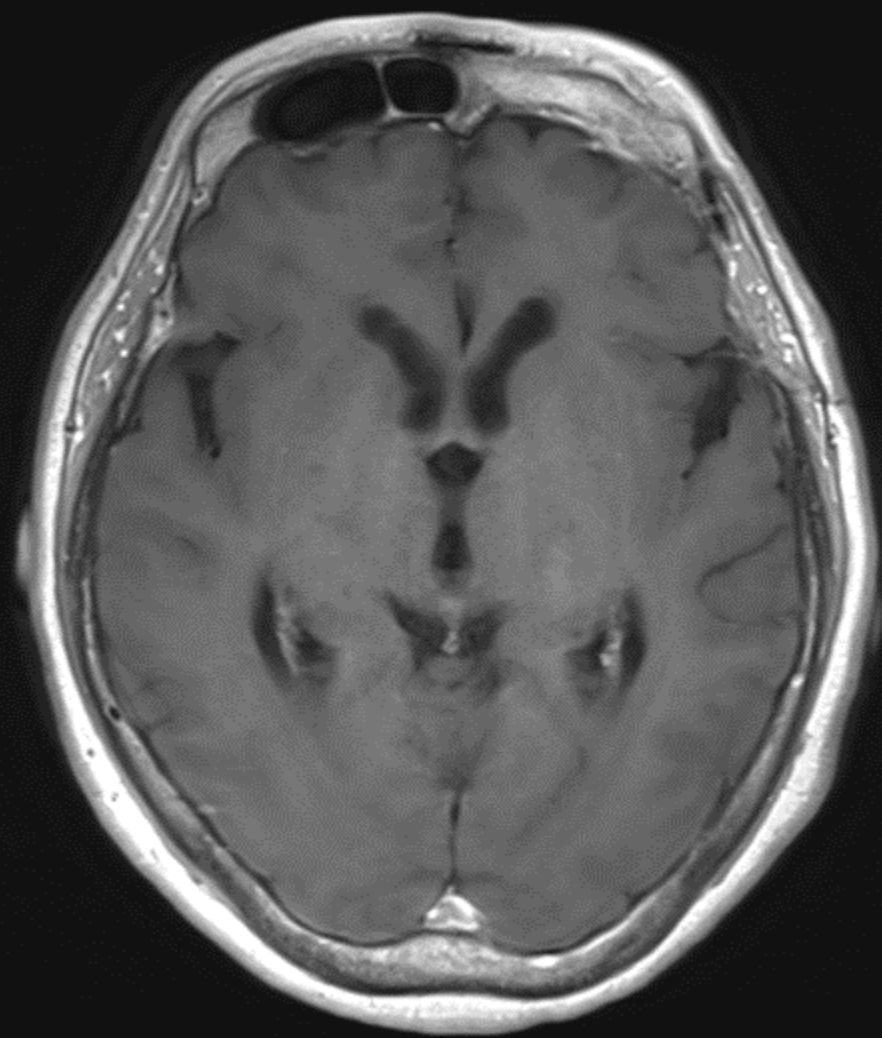

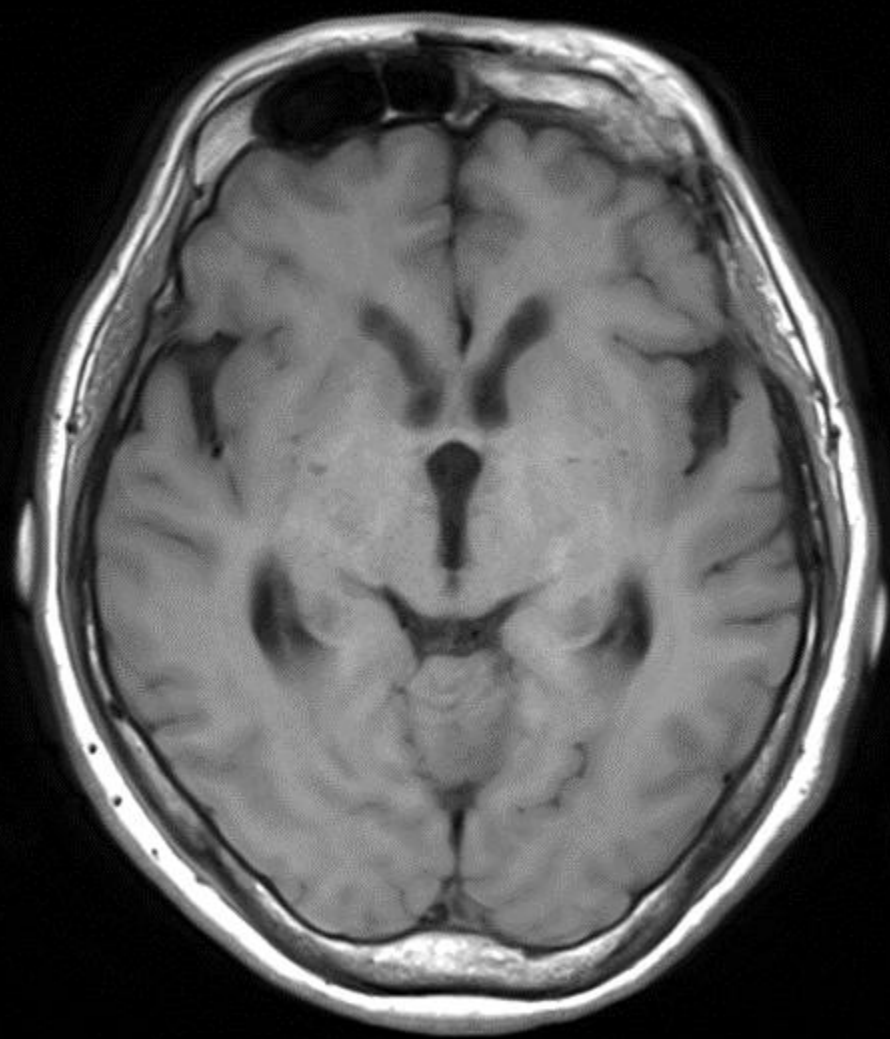

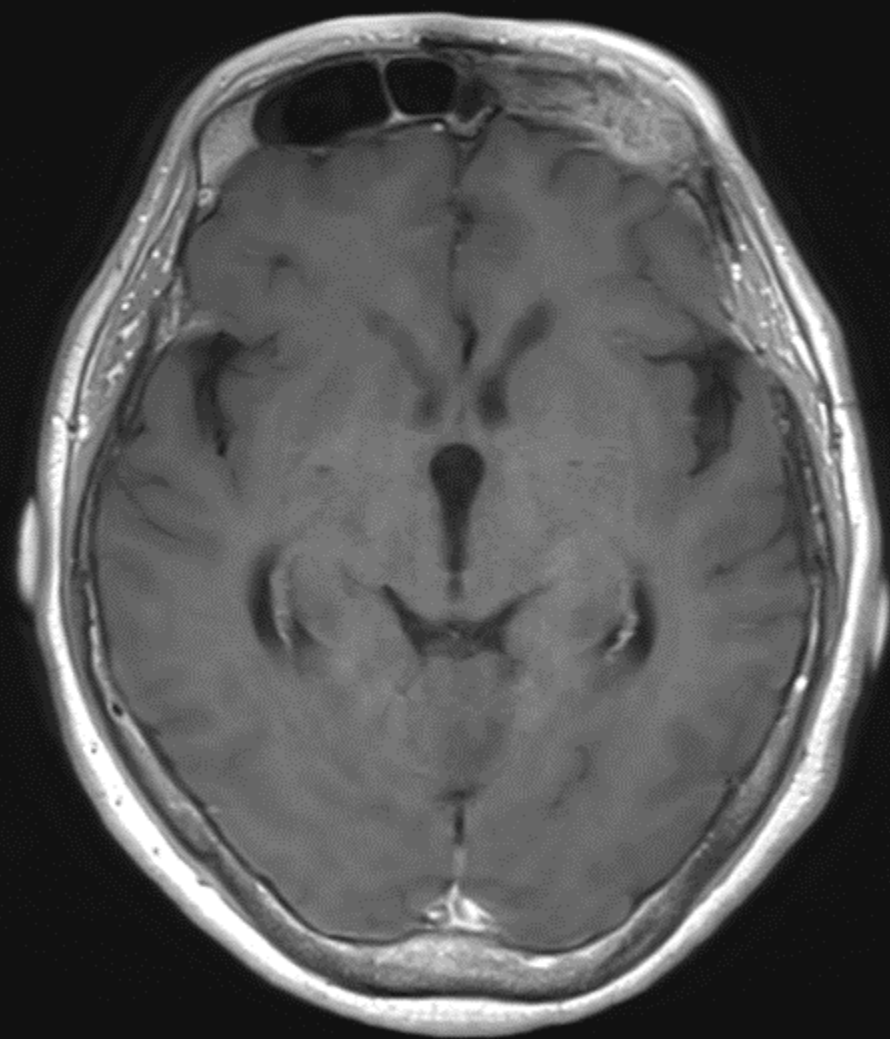

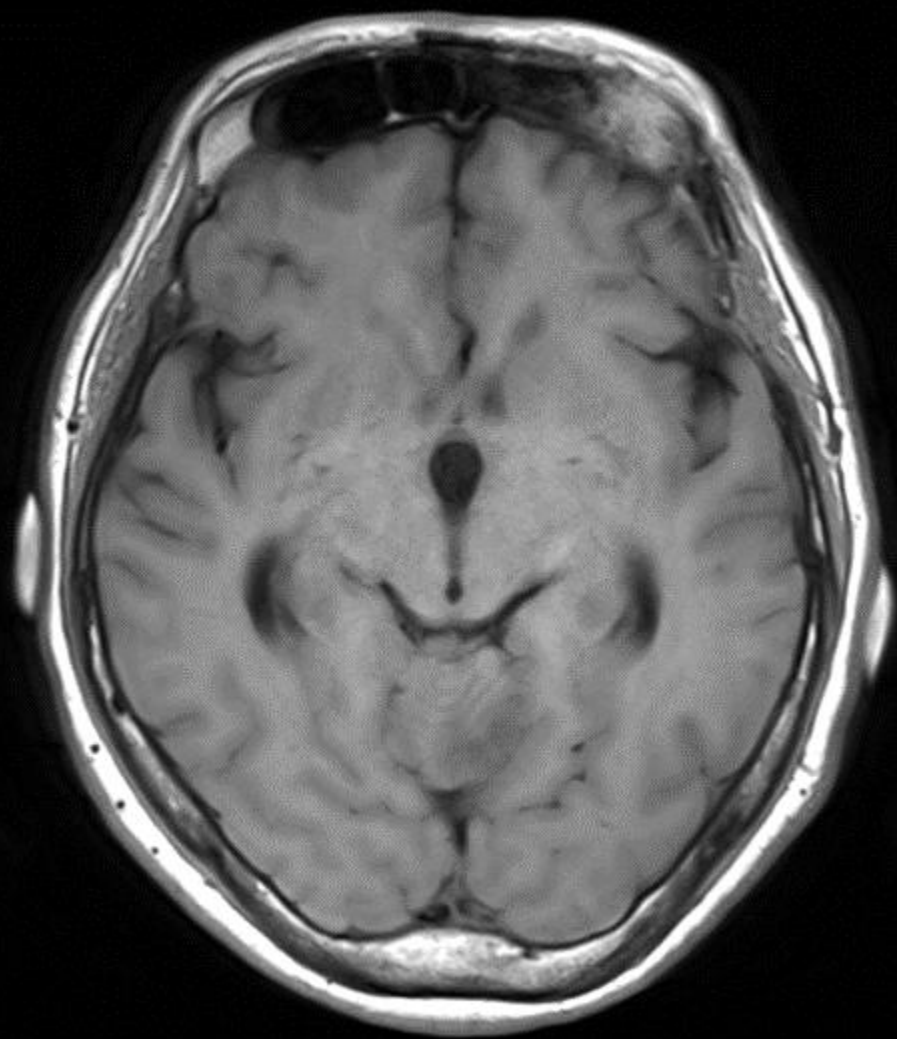

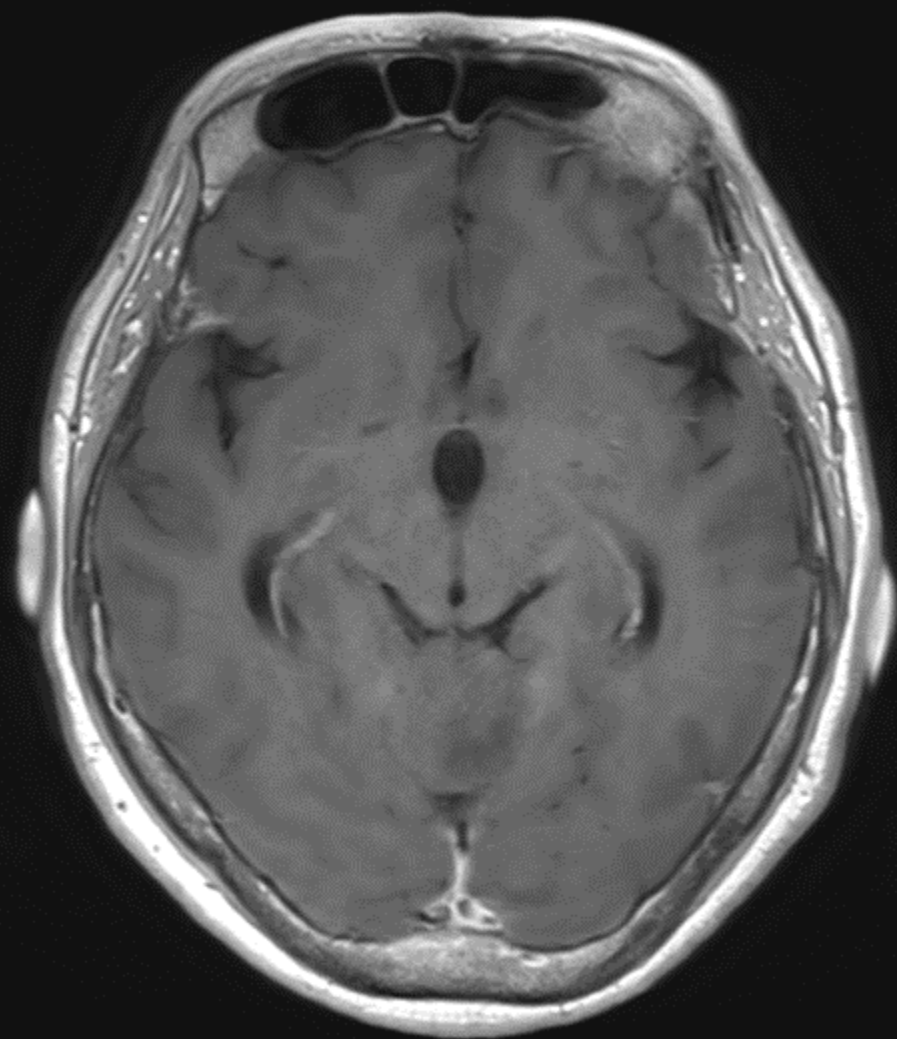

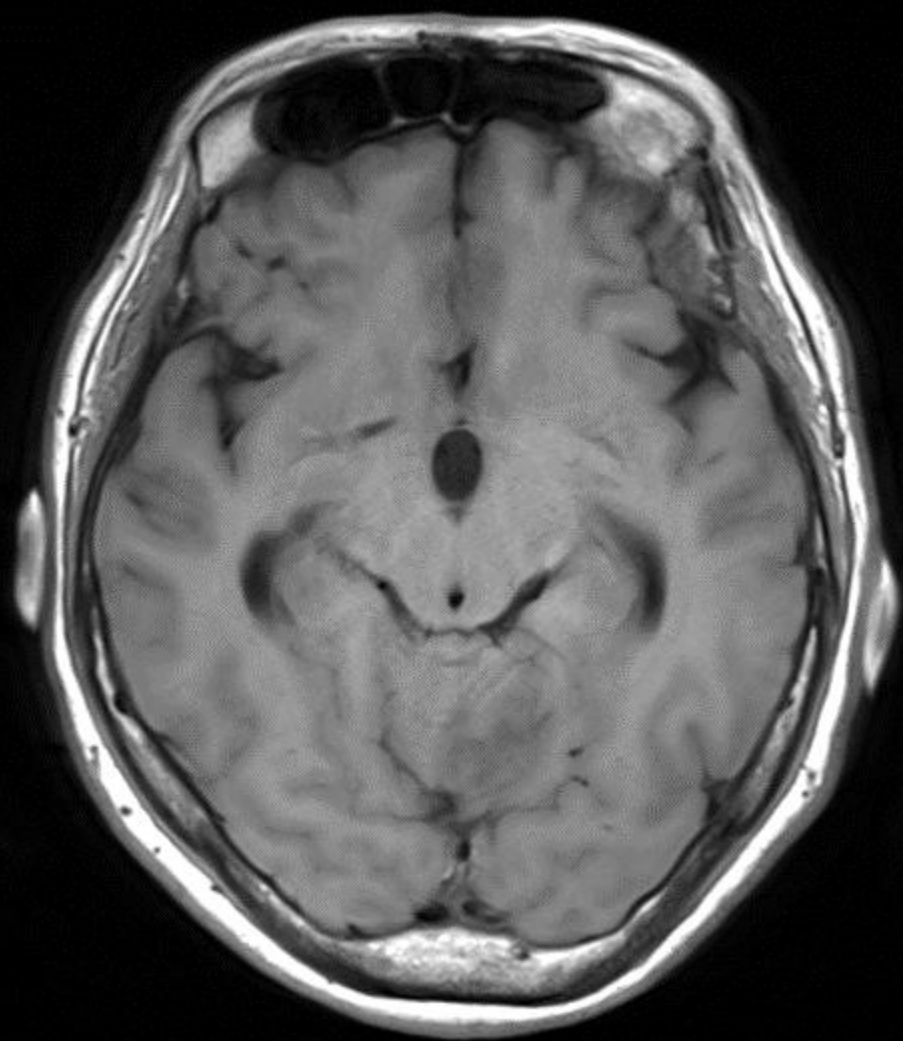

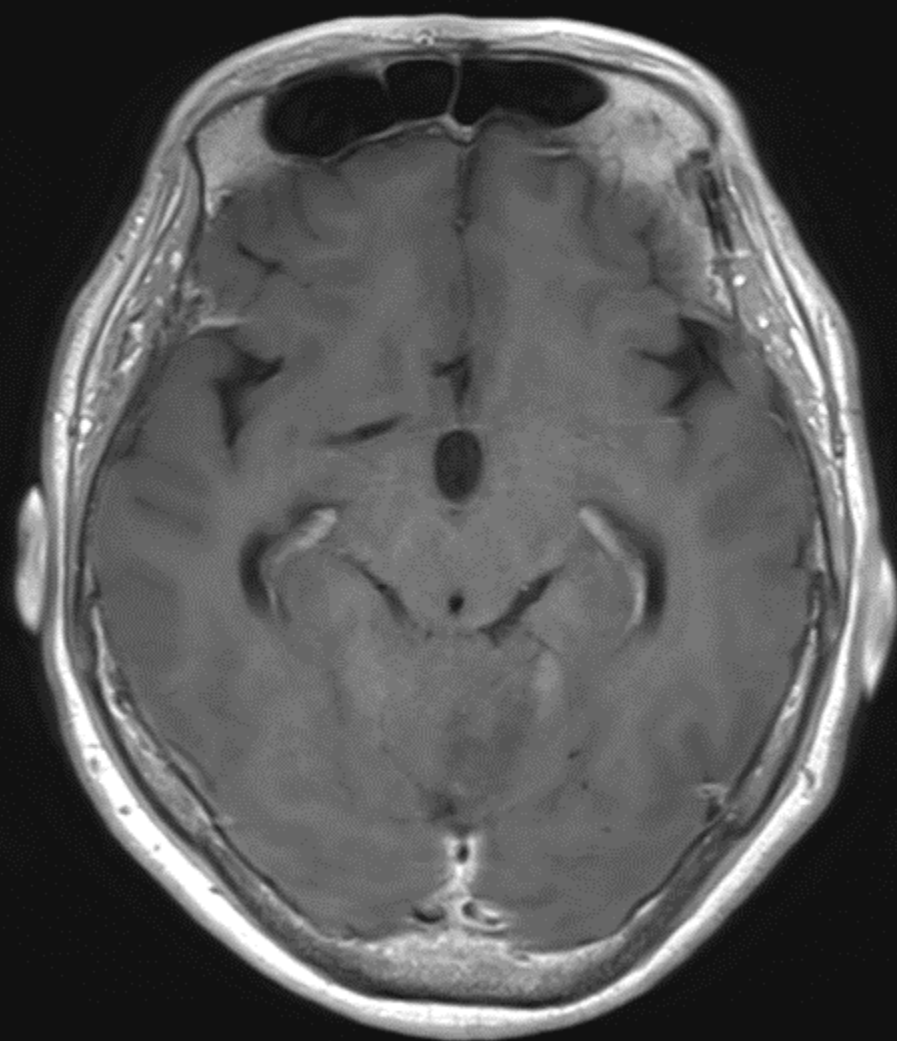

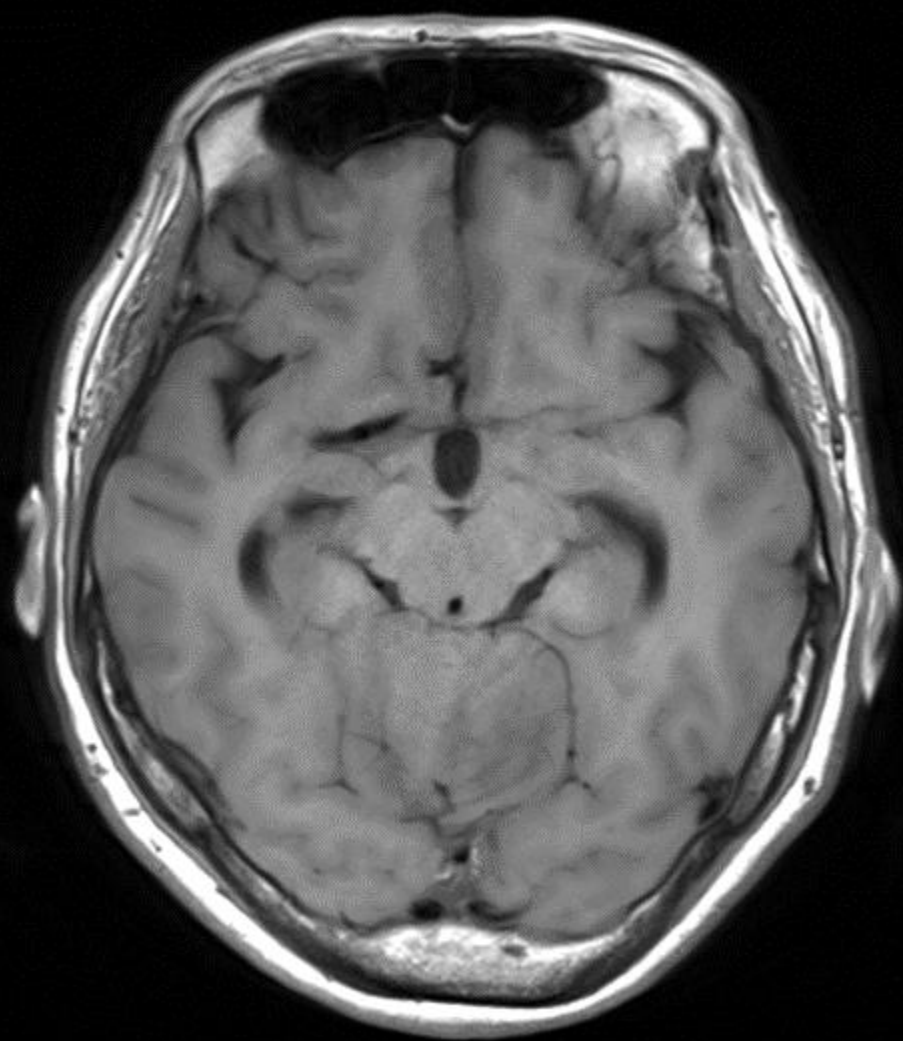

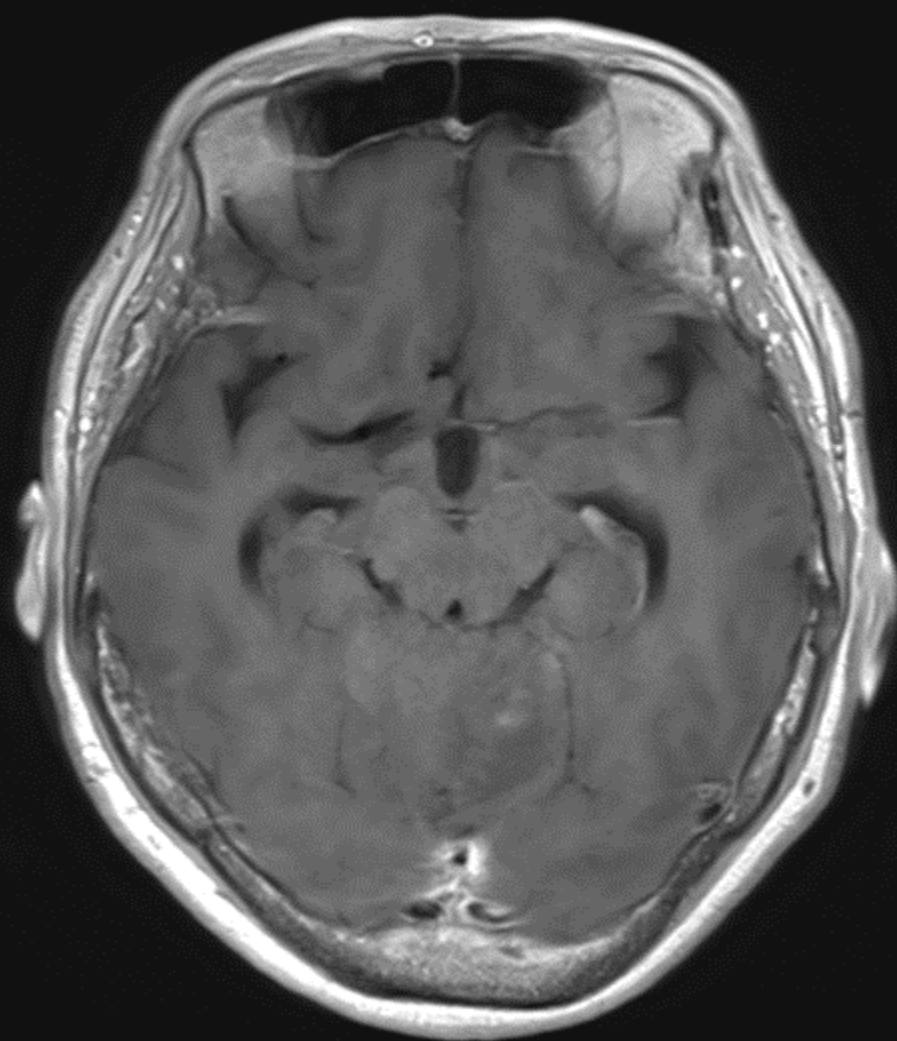

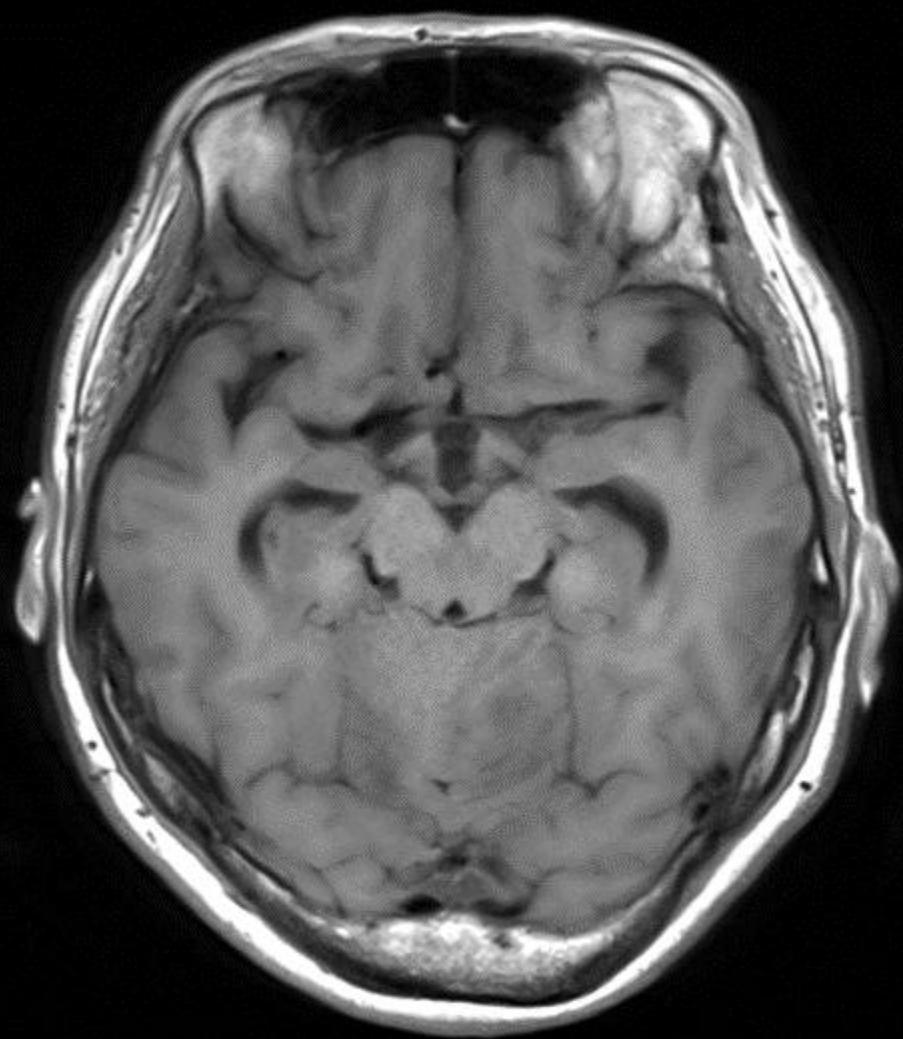

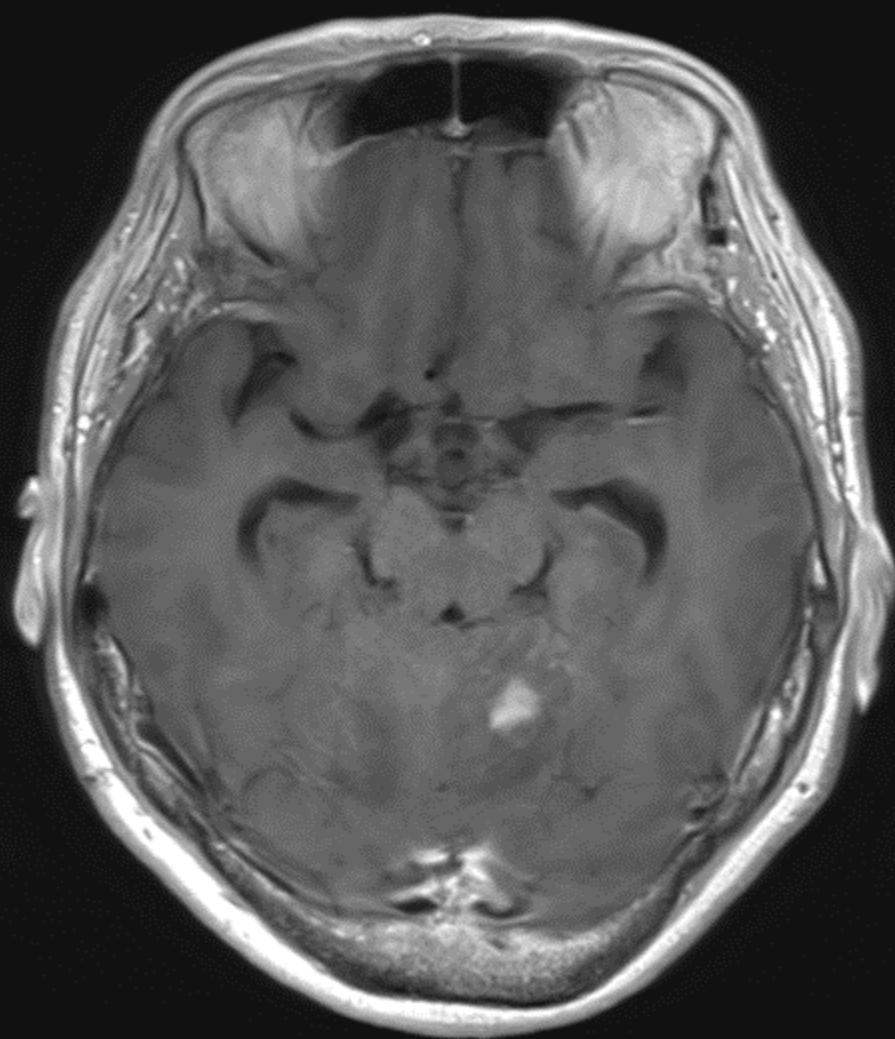

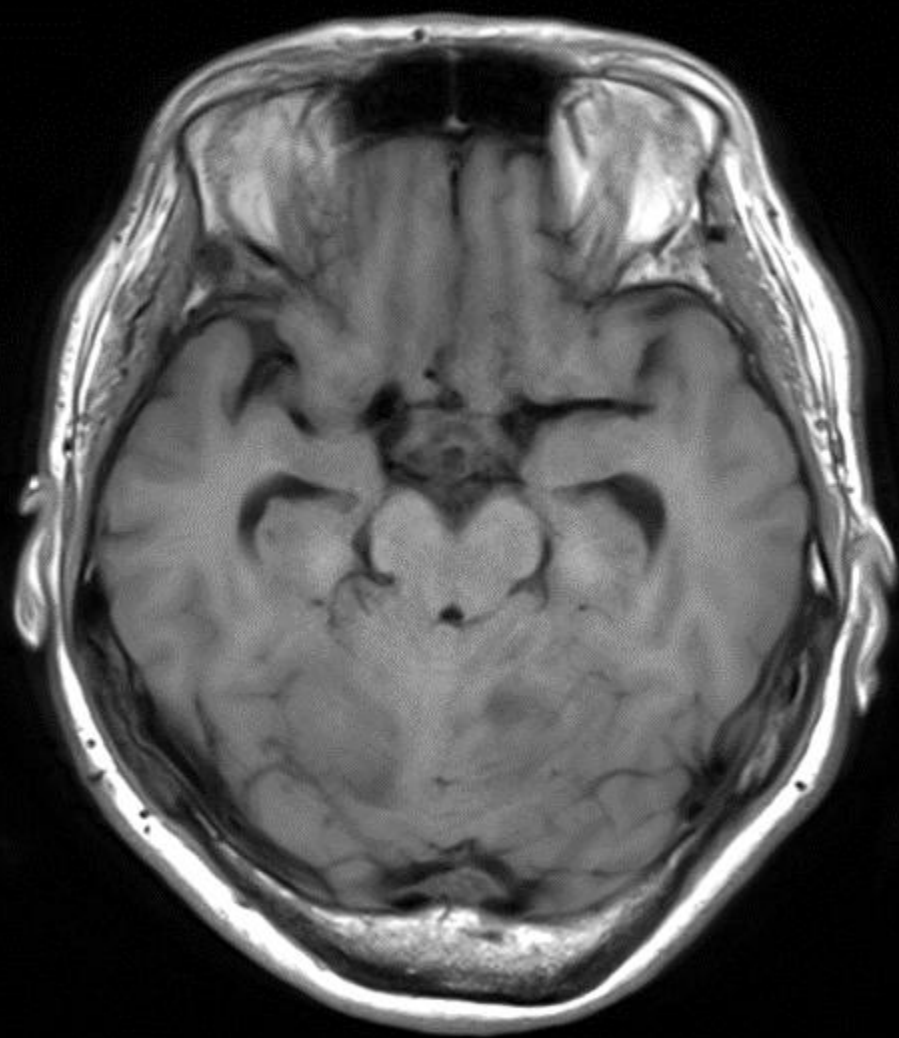

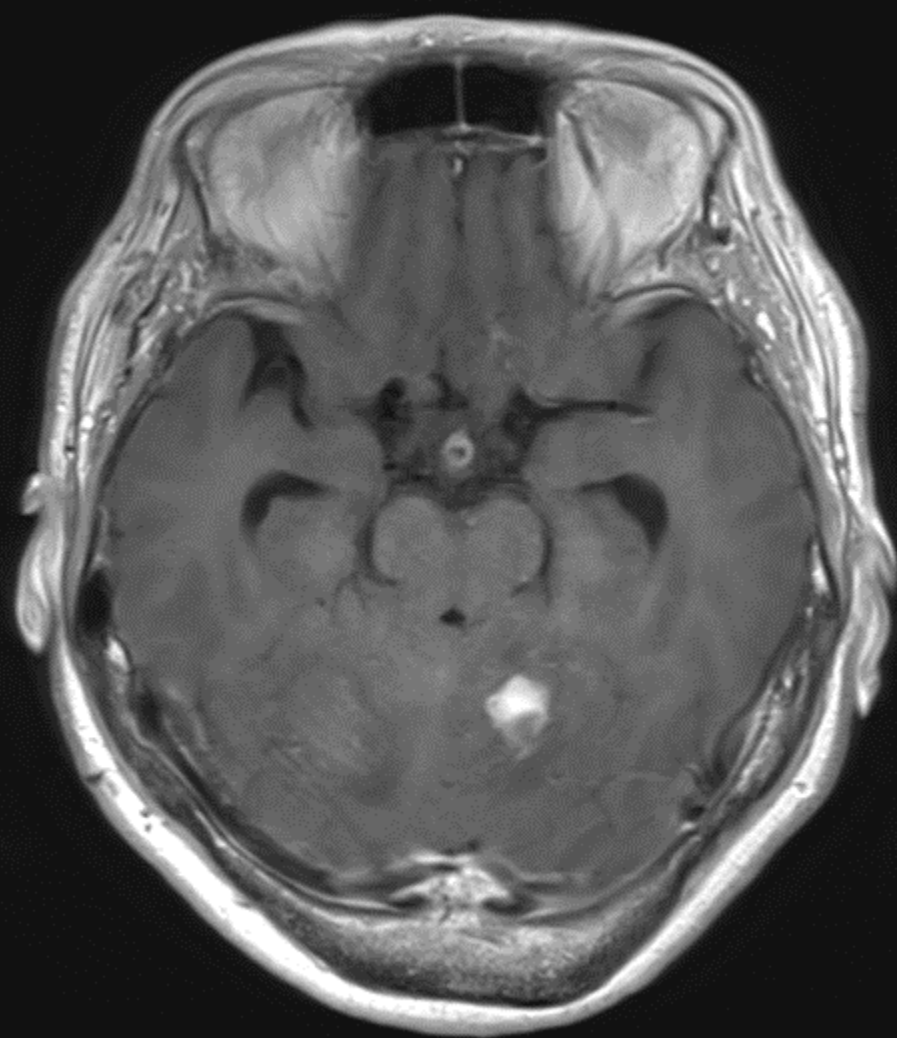

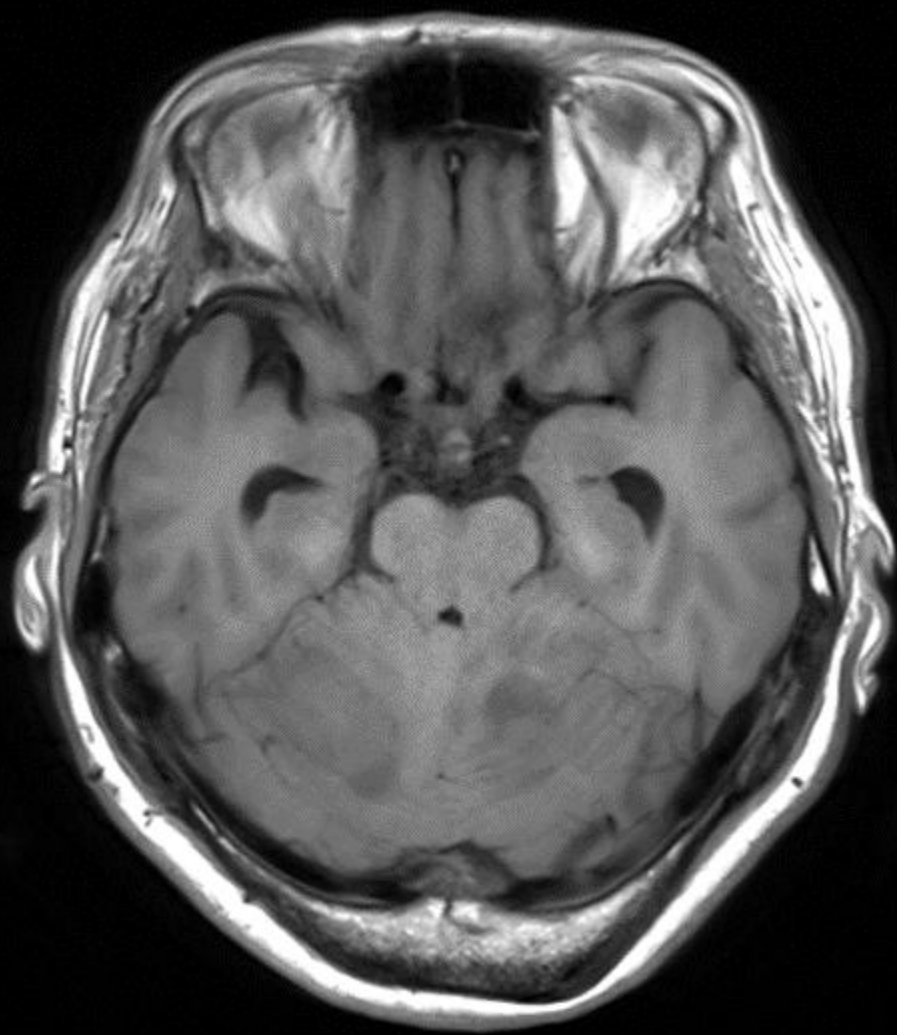

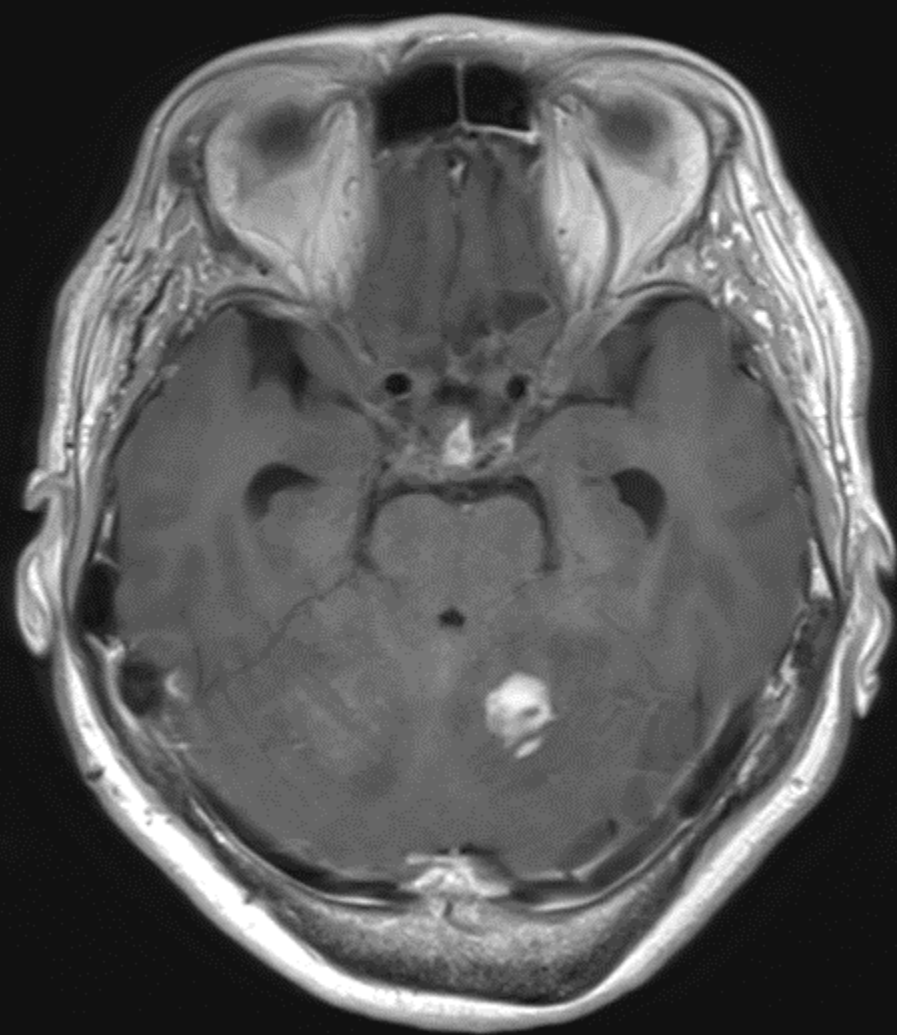

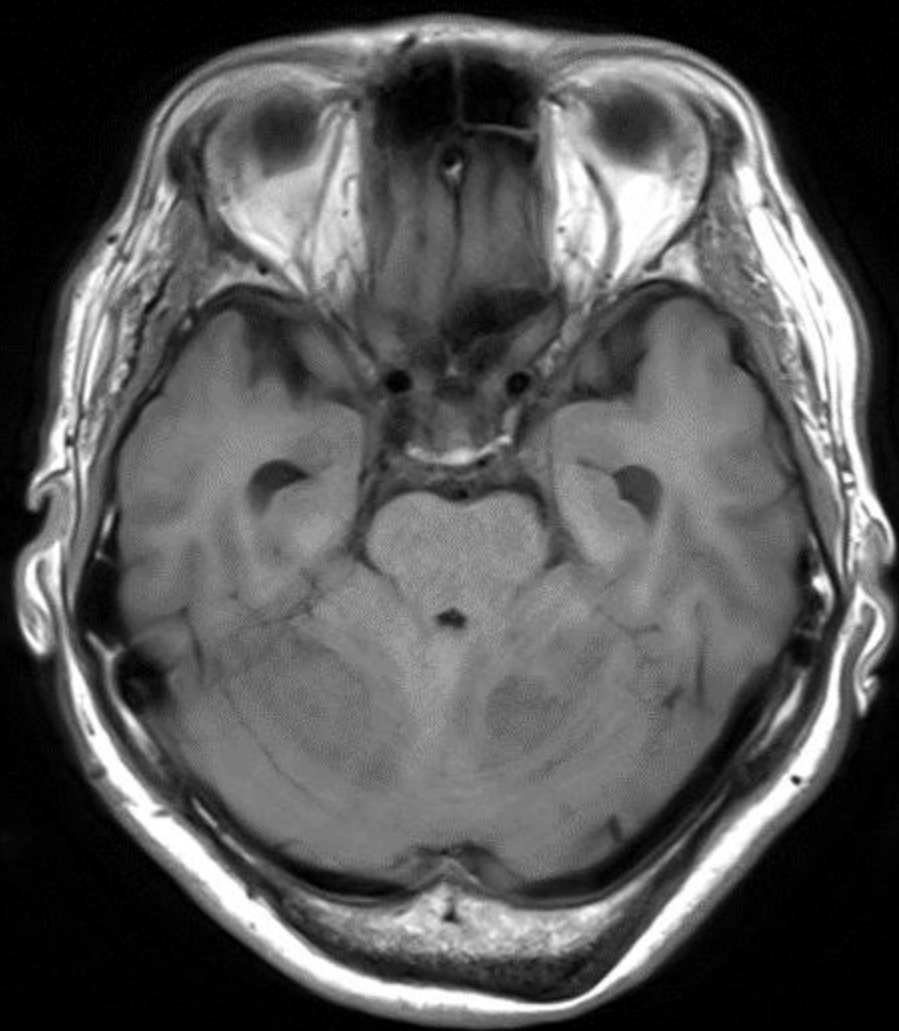

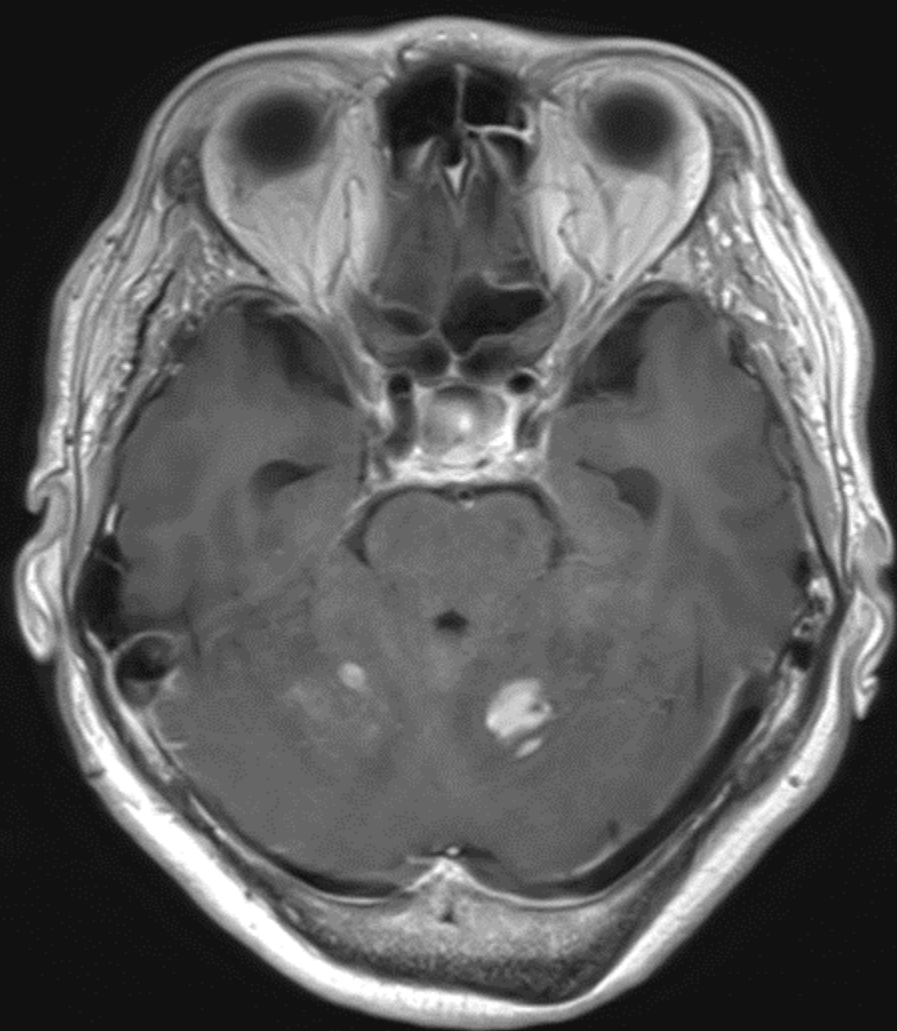

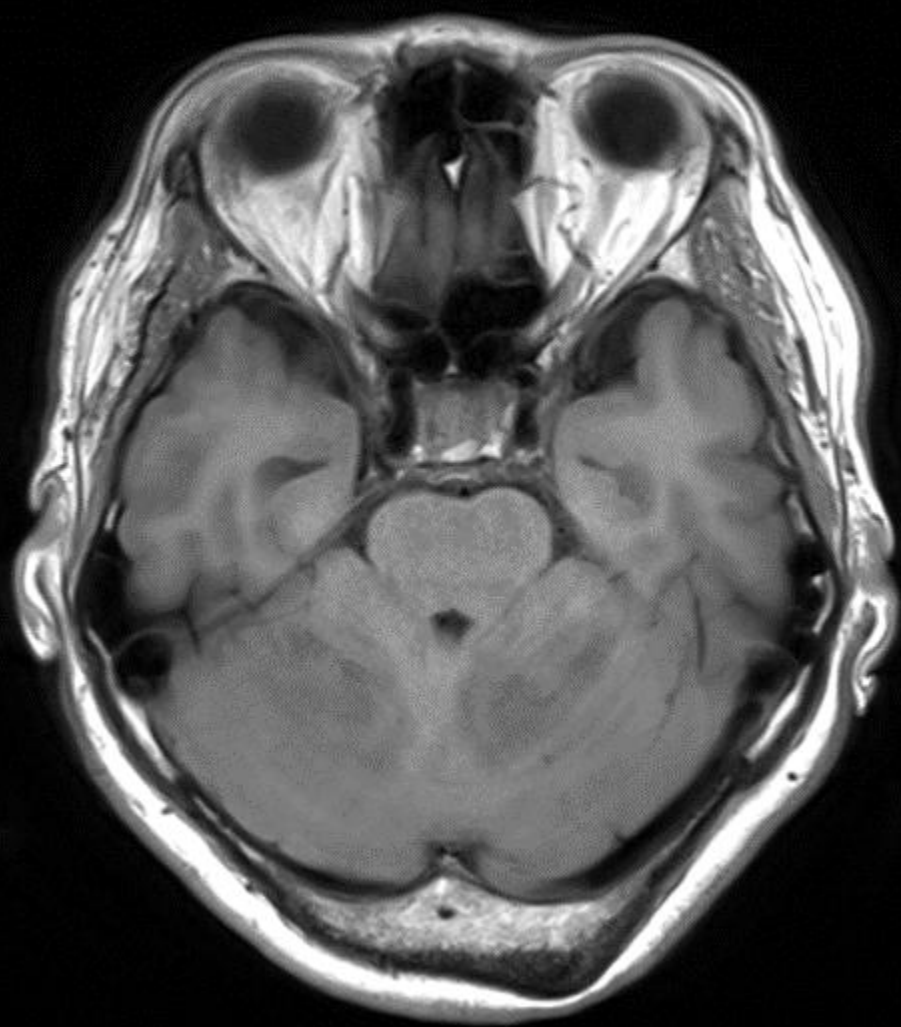

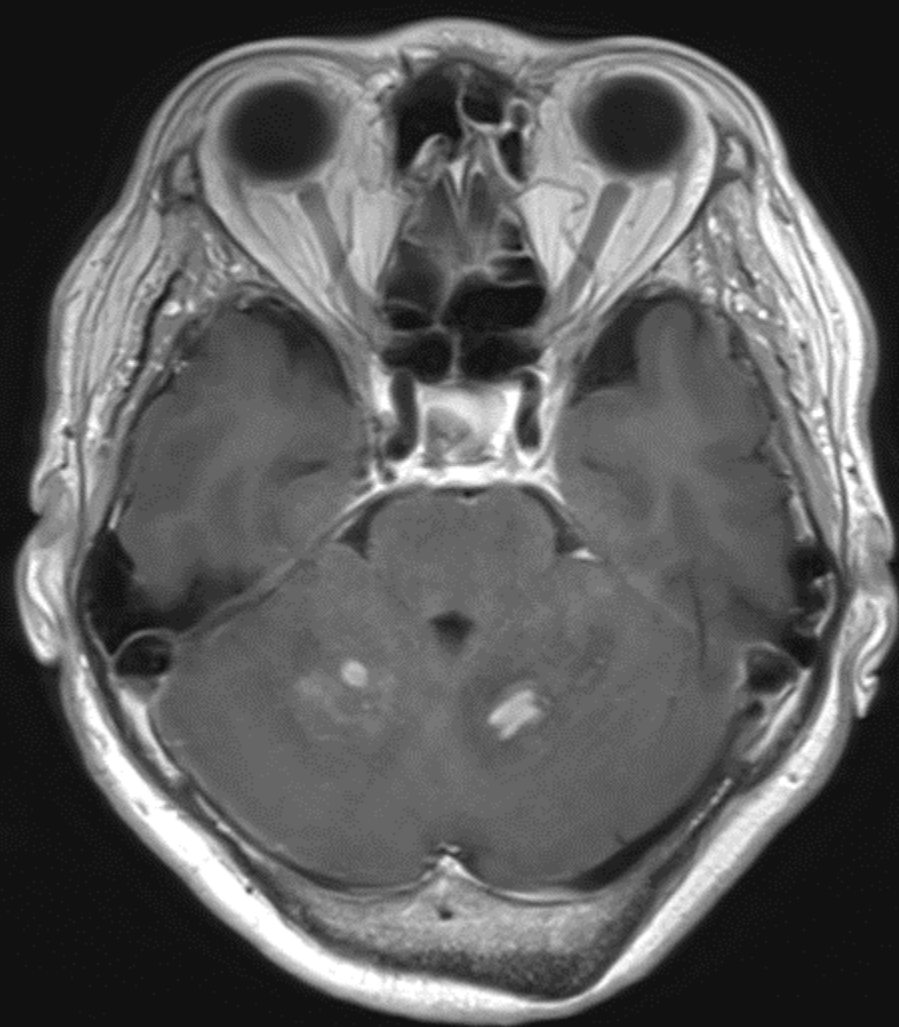

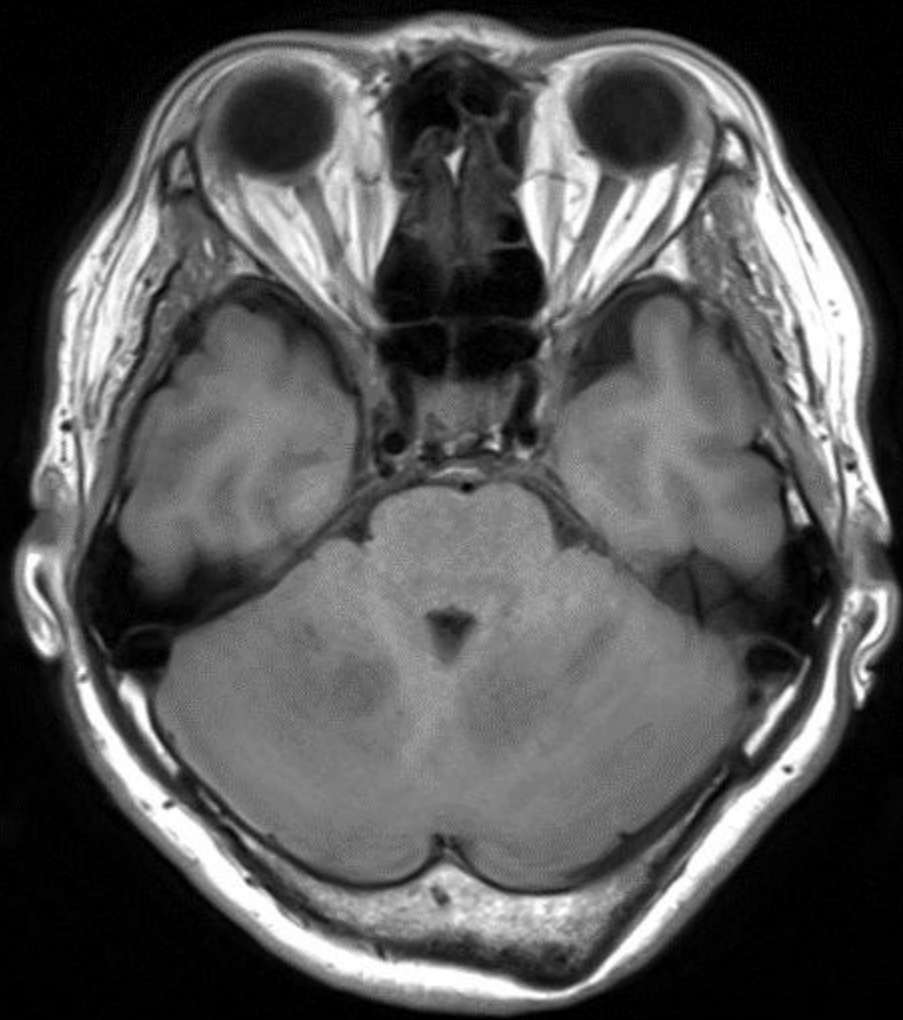

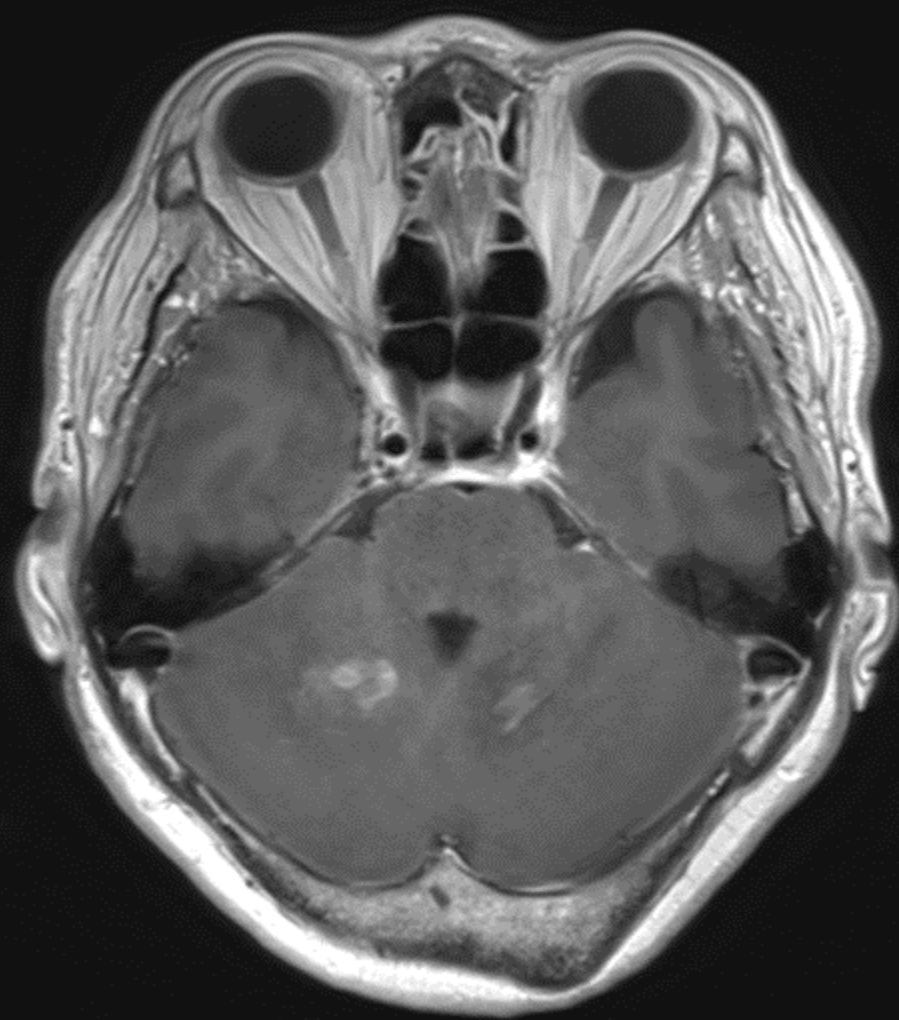

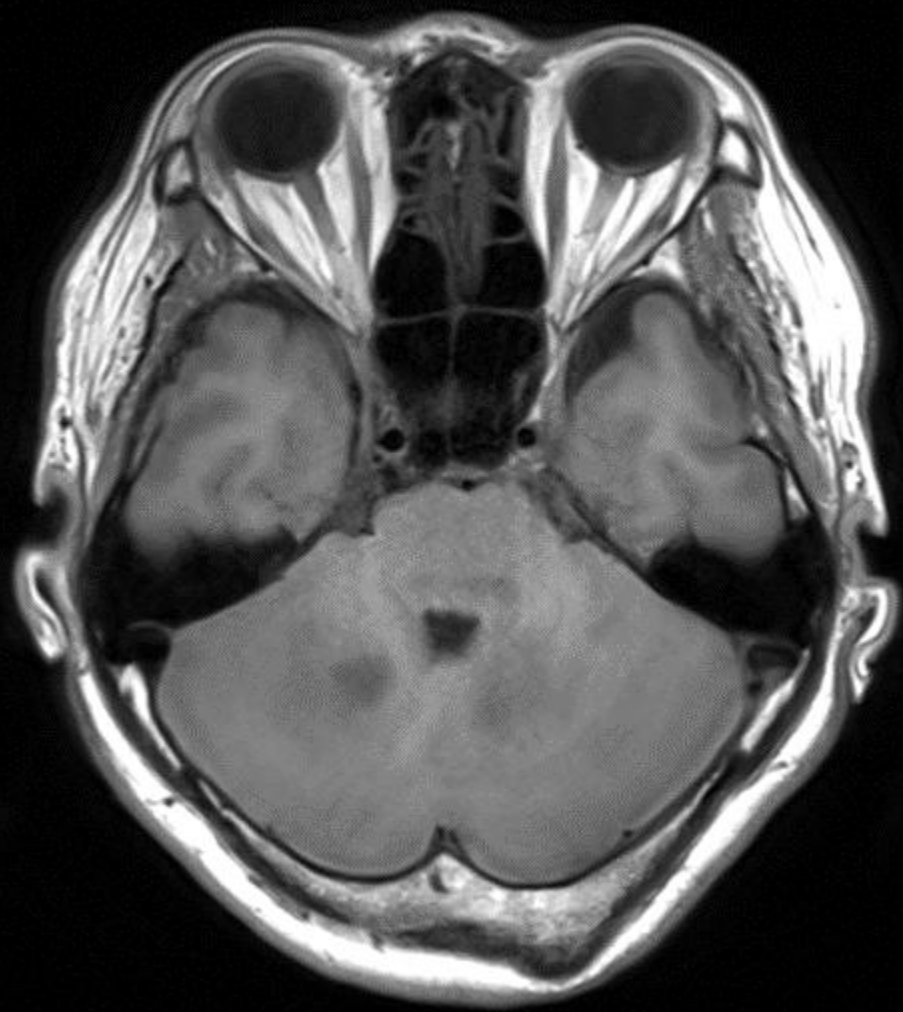

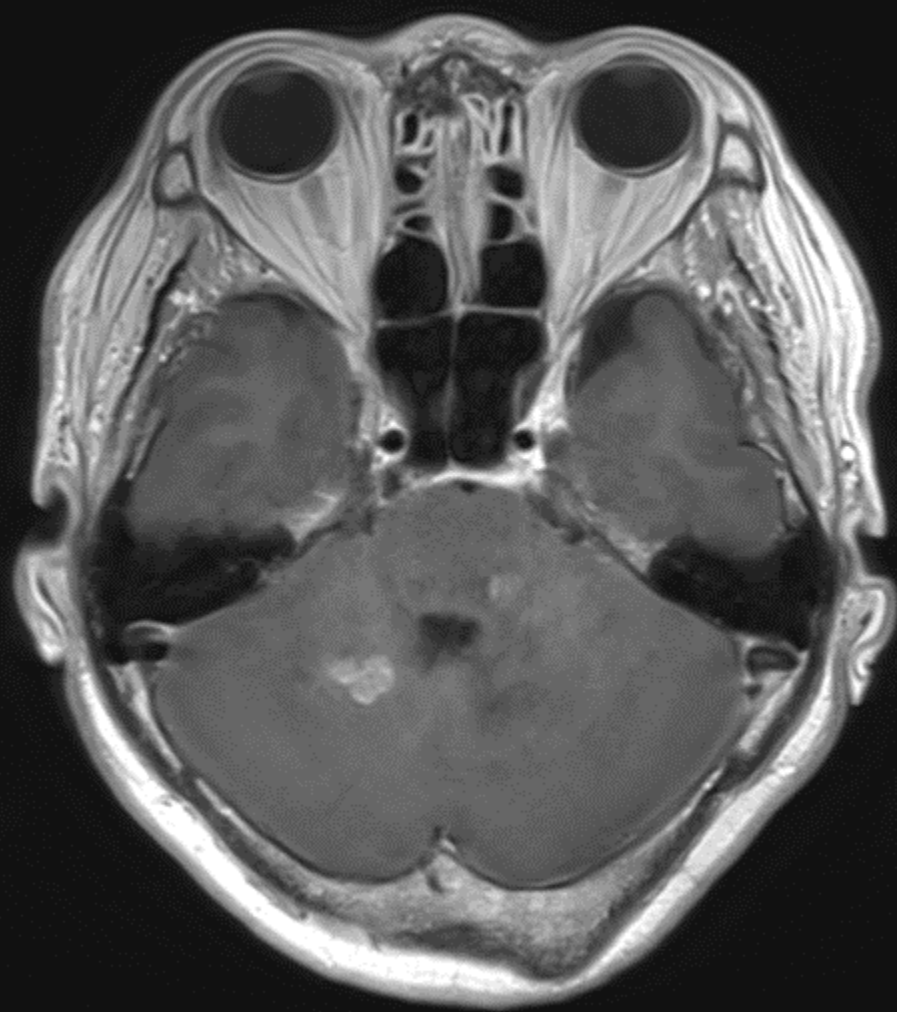

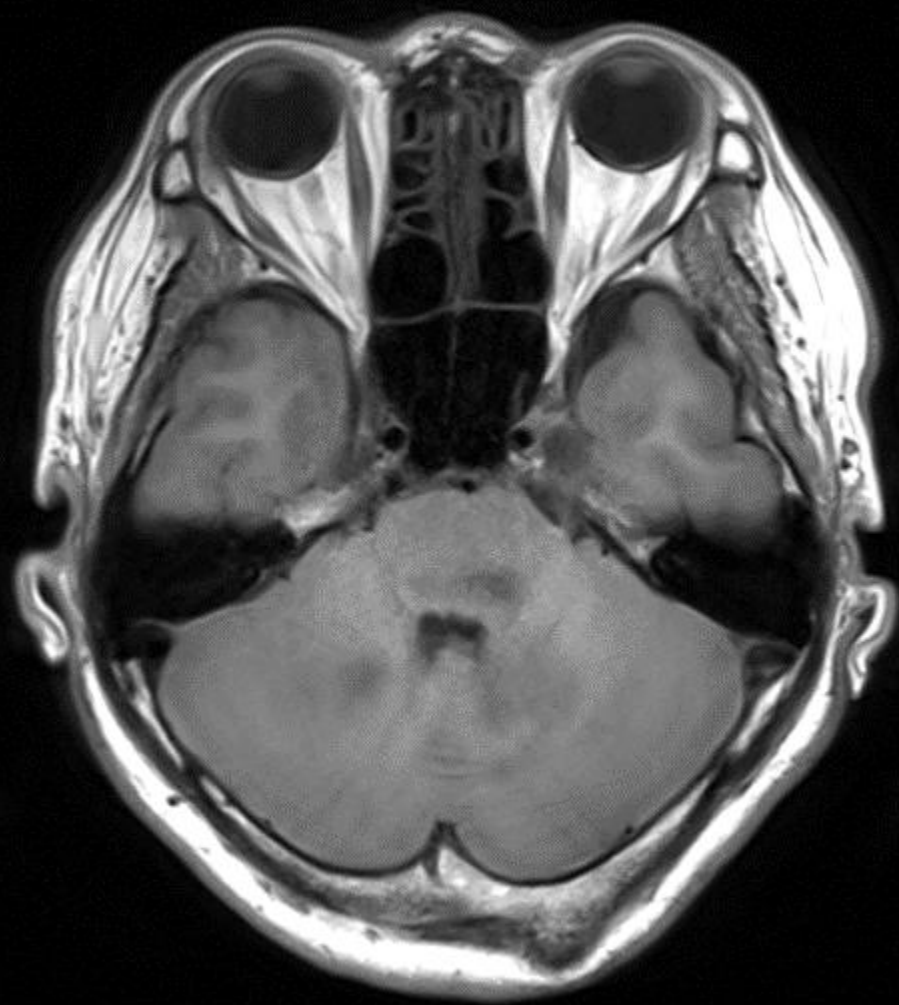

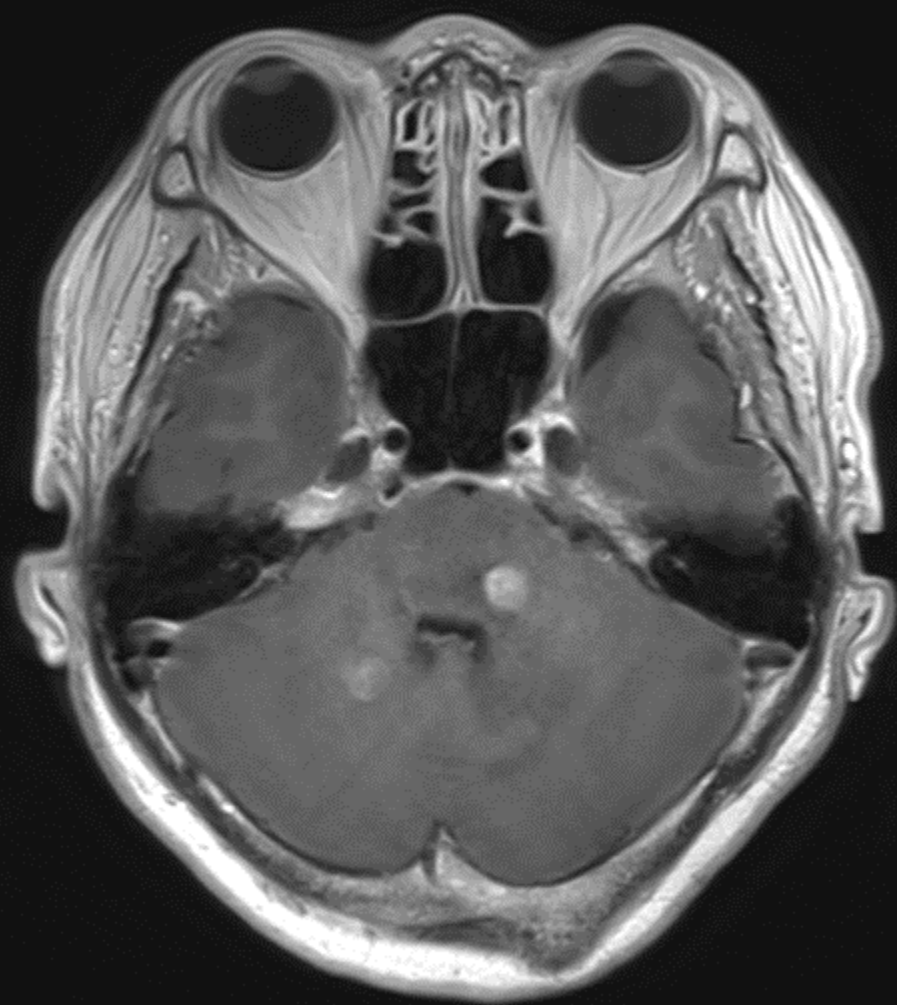

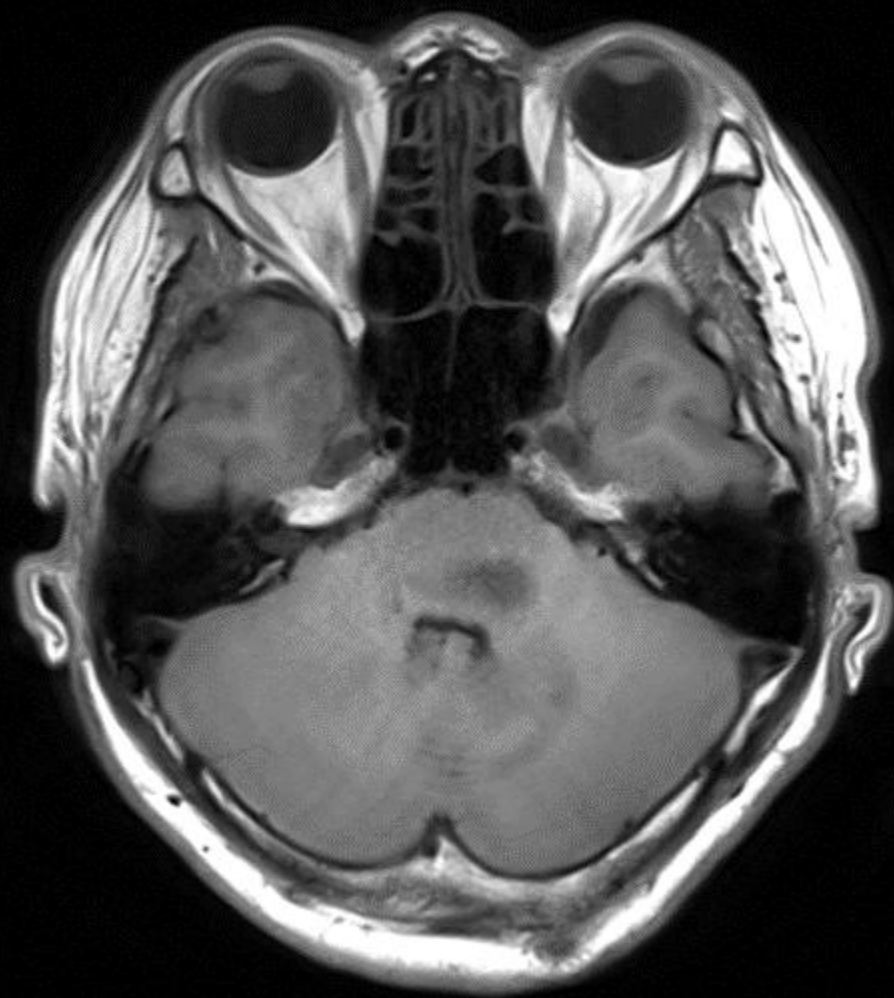

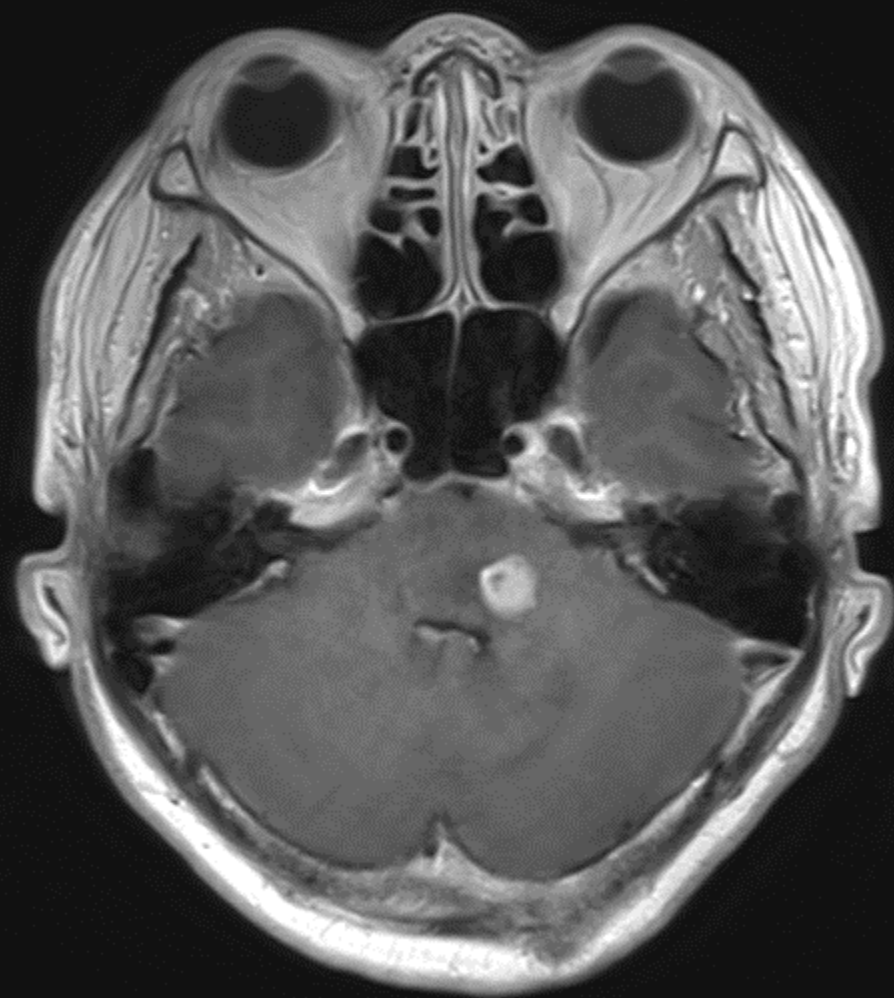

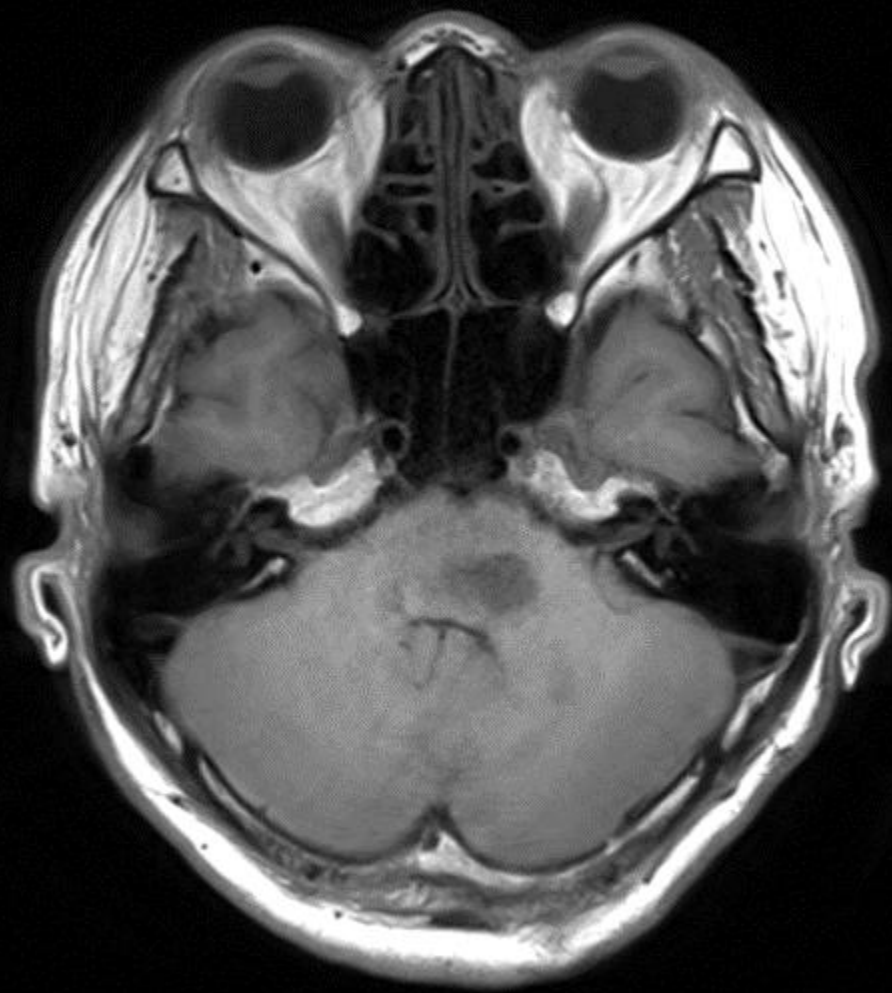

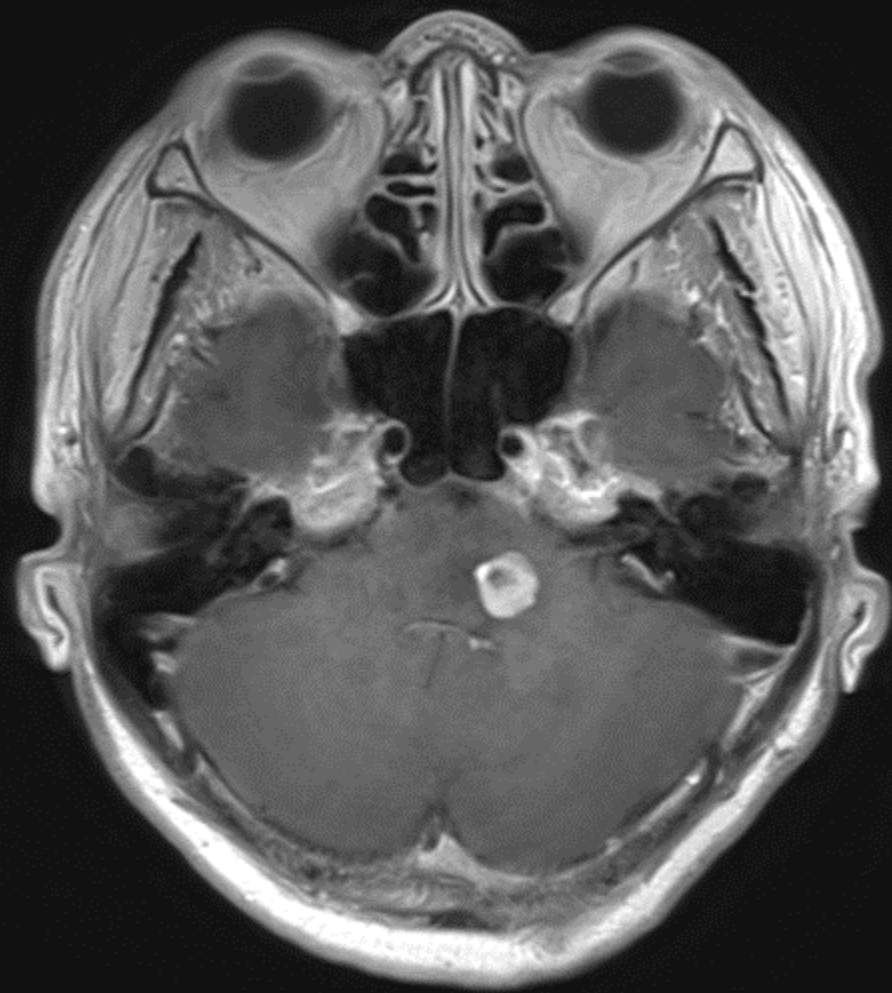

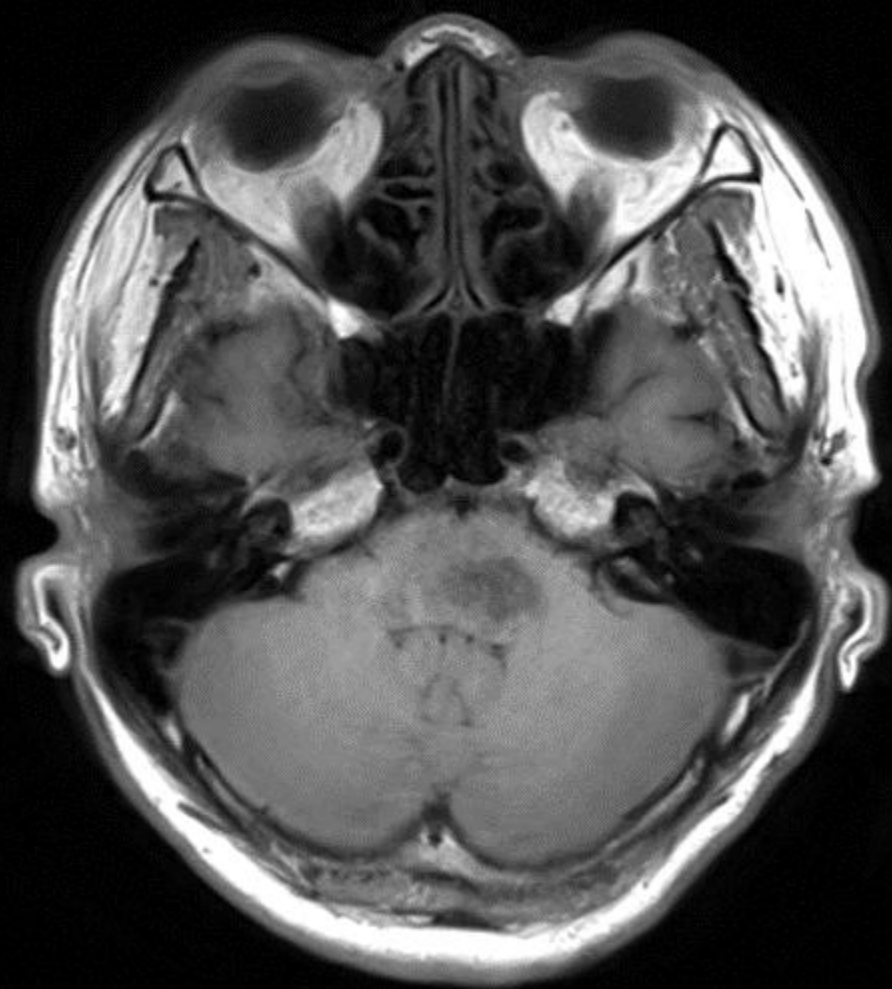

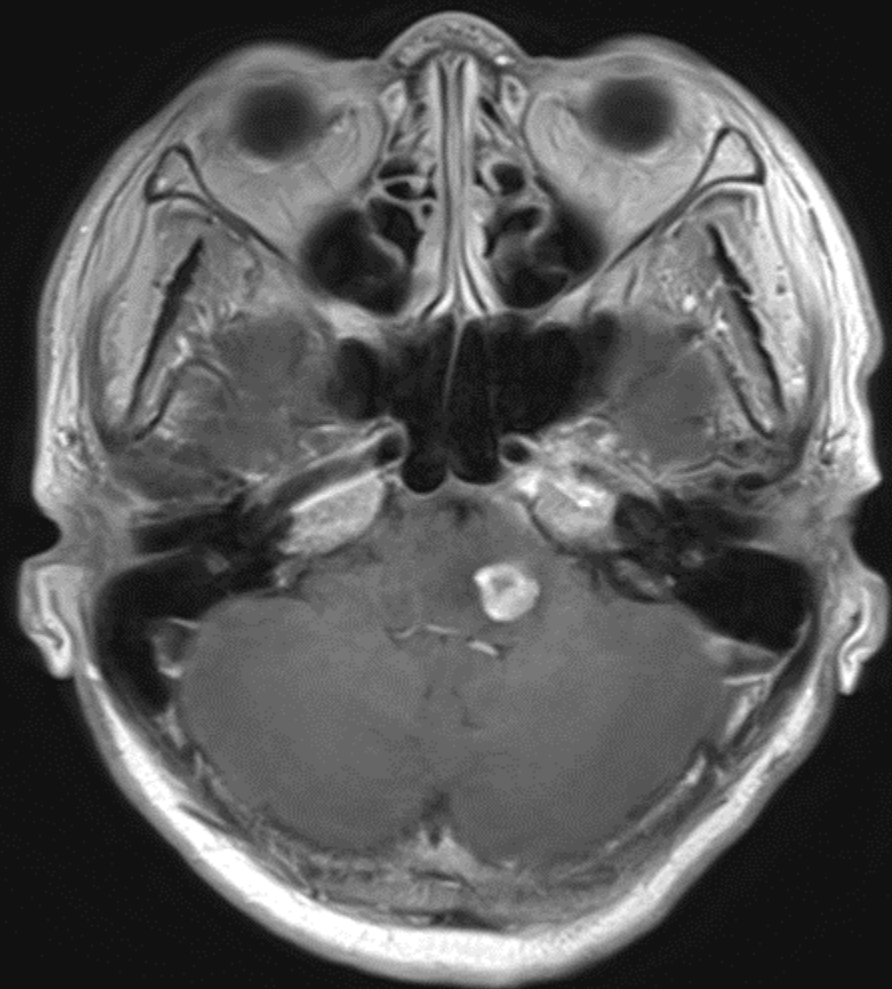

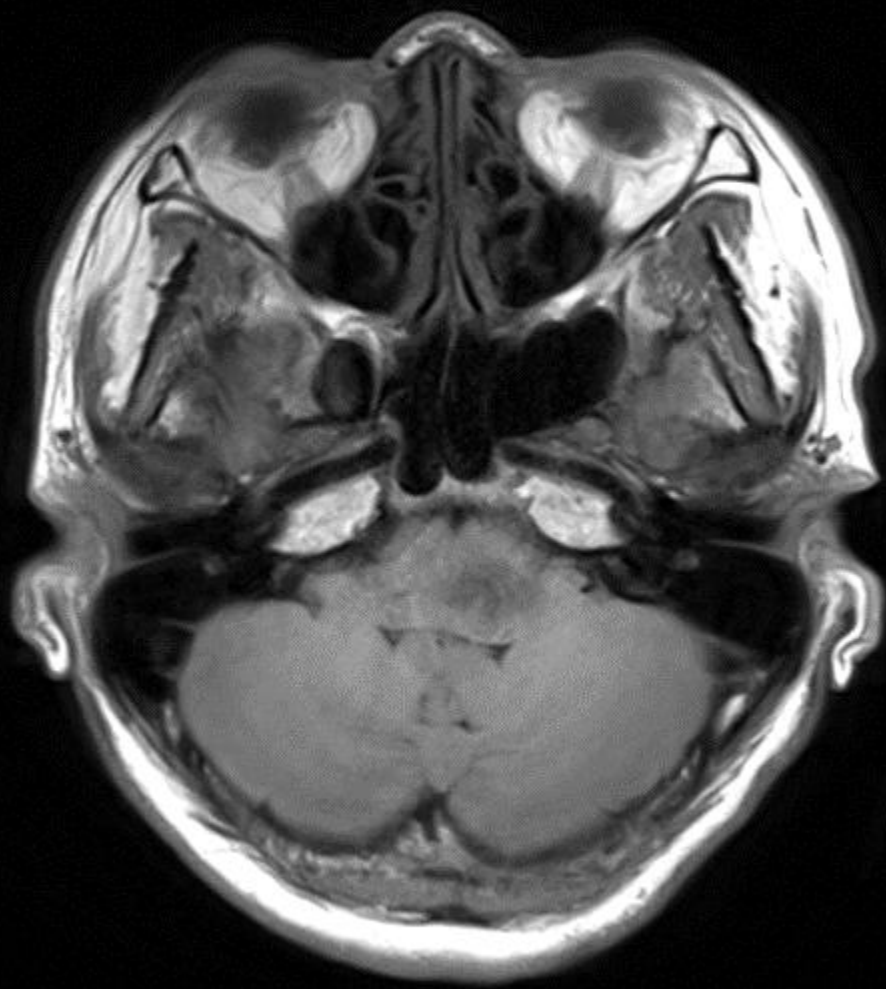

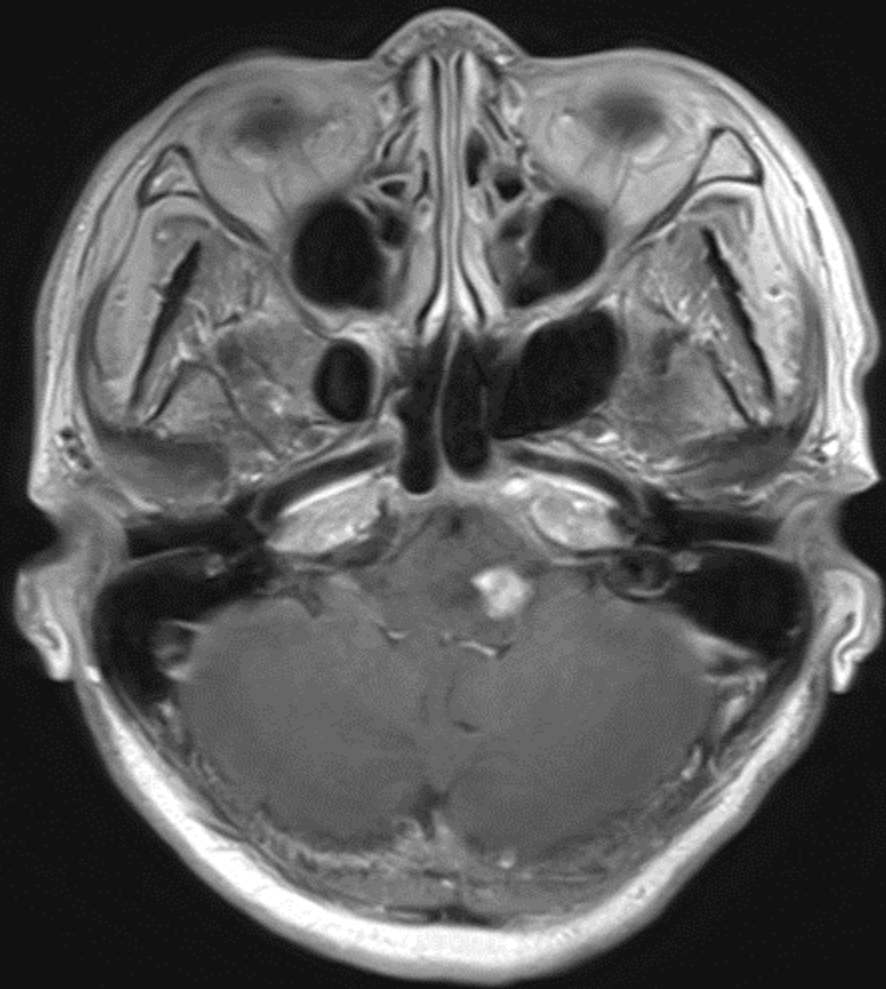

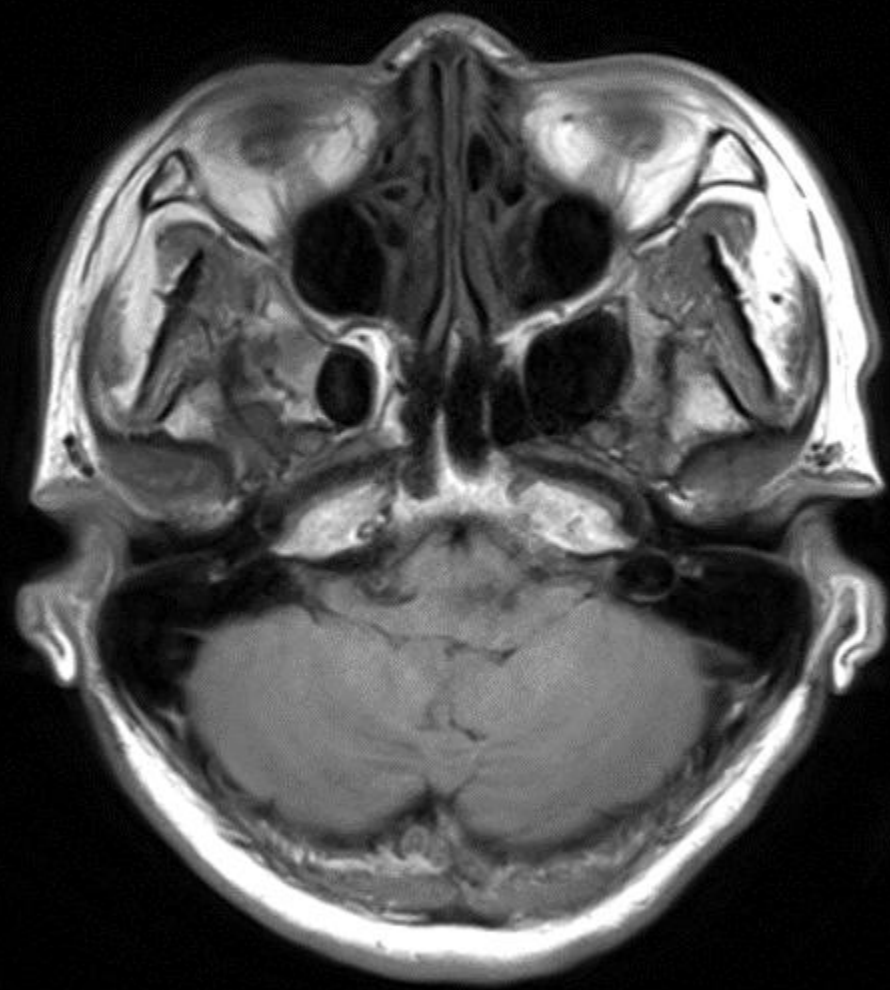

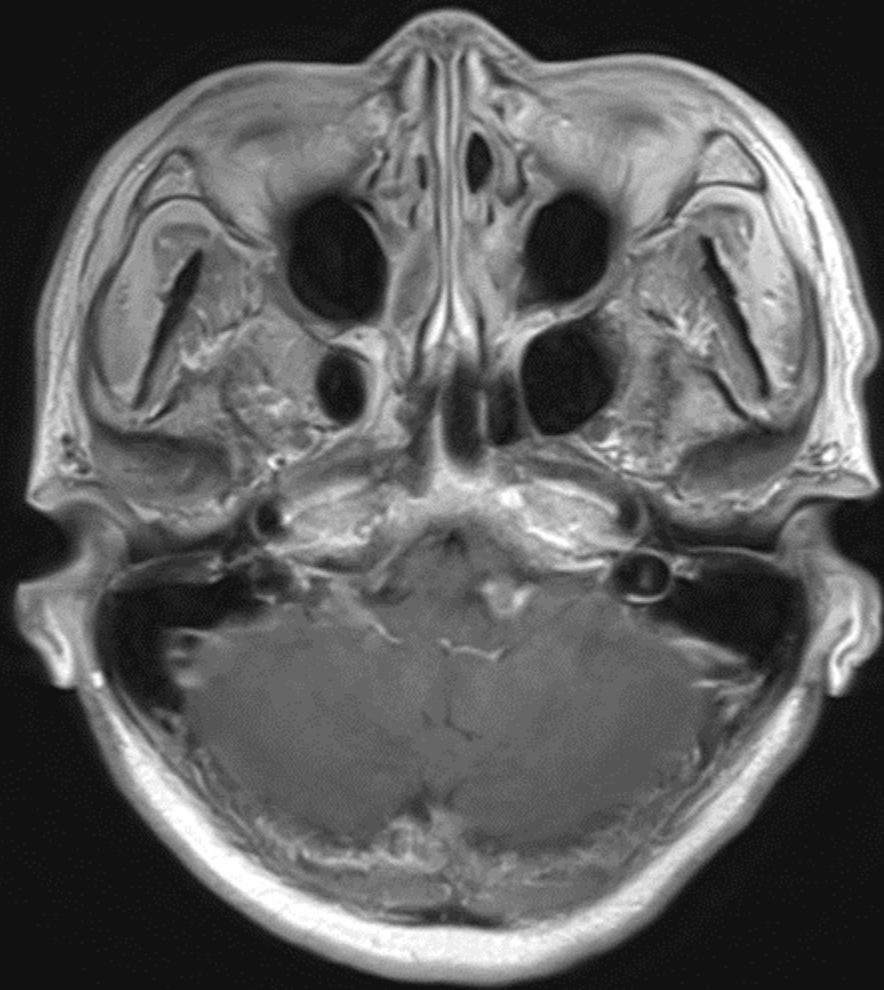

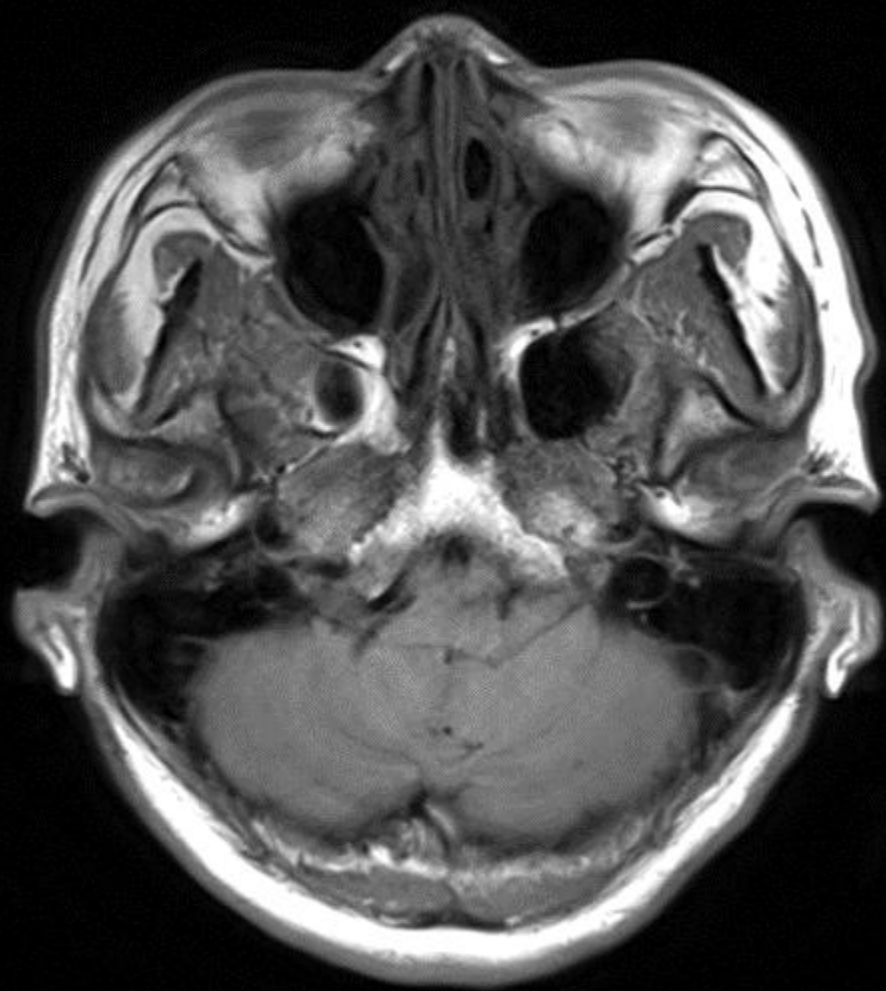

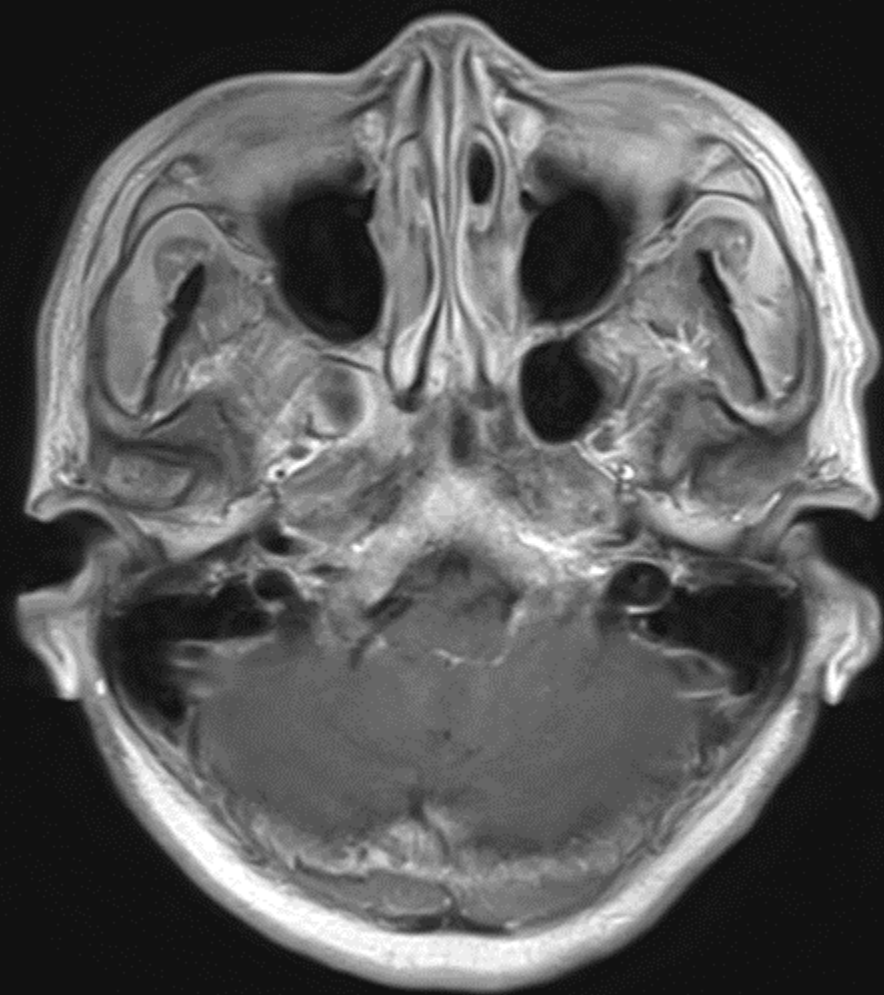

ASL

PLD: 1300msec

ASL

PLD: 2100msec



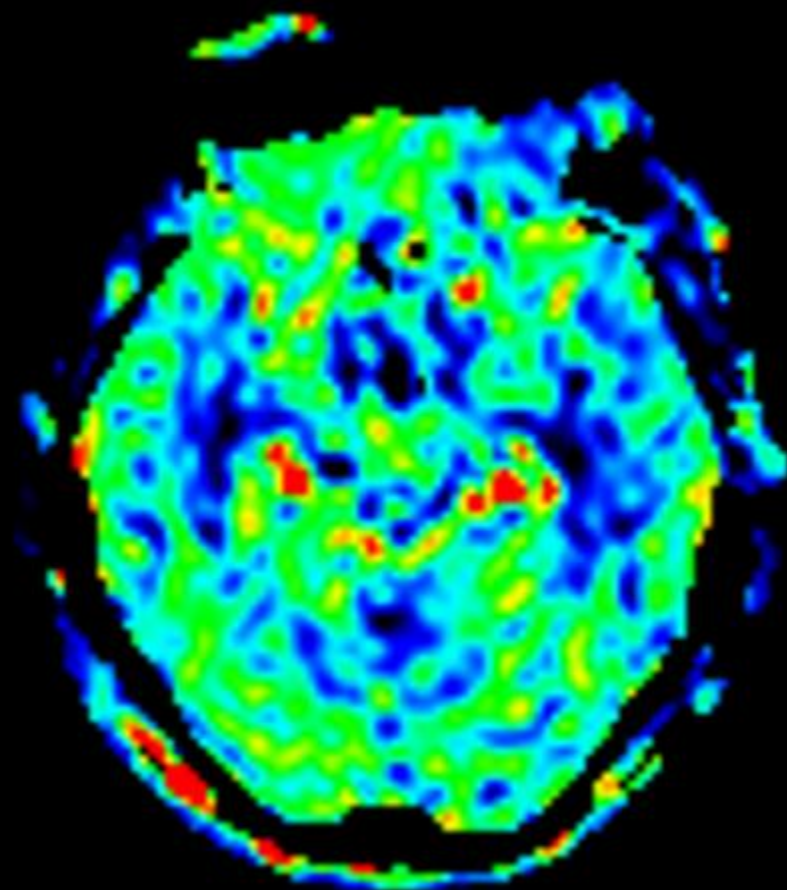

F



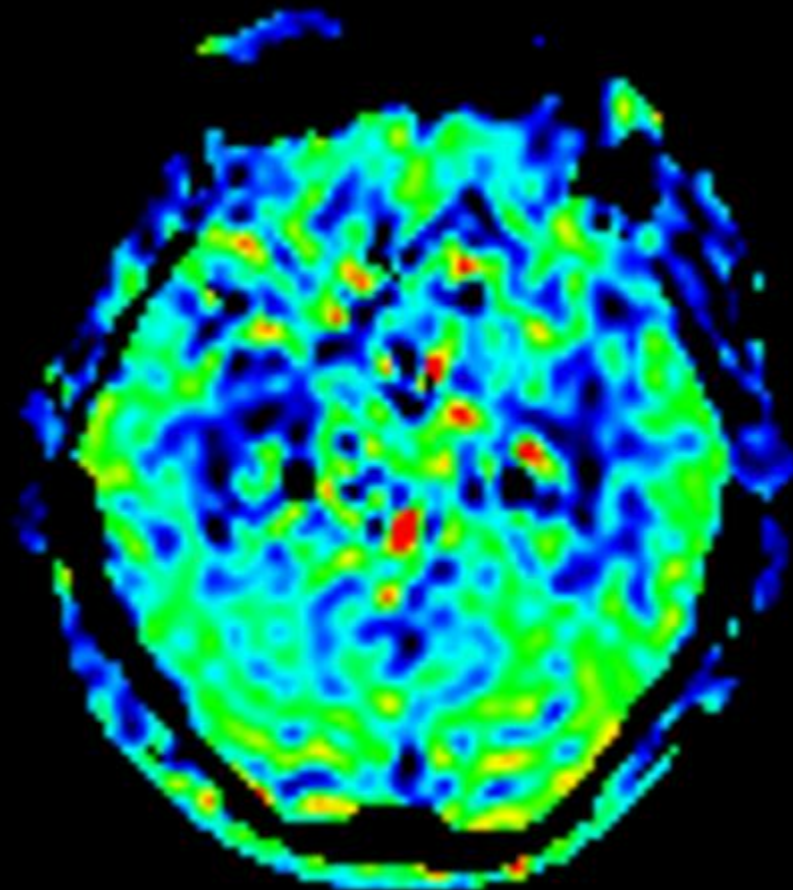

F



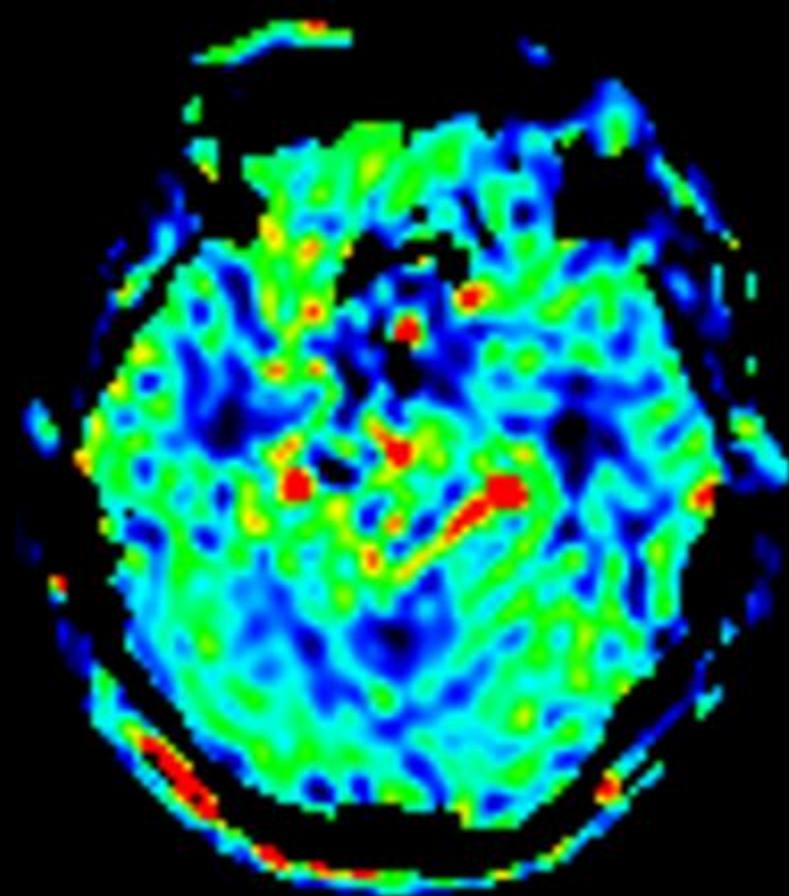

F



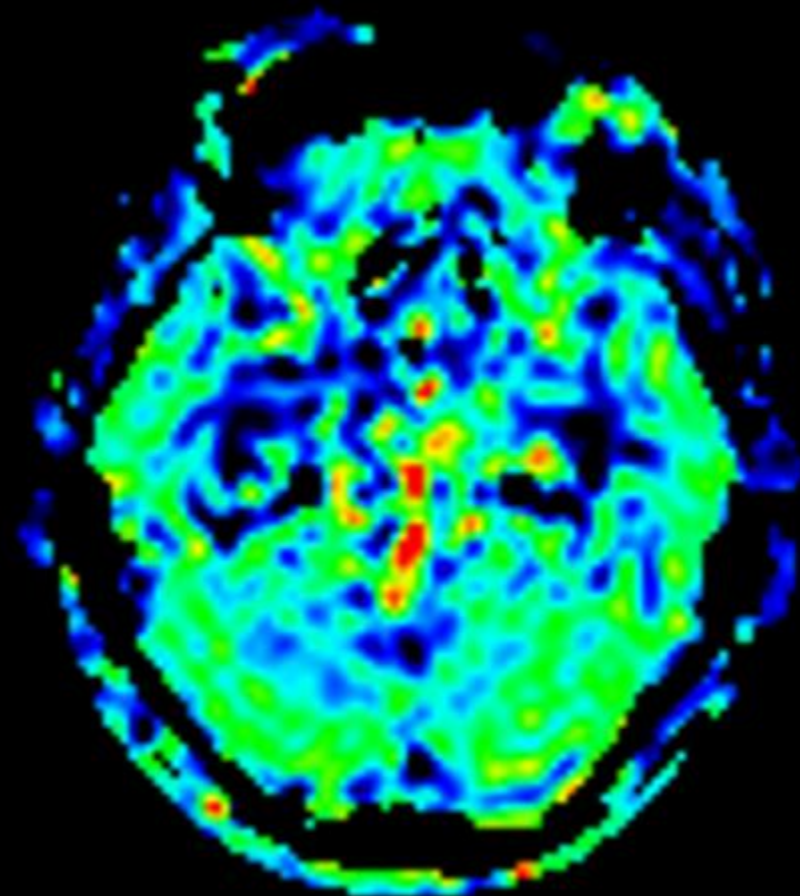

F



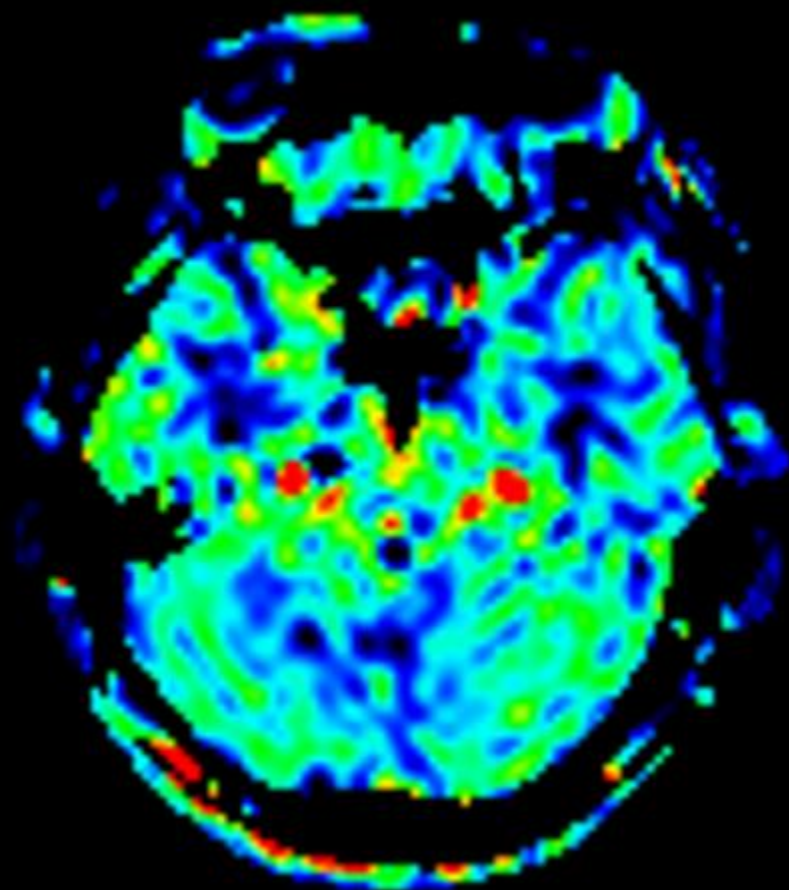

F



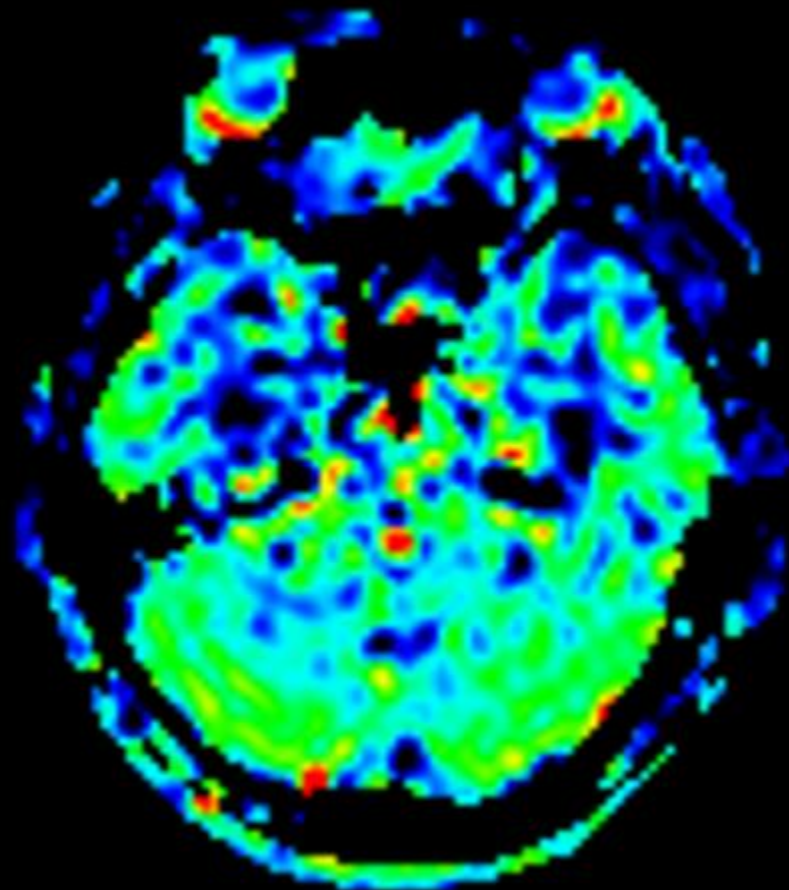

F



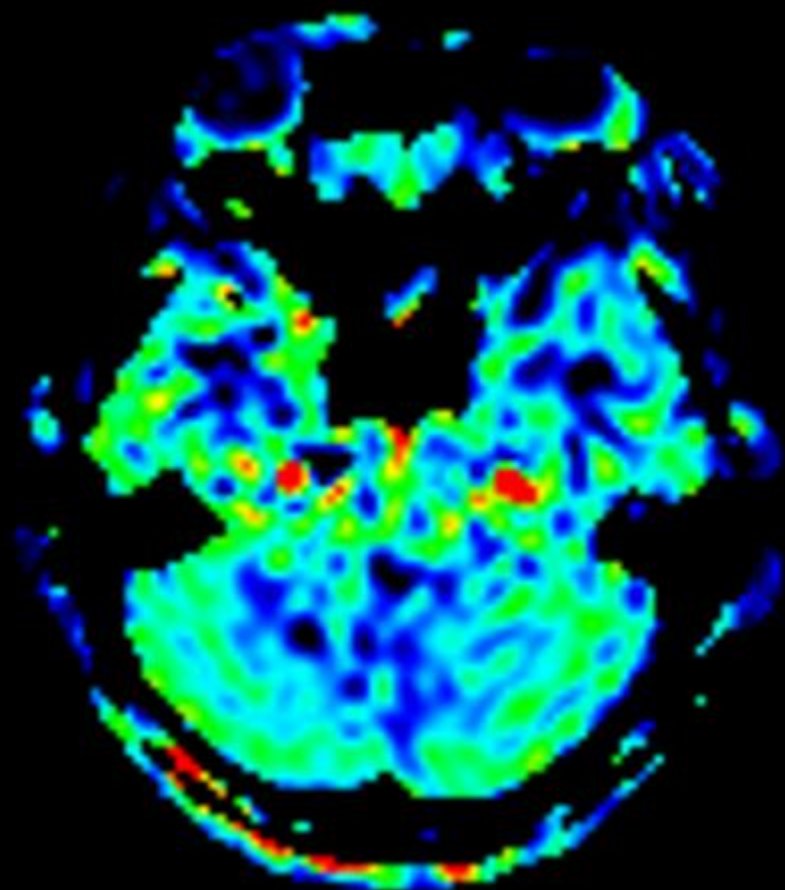

F



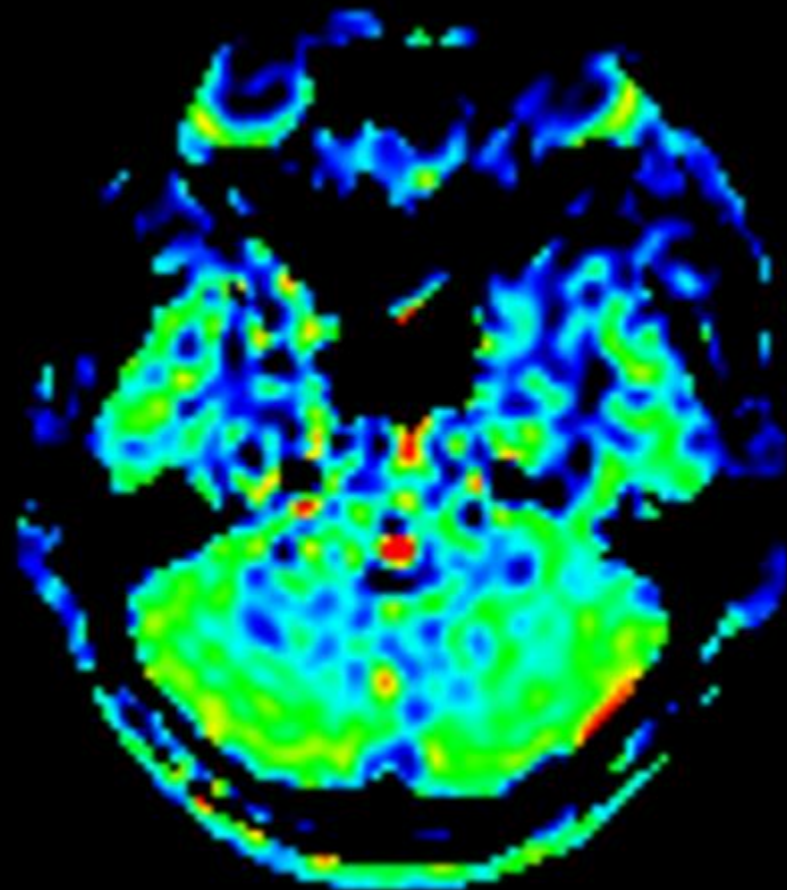

F



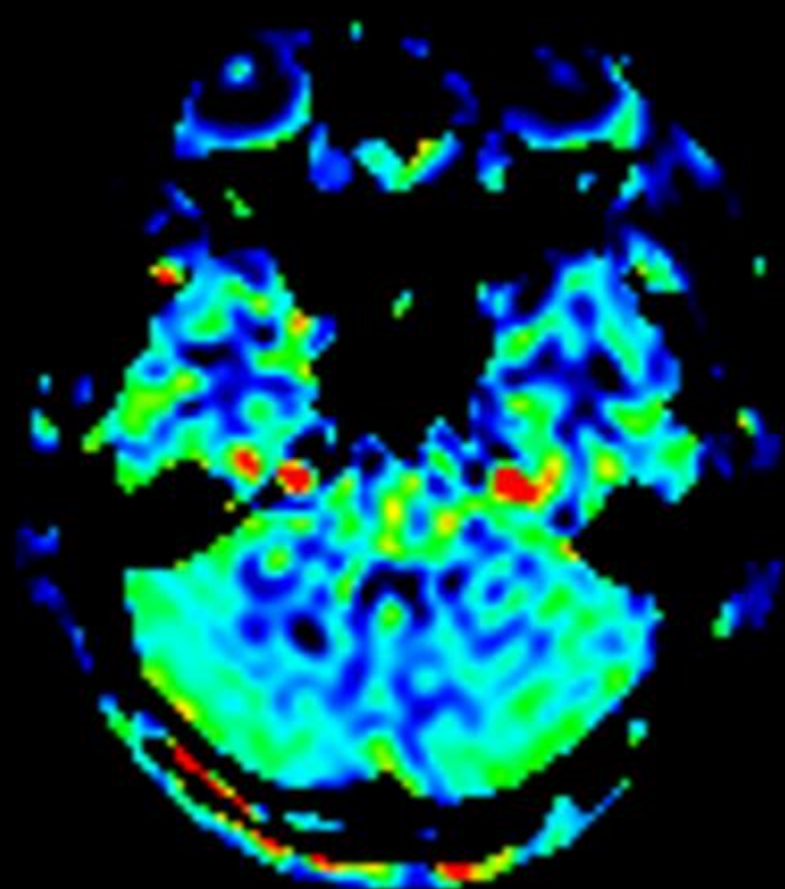

F



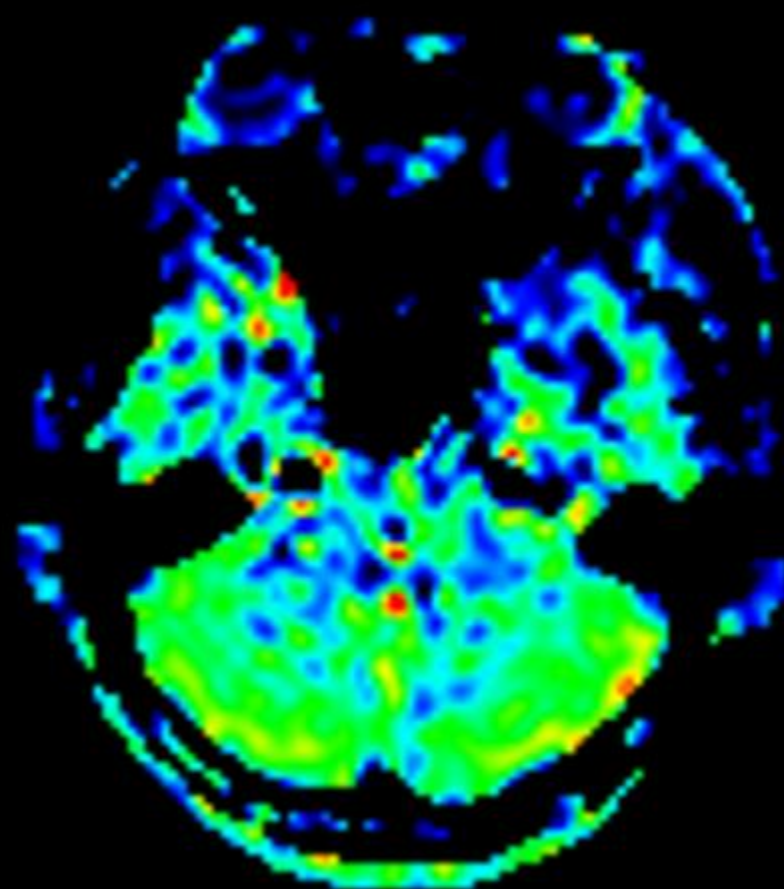

F



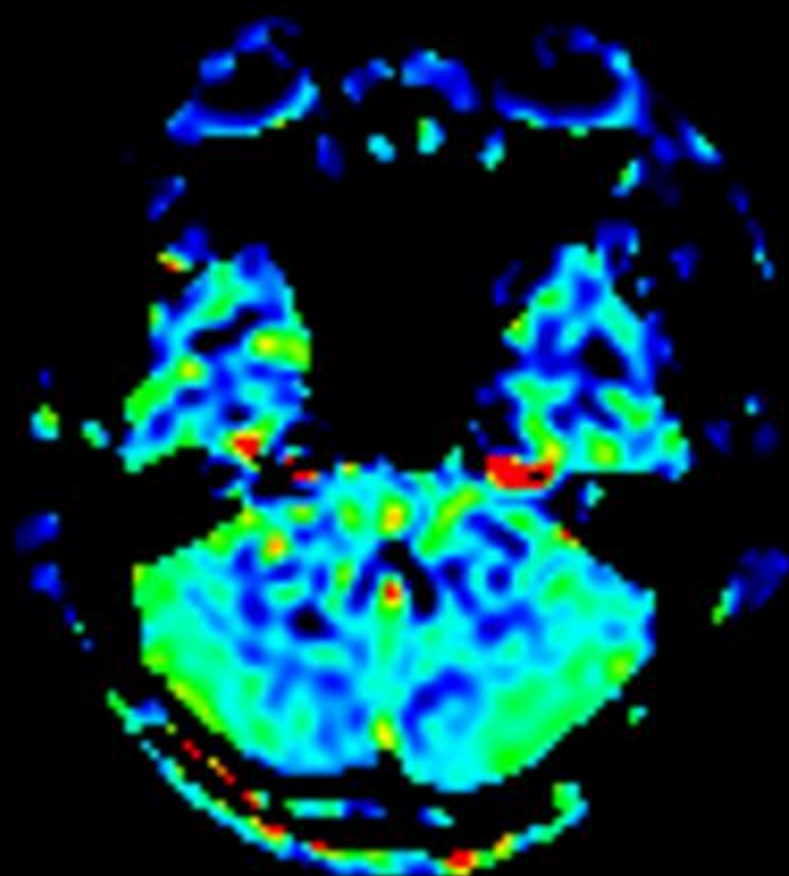

F



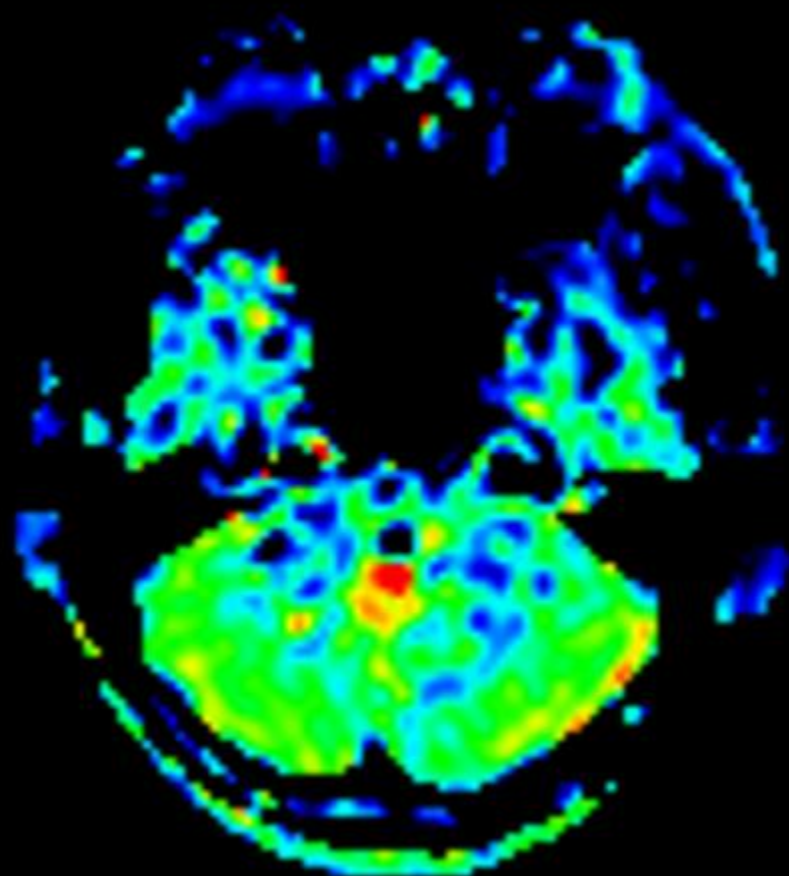

F



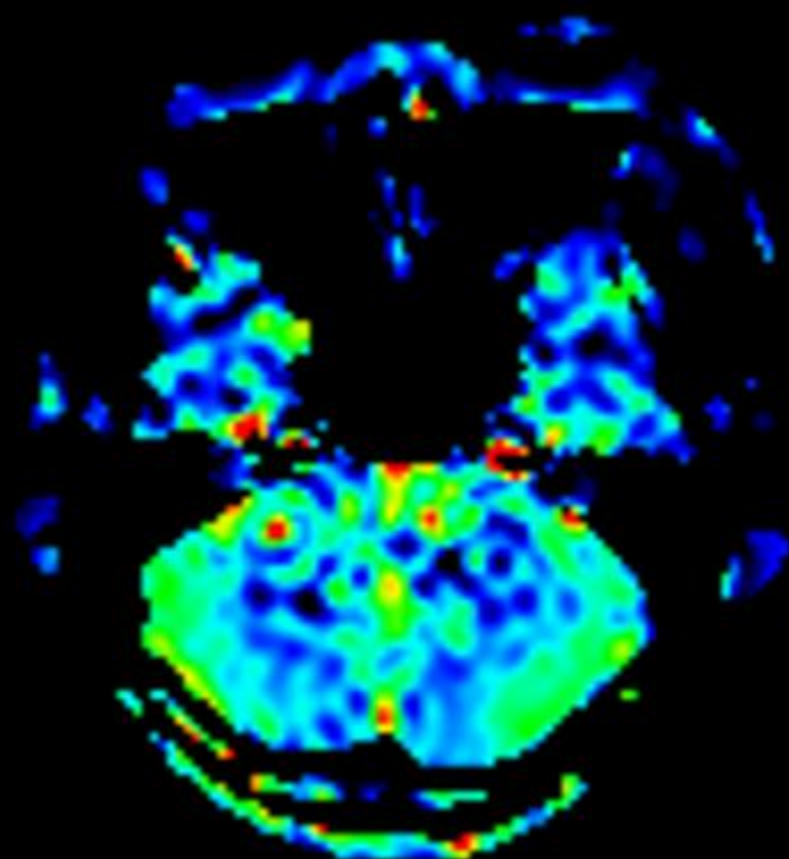

F



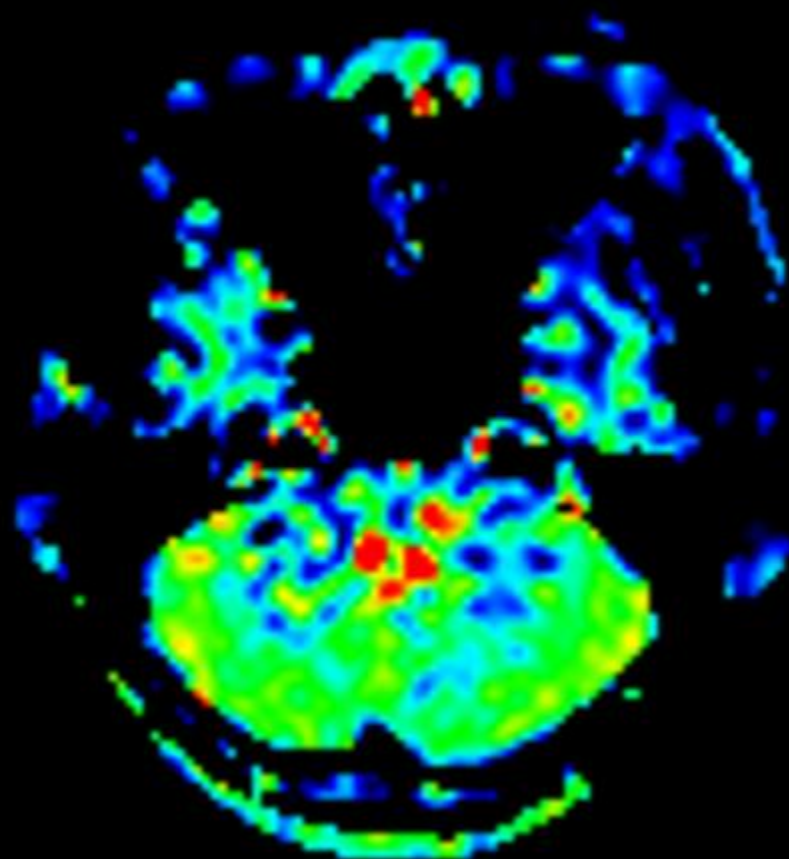

F



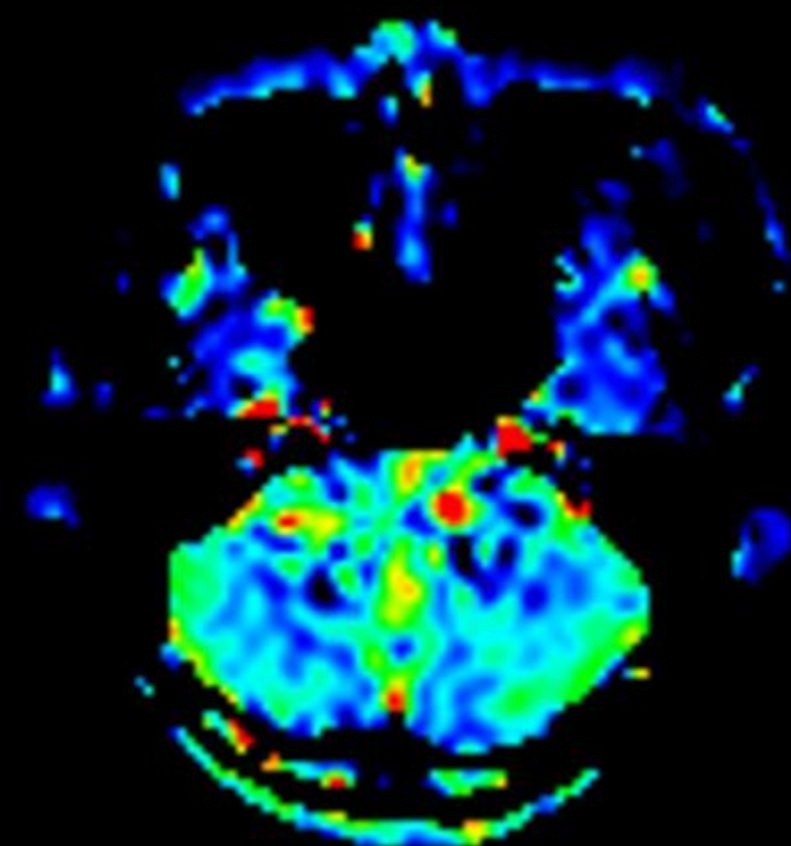

F



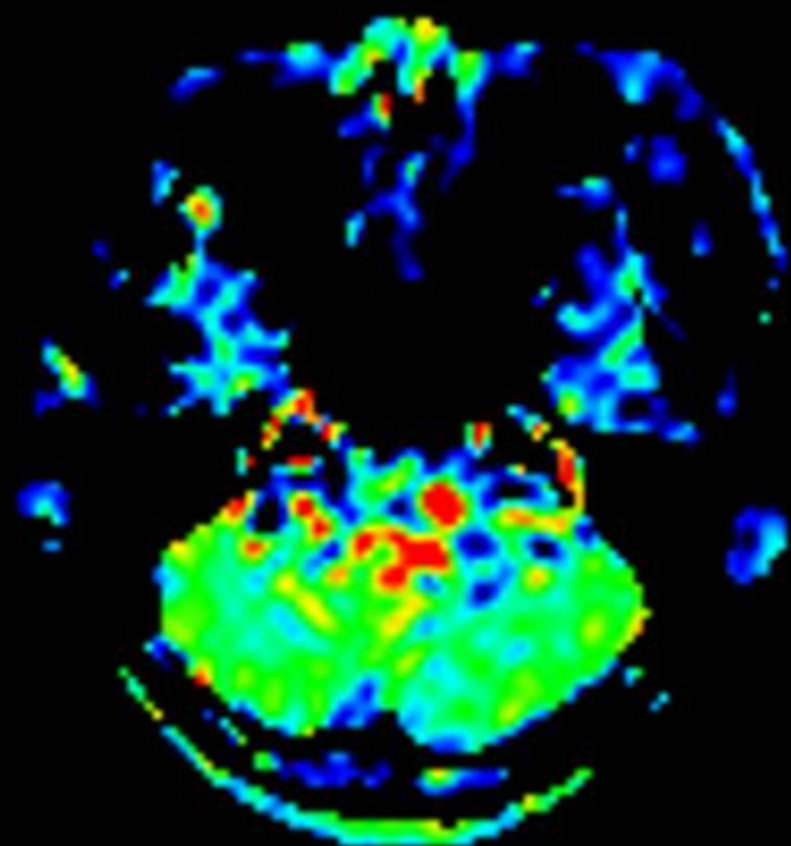

F



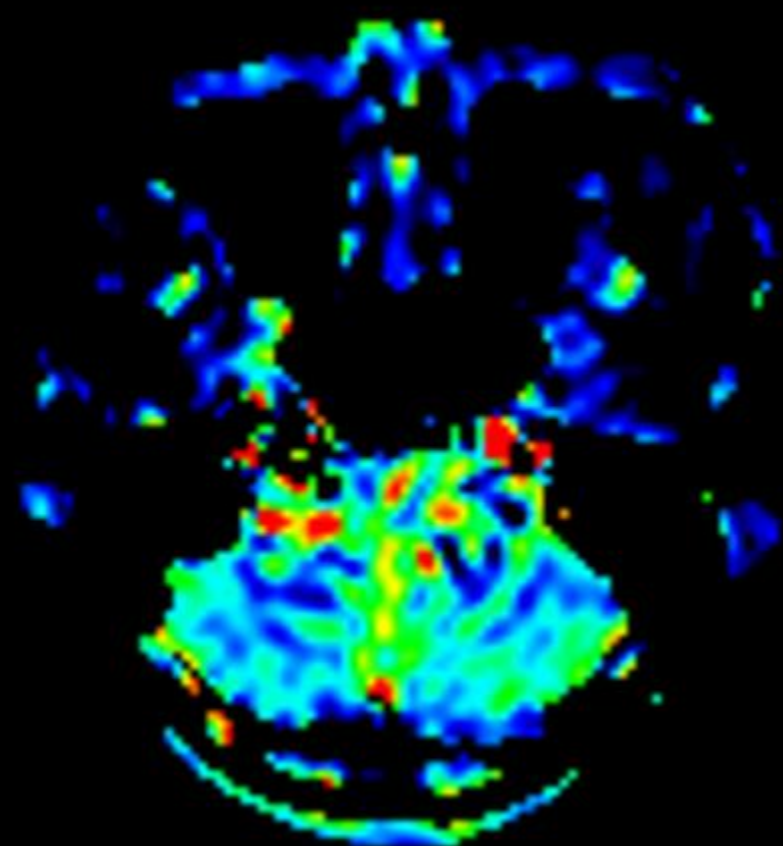

F



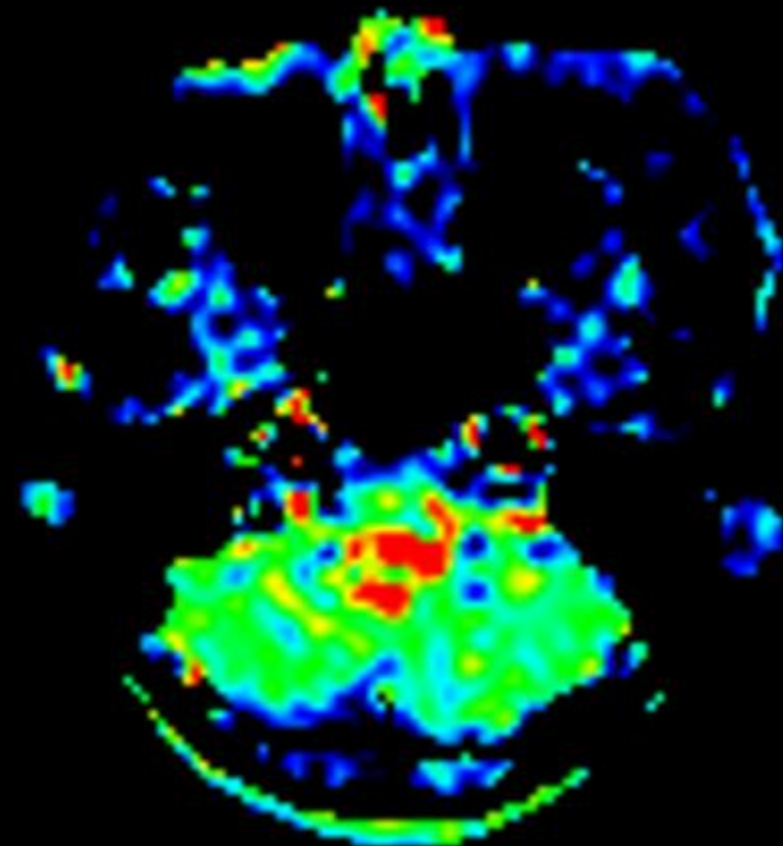

F



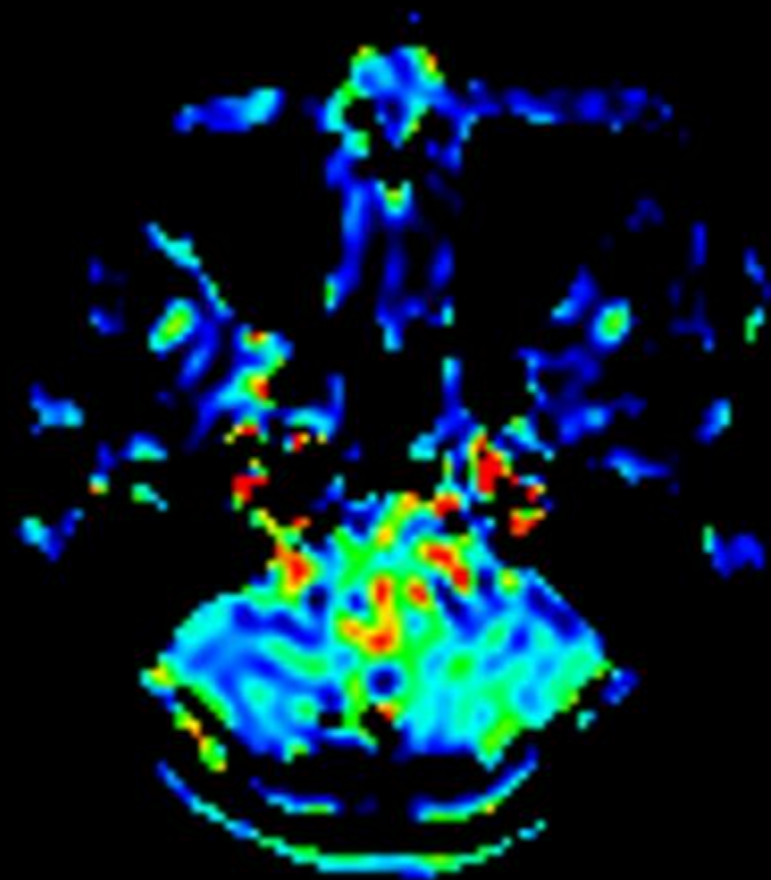

F



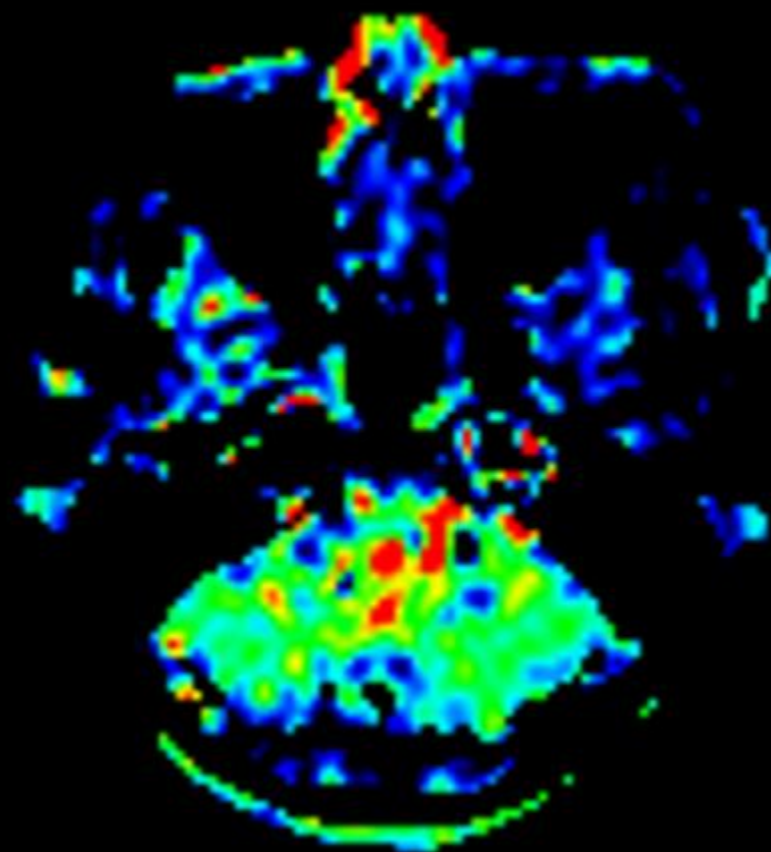

F



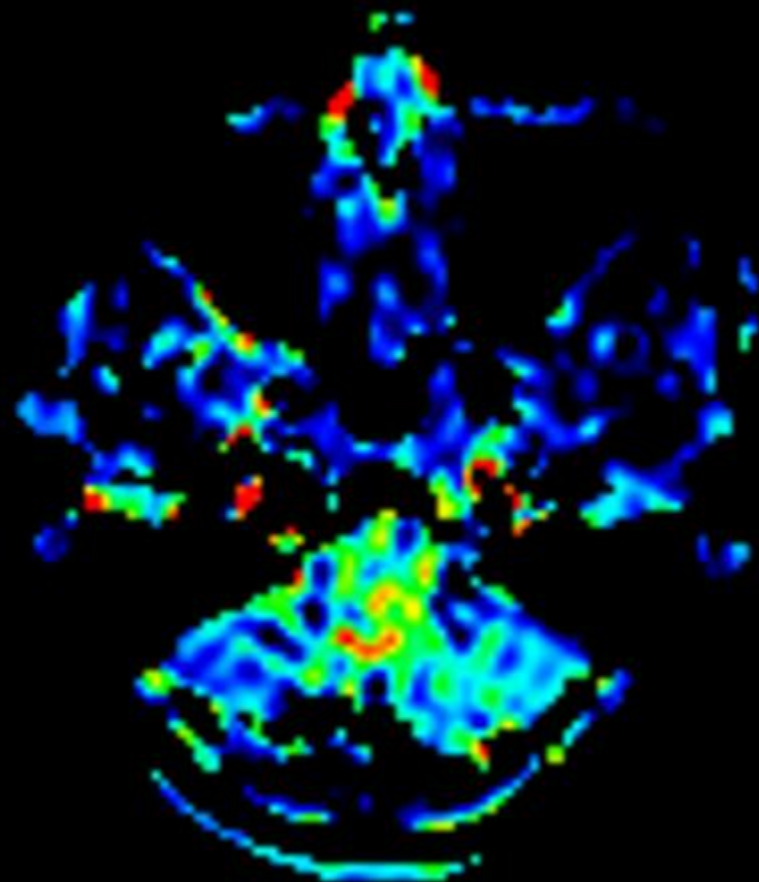

F



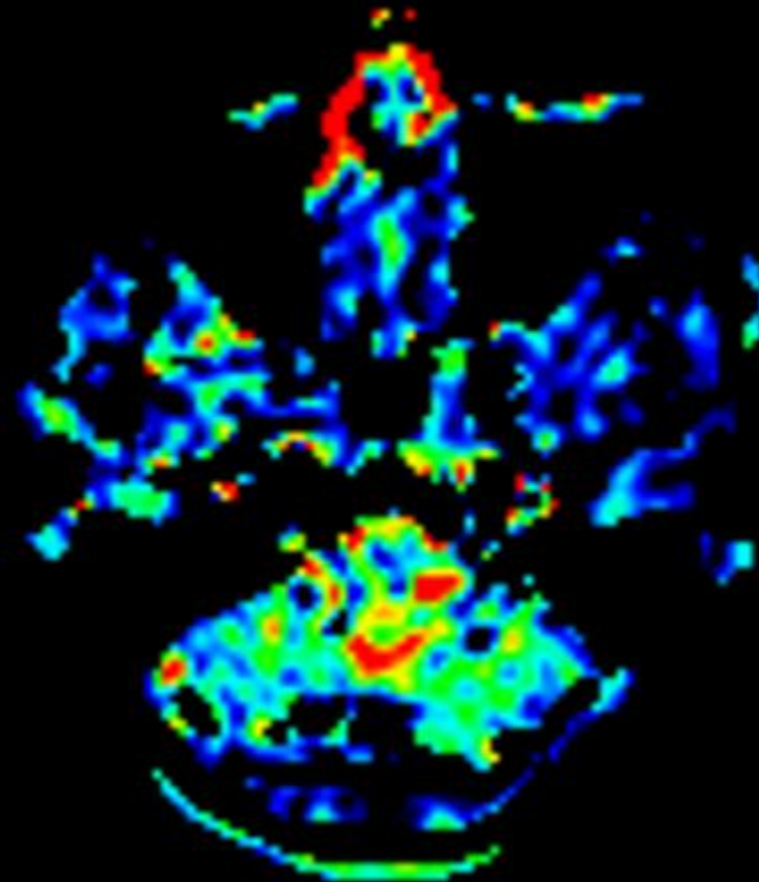

F



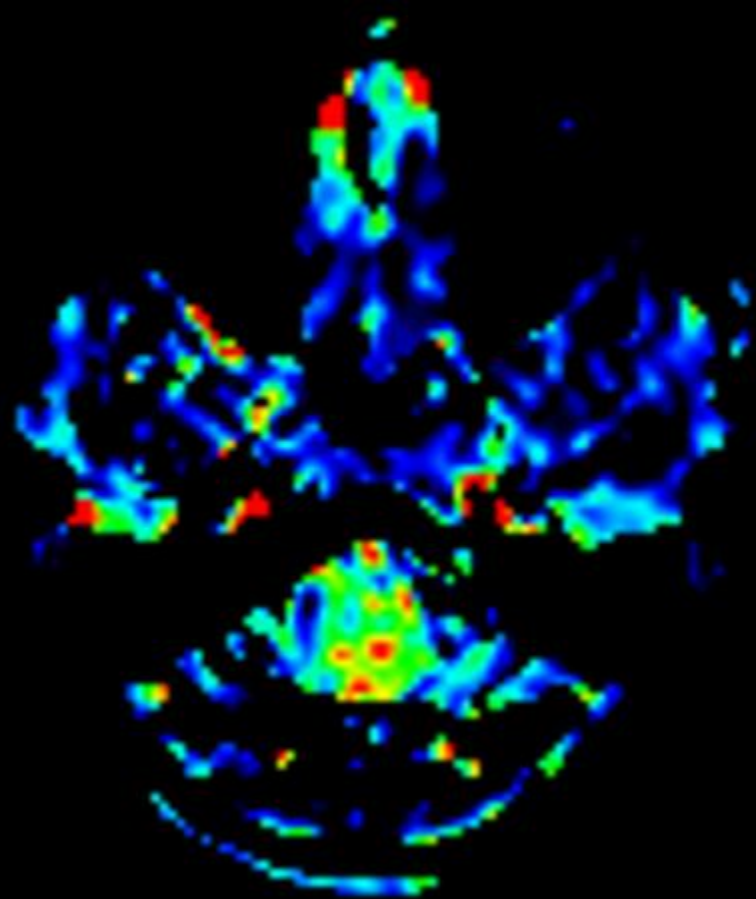

F



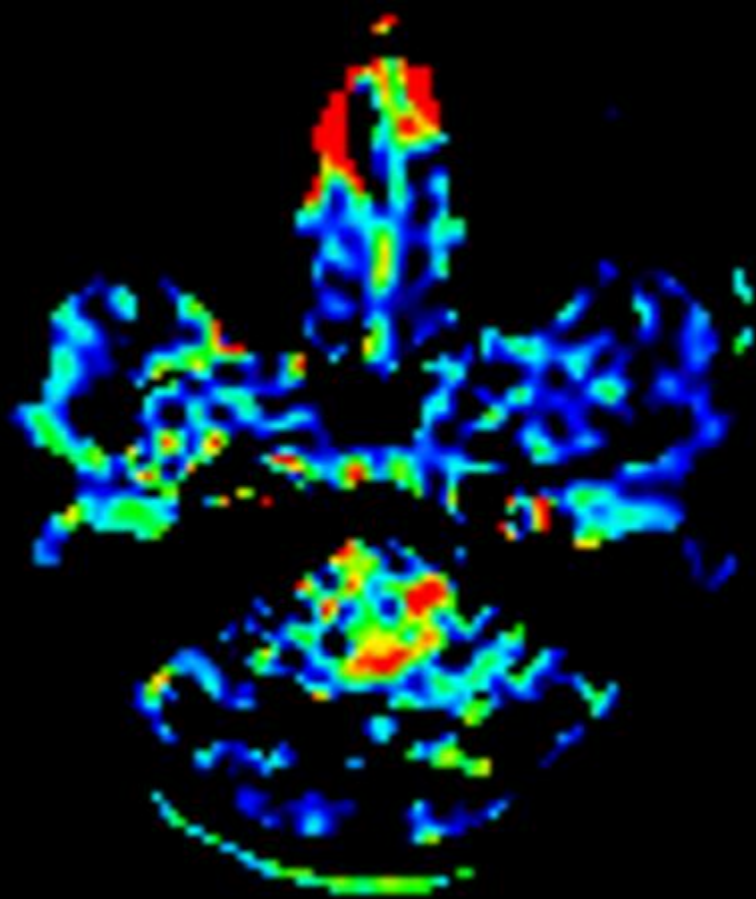

F

頭部MRA

